

SARJUG DENTAL COLLEGE

**Hospital Road, Laheriasarai,
Darbhanga – 846003**

Department Of Orthodontics and Dentofacial Orthopedics

Special Case Record for the month of October 2026

Patient 1

Date :- 06/10/26

Reg No:- 7820

Name:- Md. Chaman

Age /Sex:- 17/M

Diagnosis:- Angle's class 1 malocclusion on right side and

Angle's class 2 malocclusion on left side,

Mesiodens present -11 and 21

Rotated incisors, increased overjet, buccally placed canine, crowding in lower arch

Treatment Plan:- All 1st premolar and mesiodens extraction done ,followed by fixed orthodontic treatment with IZC Microimplant.

Pre Treatment Photos:-





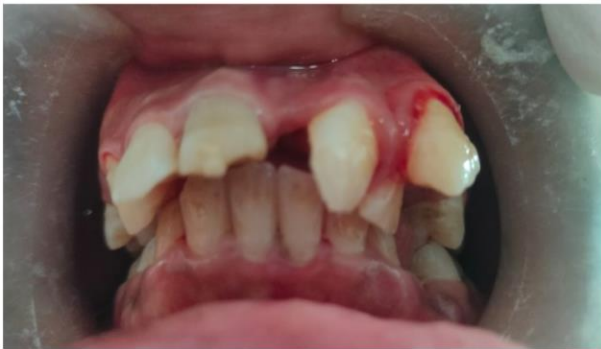

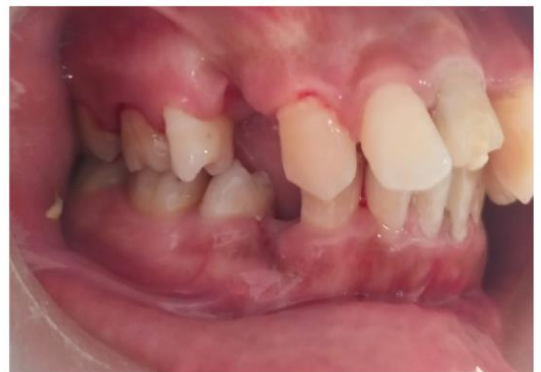

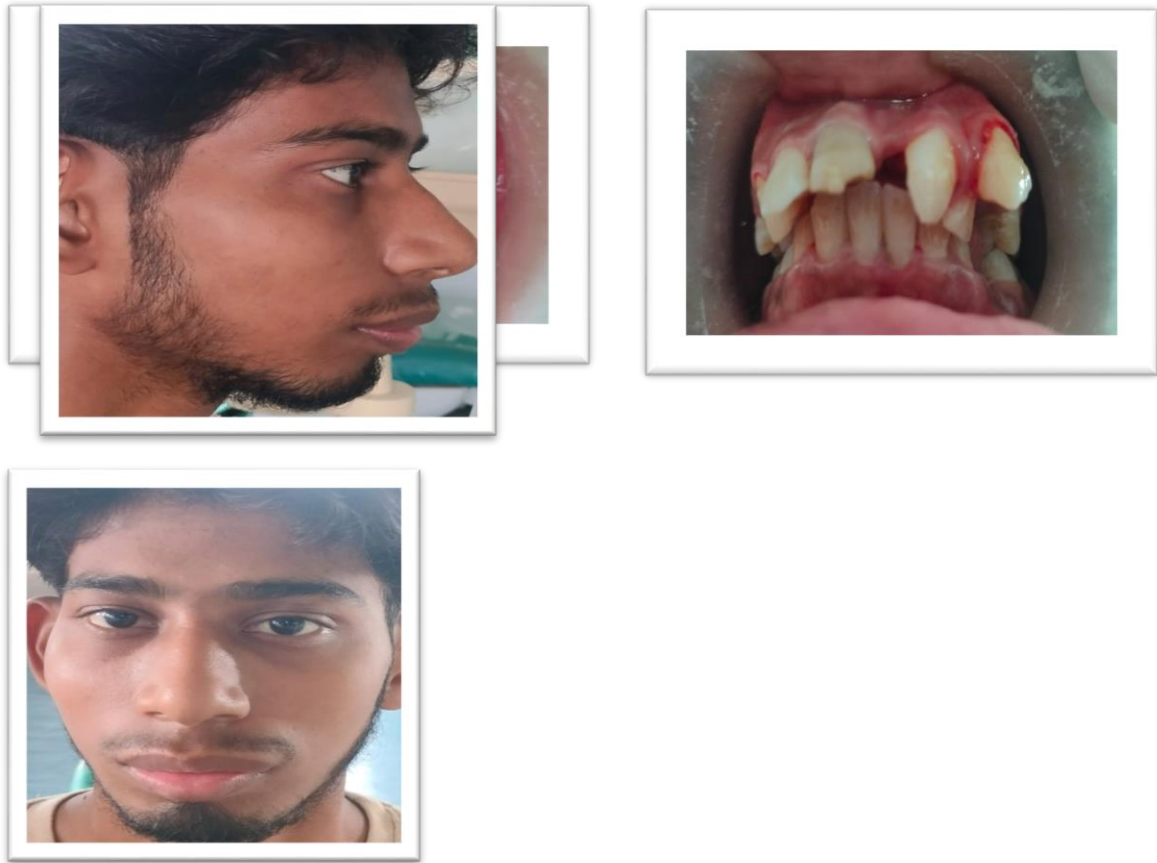

Current Status:-



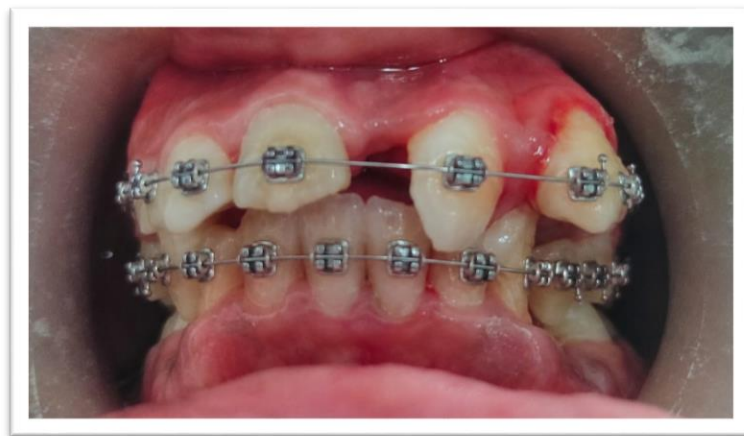

Special Case Record

Patient 1

Date:-07/10/26

Reg No:-15031

Name:-Ayush Raj

Age /Sex:-14/m

Diagnosis:- Angle's class 1 malocclusion ,cross bite present lingually present i.r.t 32 and 42 ,anterior crowding present ,overjet present 8mm, overbite present

Treatment Plan:-All 1st premolar extraction followed by fixed orthodontic treatment

Pre treatment photos:-

