

SARJUG DENTAL COLLEGE

**Hospital Road, Laheriasarai,
Darbhanga – 846003**

Department Of Orthodontics and Dentofacial Orthopedics

Special Case Record for the month of August 2026

Patient 1

DATE – 19.08.2026

REG. NO - 20244

NAME – Nandani Kumari.

AGE / SEX – F/13 Years

DIAGNOSIS

Angles class II skeletal malocclusion with Horizontal growth pattern with Overjet 12mm and overbite 5mm increased.

Stain and calculus present.

Treatment Plan –

Two Phase treatment – phase 1 : - twin block

2:- fixed orthodontic

Pre-Treatment Photographs





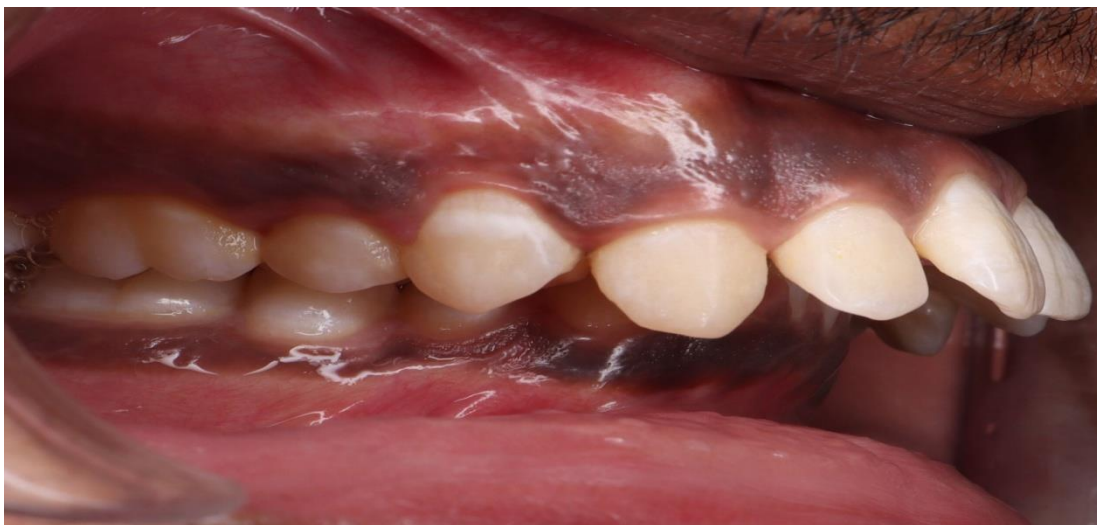

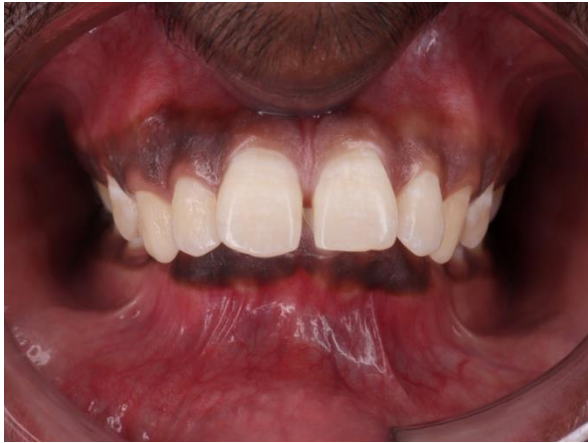

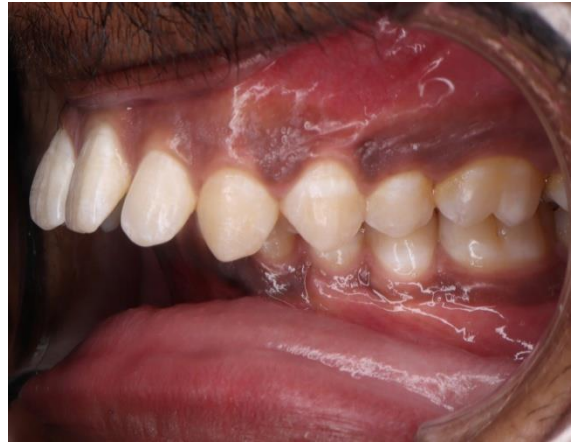

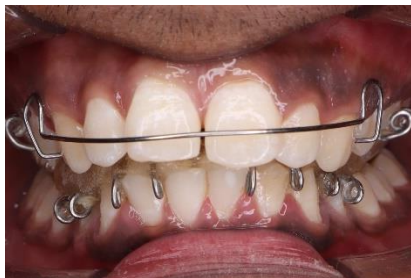

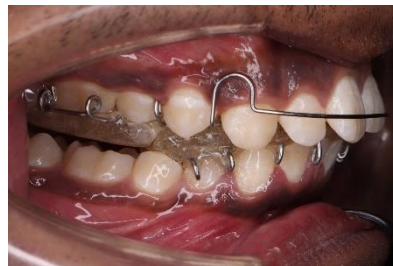

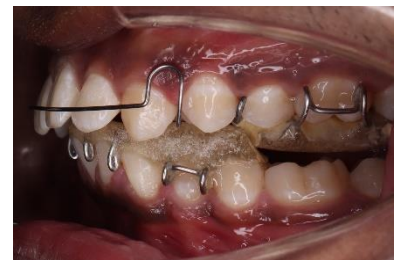

Current Status