

SARJUG DENTAL COLLEGE & MATA R. DEVI DENTAL HOSPITAL

Laheriasarai, DARBHANGA-846003



Approved by Dental Council of India, New Delhi

Recognised by- Govt. of India, Ministry of Health & Family Welfare, New Delhi

Permanently affiliated to- L.N. Mithila University (Darbhanga)

(सेवा ही धर्म)

Reg. No. -

10612

Patient Name -

Dhanush Chari

DATE -

10/08/26

Address -

Enlaelhubani

AGE -

43

SEX -

M

PH. No. -

C/O :-

Patient Complaint of Pus discharge & swelling gums in lower left back tooth since 15th

M/H :-

(Hypertension / DM), Hypertension, Diabetes (DM)

Allergy

Diabetes

Heart/Bleeding Disorder

Pregnancy

Fracture

Non-Vital

Edentulous.

Gingival

Recession

Impacted

Carious Exposed

Malocclusion

Gingivitis

Root Stamp

O/E :-

87634321 | 12345678

87654321 | 12345678

EDCBA | ABCDE

EDCBA | ABCDE

O/E - Dental Caries in 76 & interoral lines

- Tobacco pouch Keratosis in lower lip & labial mucosa

Hyp-

Referred to :-

Investigation :-

BT

CT

HB%

Blood Sugar-

HIV-

FF/PP

Others

X-Ray :-

TOPA

OPG

Valid for one month only.

Ph. No. - 06272-233773

Timing :- Mon to Fri : 09 AM to 01 PM, 02 PM to 04 PM

Sat :- 09.30 AM to 02 PM Sunday Closed





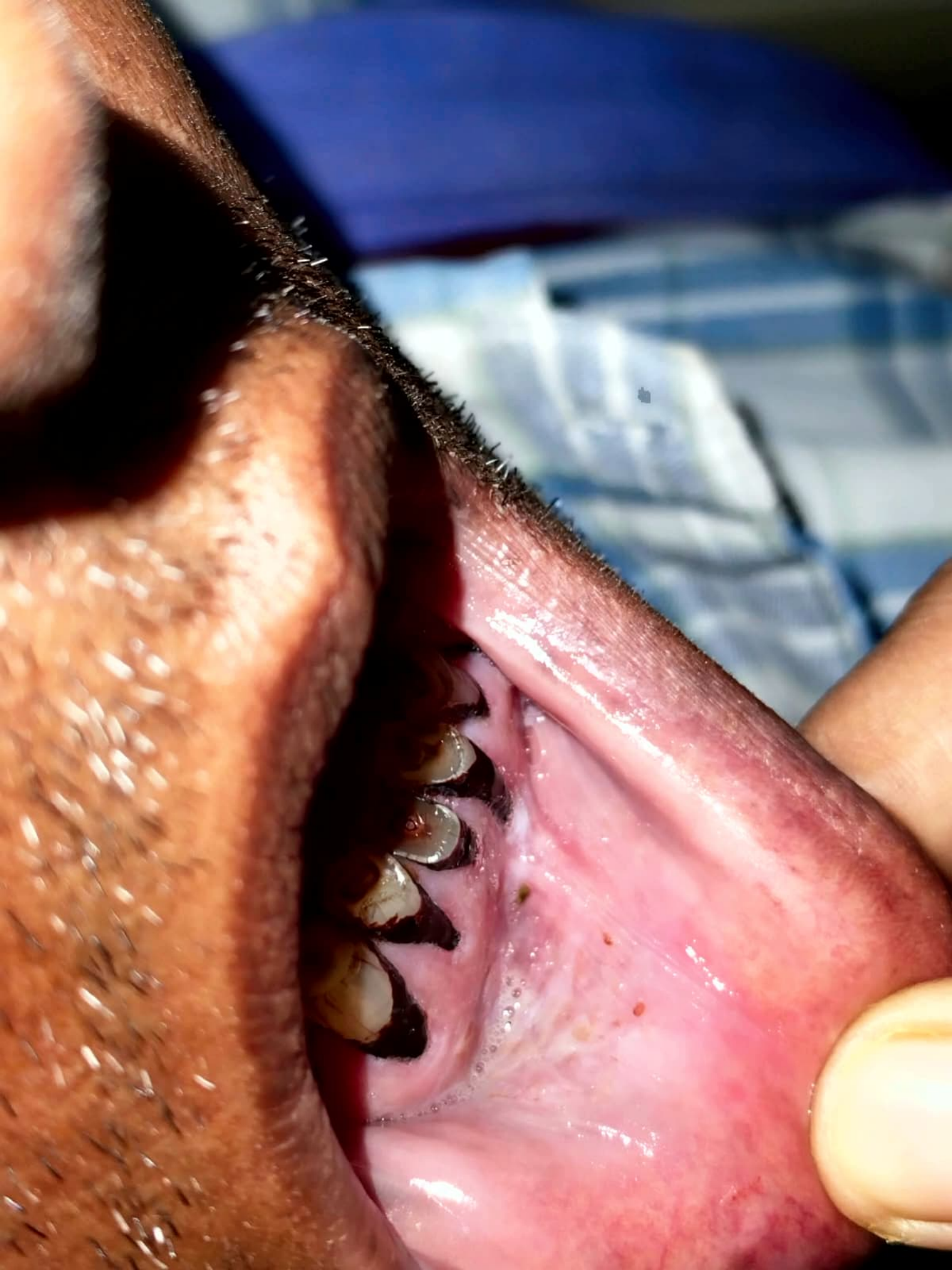

SARJUG DENTAL COLLEGE & HOSPITAL

MATA R.DEVI DENTAL HOSPITAL

Laheriasarai, Darbhanga - 846 003

Approved by - Dental Council of India, New Delhi

Recognized by - Govt. of India, Ministry of Health - Family Welfare, New Delhi

Permanently Affiliated to - L.N.Mithila University, Darbhanga

Reg. No - 11211

DATE - 18-08-2026

Patient Name - **MALTI DEVI**

Address - **MADHUBANI**

AGE - 50

SEX - F

PHNO -

CO:- Patient Complain of pain, Pus discharge & swelling gum in upper right back tooth region since 2 months

M/H:- **N/A**

Allergy	Diabetes	Hypertension	Bleeding Disorder	Pregnancy	Others
---------	----------	--------------	-------------------	-----------	--------

O/E:-

8	7	6	5	4	3	2	1	1	2	3	4	5	6	7	8
8	7	6	5	4	3	2	1	1	2	3	4	5	6	7	8

E	D	C	B	A	A	B	C	D	E
E	D	C	B	A	A	B	C	D	E

O/E - Grossly decayed in (Molars)

- Dental Caries in

- Candidiasis on the dorsal surface of Tongue lateral border

Referred to:-

Investigation:-

BP

BT

CT

HB%

Blood Sugar-

FF/PP

Others

HIV

X-Ray:-

IOPA

OPG





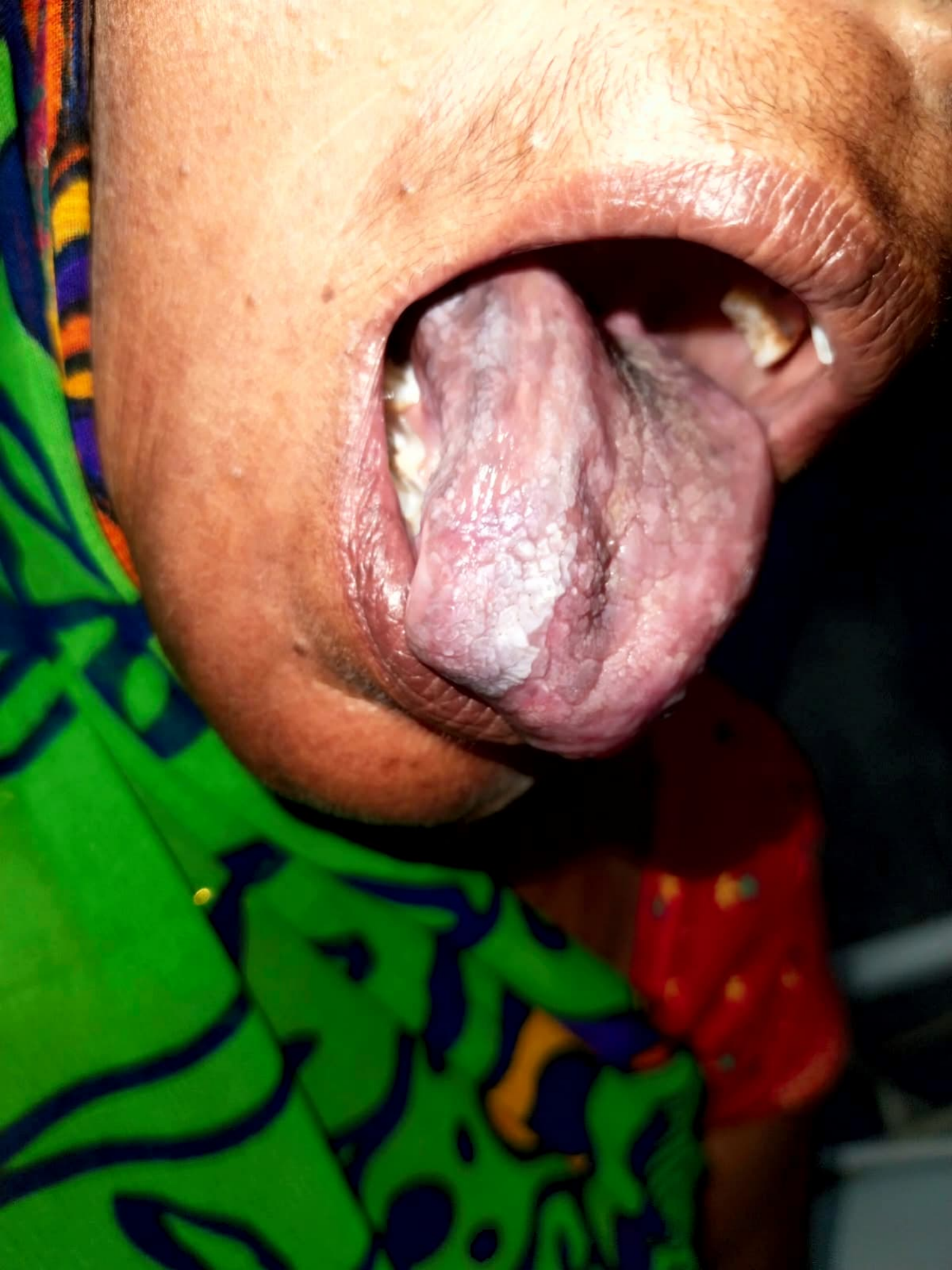

SARJUG DENTAL COLLEGE & HOSPITAL

&

MATA R.DEVI DENTAL HOSPITAL

Laheriasarai, Darbhanga - 846 003

Approved by - Dental Council of India, New Delhi

Recognized by - Govt. of India, Ministry of Health Family Welfare, New Delhi

Permanently Affiliated to - L.N.Mithila University, Darbhanga

Reg. No - 11653

DATE - 24-08-2026

Patient Name - DILIP KUMAR MAHTO

AGE - 56

SEX - M

Address - SAHARGHAT

PHNO -

C/O:- Patient complain of burning sensation in lower left lateral border of tongue

M/H:- Hypertension (cur), Diabetes (cur), Thyroid (UIM)

Allergy	Diabetes	Hypertension	Bleeding Disorder	Pregnancy	Others
---------	----------	--------------	-------------------	-----------	--------

O/E:-

8 7 6 5 4 3 2 1	1 2 3 4 5 6 7 8
8 7 6 5 4 3 2 1	1 2 3 4 5 6 7 8

EDCBA	ABCDE
EDCBA	ABCDE

O/C:- Sharp cusp in
- Generalized attrition

Tobacco pouch stomatitis in lower right labial
- plaque form of leukoplakia at left lateral border of tongue

Referred to:- M/O - poor & khanni chewing (4-5 times) a day since 20 years

Investigation:-

BP
BT
CT
HB%
Blood Sugar-

FF/PP
Others

X-Ray:-
IOPA

OPG

Re is pronounced 2



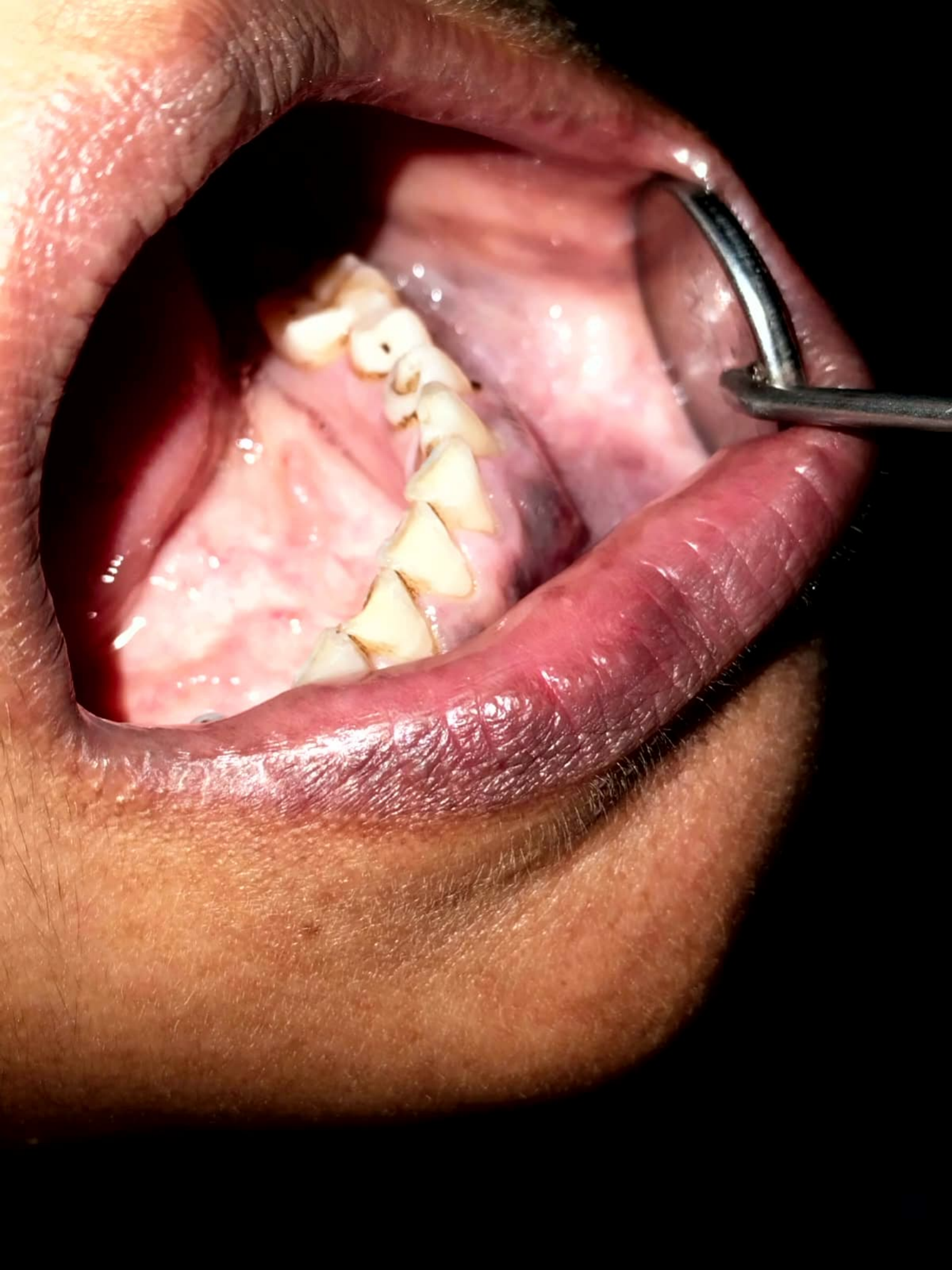

585

PATIENT - VINOD MISHRA
 BENTA

DATE - 22-08-2026

AGE - 42 SEX - M

PHNO -
 Patient Complaint of burning sensation & reduced mouth opening

Medical History

Diabetes	Hypertension	Bleeding Disorder	Pregnancy	Others
----------	--------------	-------------------	-----------	--------

4321	12345678
4321	12345678

BA	ABCDE
BA	ABCDE

O/C - Blanching present on both side of Buccal mucosa

- Burning sensation present
- Reduced Mouth opening - 19mm

Provisional Diagnosis: OSHF at both side buccal mucosa
 Habit of chewing tobacco

H/O - Guttura Chewing (5-6 times) a day since 10 years

on:-

Delico.

gar-

- ① Quit the Habit
- ② Mouth opening bettering exercise
- ③ Increase intake of green leafy vegetables like Spinach, Papaya, Cucumber

- Rx ① SM Fibero - BD - 30 tablets
 ② Oint - Kenocort - 4 times
 ③ Tab Azel - 30 tablets
- 30 days

Handwritten signature/initials







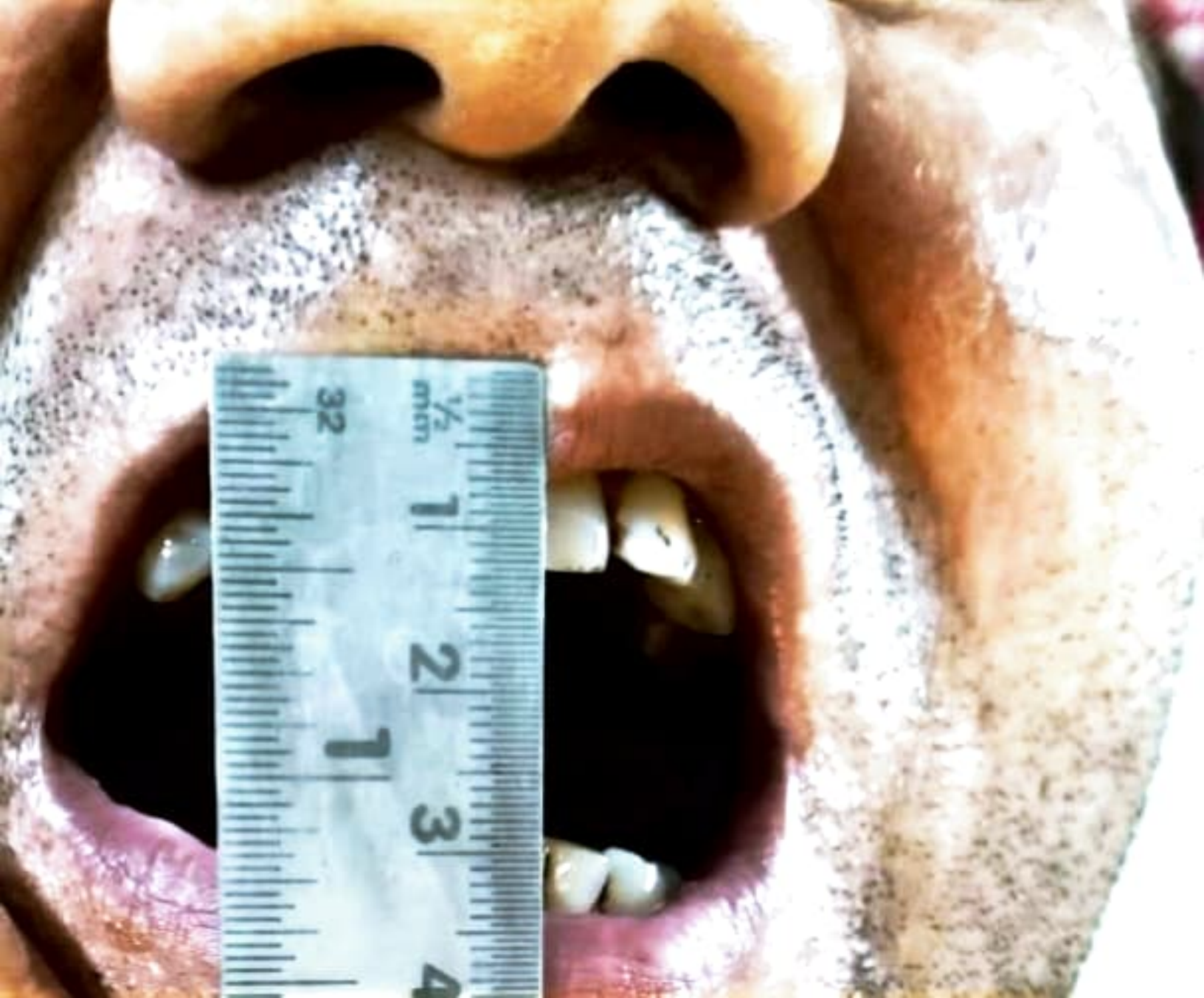

SARJUG DENTAL COLLEGE & HOSPITAL

& MATA R.DEVI DENTAL HOSPITAL

Laheriasarai, Darbhanga - 846 003

Approved by - Dental Council of India, New Delhi
Recognized by - Govt. of India, Ministry of Health, Family Welfare, New Delhi
Permanently Affiliated to - L.N.Mithila University, Darbhanga

Reg. No - 11109

DATE - 17-08-2026

Patient Name - SANTOSH KR. DAS

AGE - 41

SEX - M

Address - MADHUPUR

PHNO -

CO:- Patient complain of pain in the lower left and right back tooth.

M/H:- NRH

Allergy	Diabetes	Hypertension	Bleeding Disorder	Pregnancy	Others
---------	----------	--------------	-------------------	-----------	--------

O/E:-

8 7 6 5 4 3 2 1	1 2 3 4 5 6 7 8
8 7 6 5 4 3 2 1	1 2 3 4 5 6 7 8

EDCBA	ABCDE
EDCBA	ABCDE

O/E: Periodontal pocket 11-1

Tobacco pouch Keratosis 11-1

76 / 67
678

Referred to:-

Investigation:-

BP

BT

ET

HB%

Blood Sugar-

FF/PP

Others

HIV Test-

X-Ray:-

IOPA

OPG

76 / 67

Timing:- Mon to Fri : 09 AM to 01 PM 02 PM to 4 PM
Sat:- 09 AM to 01 PM, Sunday Closed





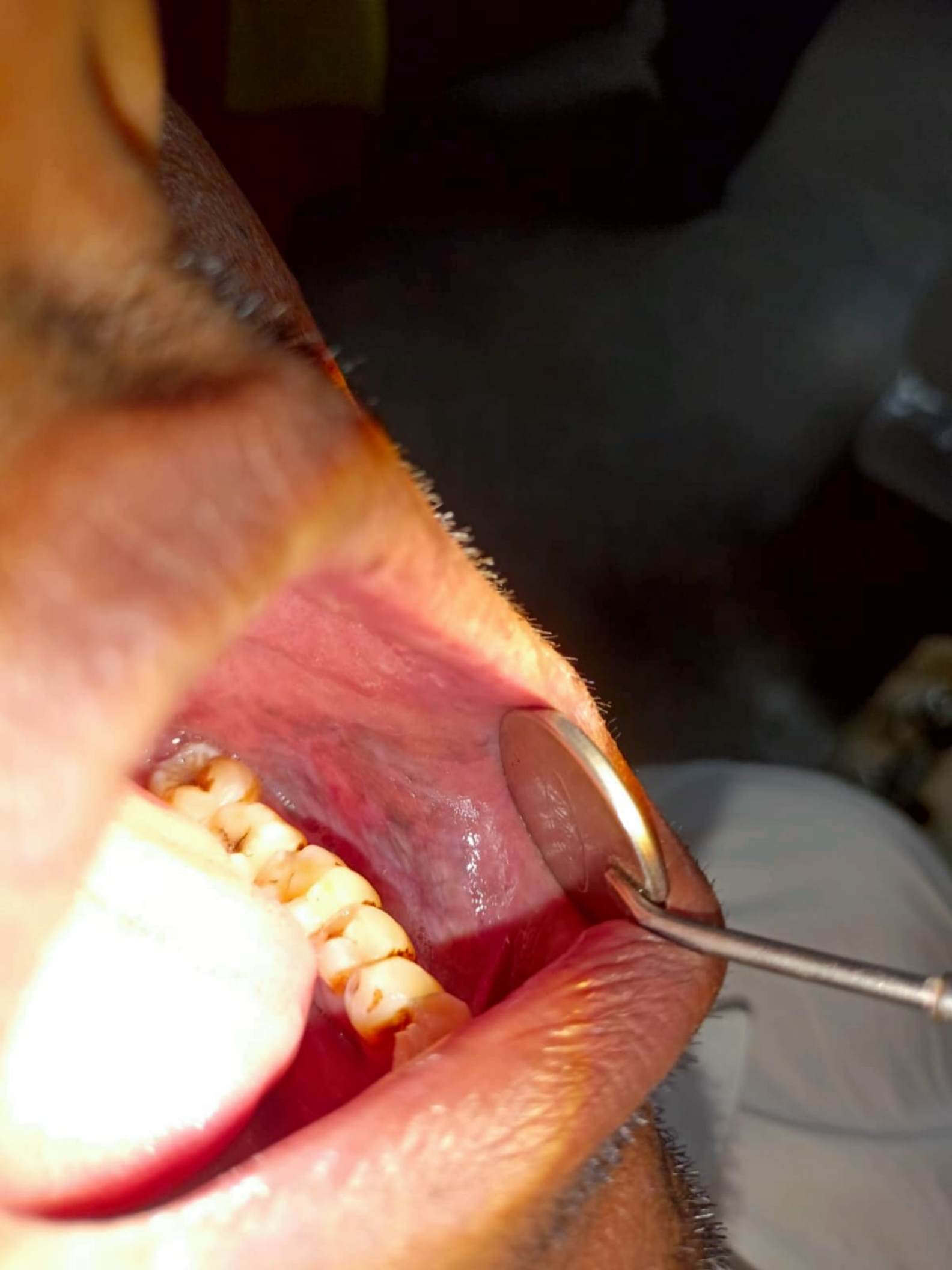

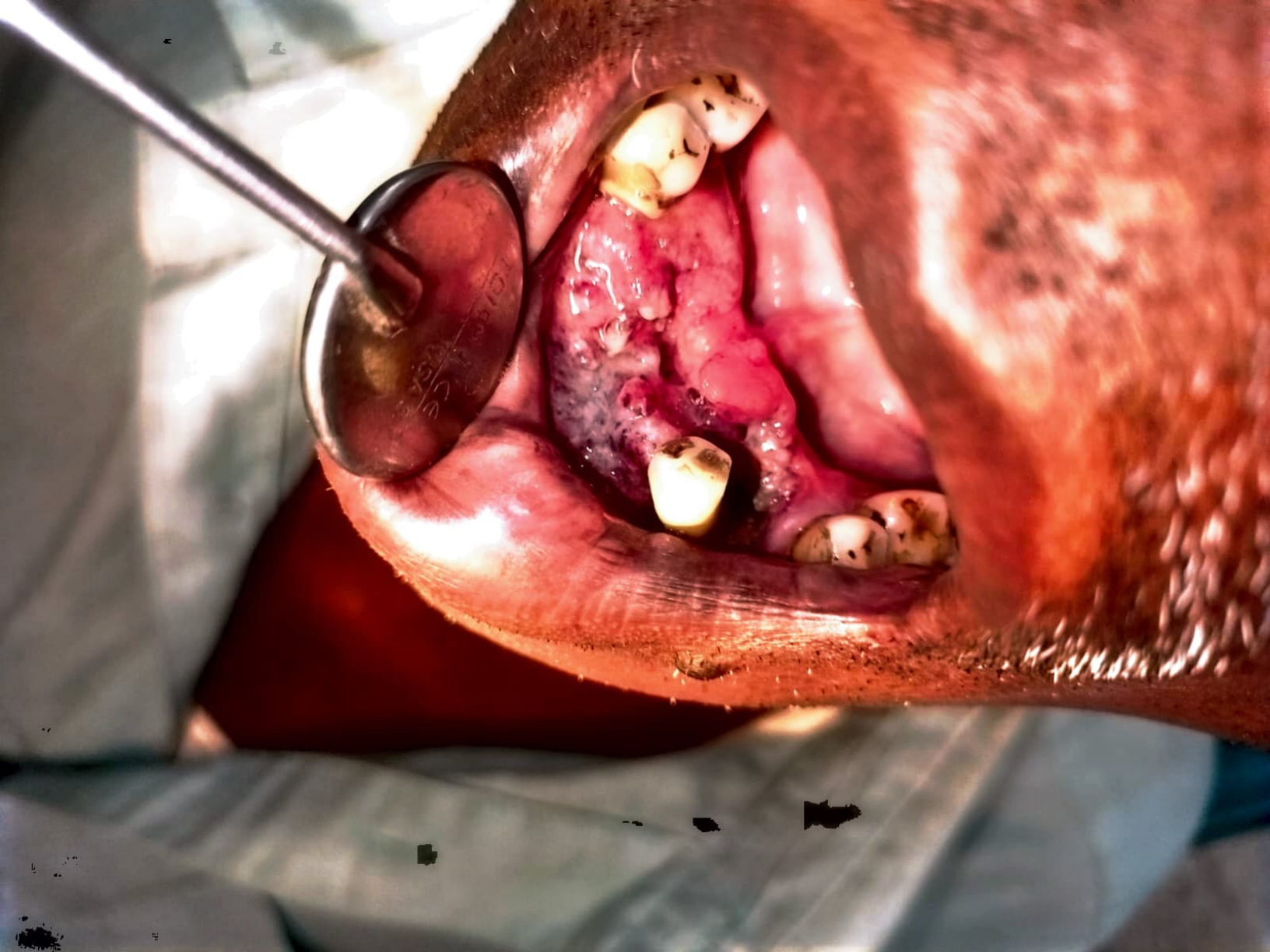

SARJUG DENTAL COLLEGE & MATA R. DEVI DENTAL HOSPITAL

Laheriasarai, DARBHANGA-846003



Approved by Dental Council of India, New Delhi
Recognised by- Govt. of India, Ministry of Health & Family Welfare, New Delhi
Permanently affiliated to- L.N. Mithila University (Darbhanga)

(सेवा ही धर्म)

Reg. No. -

Patient Name -

Address -

C/O :-

M/H :-

11386

Yadu Mandal

Darhi

Patient complains on pain in the lower front tooth region since 1 month and ulcerative growth in lower front region of mouth.

NRH

DATE - 20/08/26

AGE - 51 SEX - M

PH. No. - 8433592510

Allergy	Diabetes	Heart/Bleeding Disorder	Pregnancy	Fracture	Non-Vital	Edentulous.
Gingival	Reccssion	Impacted	Carious Exposed	Malocclusion	Gingivitis	Root Stamp

O/E :-

87634321 | 12345678

87654321 | 12345678

EDCBA | ABCDE

EDCBA | ABCDE

O/E. Ulceroproliferative growth at lower anterior alveolus & floor of mouth. Margins are ill-defined.

Pdx. Malignancy at lower anterior alveolus and floor of mouth.

Referred to :-

Investigation :-

Pt referred to Oral Pathology for further evaluation.

BT

LCF

HB%

Blood Sugar

HIV Test

FF/PP

Others

X-Ray :-

TOPA

OPG

(Digital)





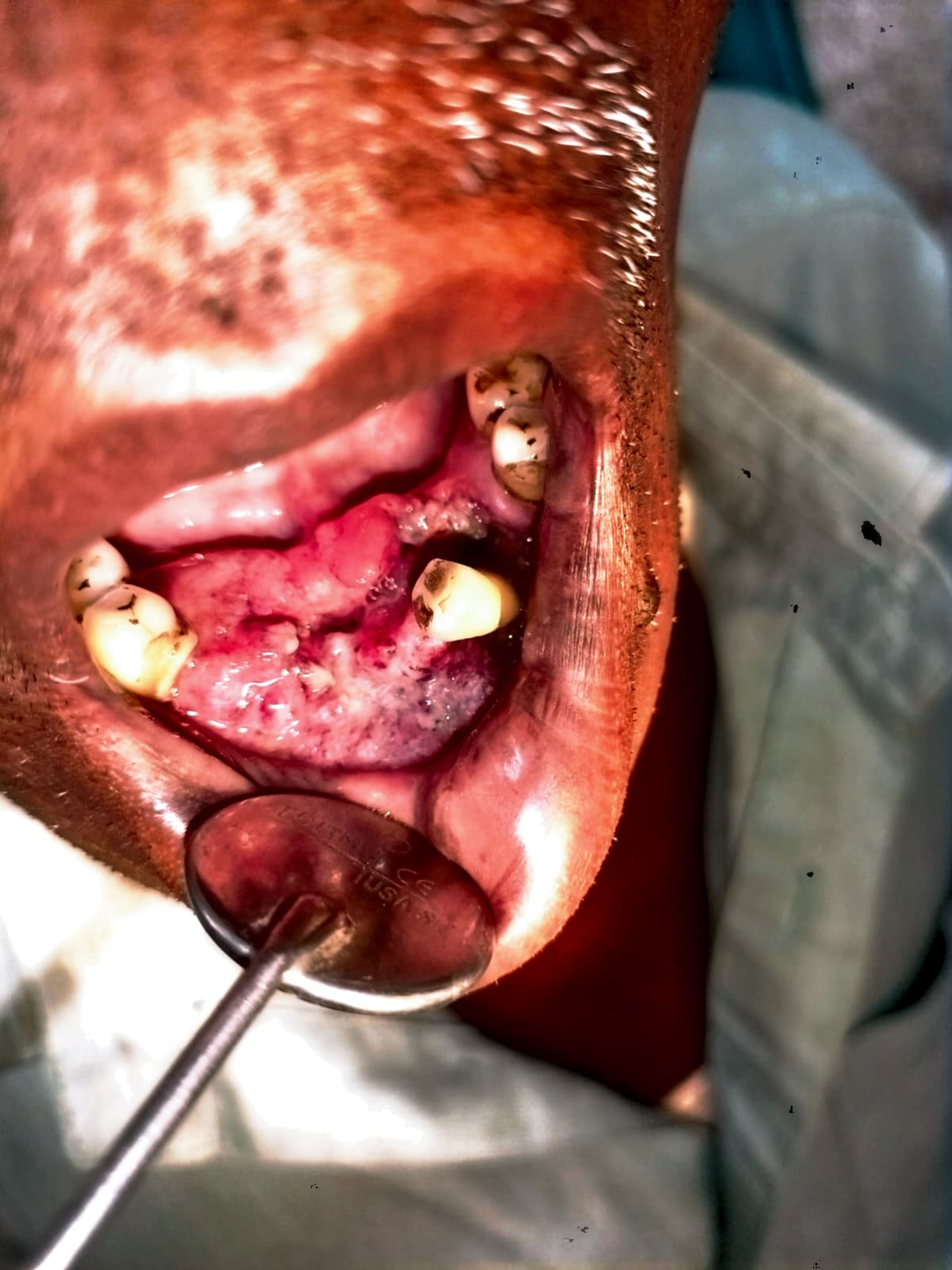

SARJUG DENTAL COLLEGE & HOSPITAL & MATA R.DEVI DENTAL HOSPITAL

Laheriasarai, Darbhanga - 846 003

Approved by - Dental Council of India, New Delhi

Recognized by - Govt. of India, Ministry of Health - Family Welfare, New Delhi

Permanently Affiliated to - L.N.Mithila University, Darbhanga

Reg. No - 9943

DATE - 01-08-2026

Patient Name - SHATRUDHAN SAH

AGE - 60

SEX - M

Address - CHHATWAN

PHNO -

C/O :- Patient complains of pain in the lower left back tooth region since 1 months.

M/H:- NRH

Allergy	Diabetes	Hypertension	Bleeding Disorder	Pregnancy	Others
---------	----------	--------------	-------------------	-----------	--------

O/E:-

8 7 6 5 4 3 2 1	1 2 3 4 5 6 7 8
8 7 6 5 4 3 2 1	1 2 3 4 5 6 7 8

E D C B A	A B C D E
E D C B A	A B C D E

a/e - ulceroproliferative growth present in left vestibule region.
' Unhealed extraction socket.

Referred to:-

Investigation:-

BP

BT

CT

HB%

Blood Sugar

FF/PP

Others

HIV Test

X-Ray:-

IOPA

LOG
(Digital)

Valid for one month only.

Ph.No. - 06272-233775

Timing:- Mon to Fri : 09 AM to 01 PM 02 PM to 4 PM
Sat:- 09 AM to 01 PM, Sunday Closed





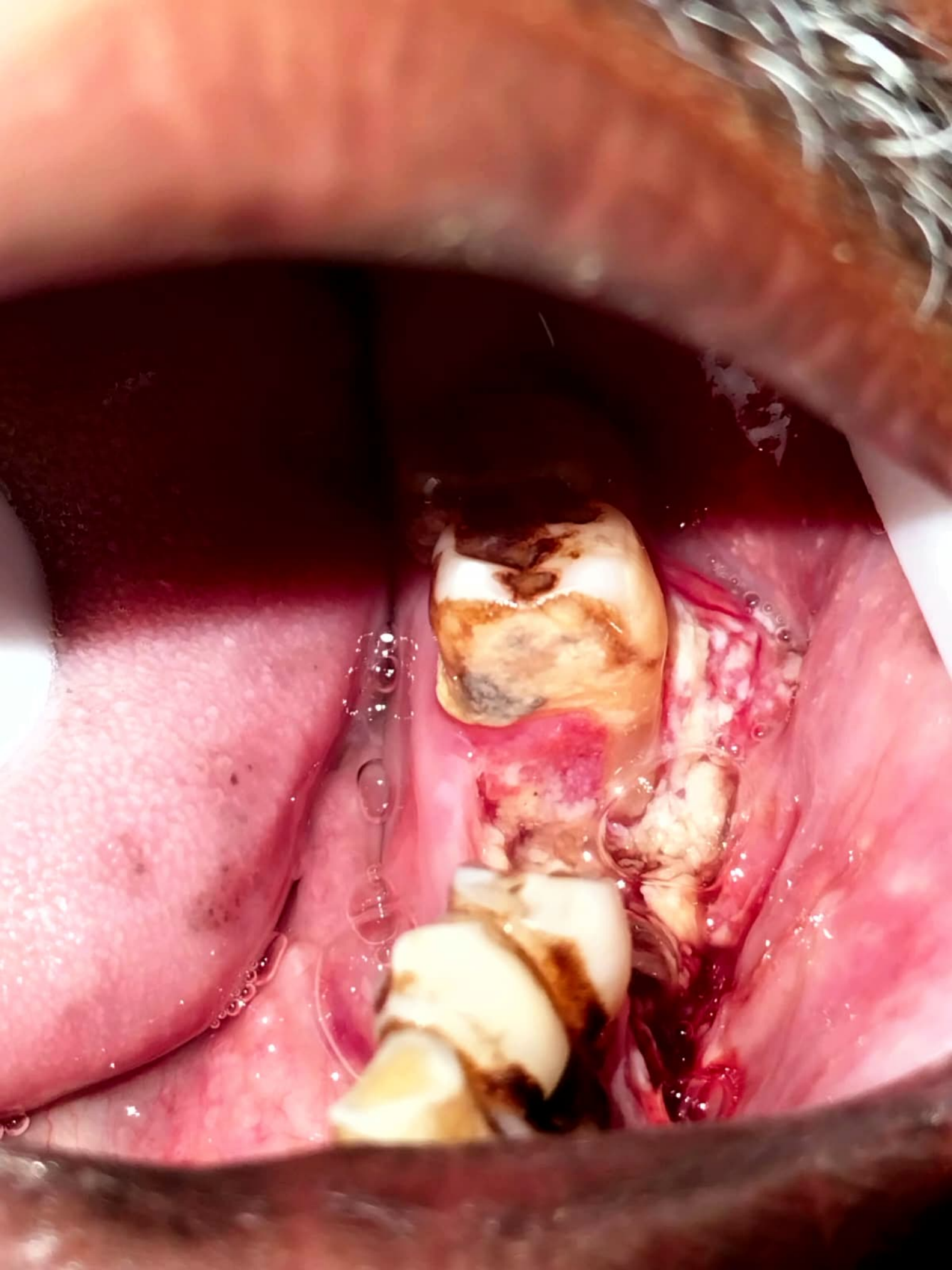

SARJUG DENTAL COLLEGE & HOSPITAL & MATA R.DEVI DENTAL HOSPITAL

Laheriasarai, Darbhanga - 846 003

Approved by - Dental Council of India, New Delhi
Recognized by - Govt. of India, Ministry of Health Family Welfare, New Delhi
Permanently Affiliated to - L.N.Mithila University, Darbhanga

Reg. No - 10117

DATE - 04-08-2026

Patient Name - VIJAY THAKUR

AGE - 63 SEX - M

Address - KAMTAUL

PHNO -

C/O:- Patient complain of Pain in upper right back tooth region
2 days ago and growing since 3 months

M/H:- Diabetes (VIM) H/O Pan chewing 1-2 times a day, tobacco chewing 3-4 times a day

Allergy	Diabetes	Hypertension	Bleeding Disorder	Pregnancy	Others	Posterior
---------	----------	--------------	-------------------	-----------	--------	-----------

O/E:-

O/C:- Ulcerative granulation at soft palate, uvula

8 7 6 5 4 3 2 1	1 2 3 4 5 6 7 8
8 7 6 5 4 3 2 1	1 2 3 4 5 6 7 8

F D C B A	A B C D E
F D C B A	A B C D E

Referred to:-

Investigation:-

BP

BT

CT

HB%

Blood Sugar-

FF/PP

Others

X-Ray:-

IOPA

OPG

Pt referred to Oral Pathology.

NH





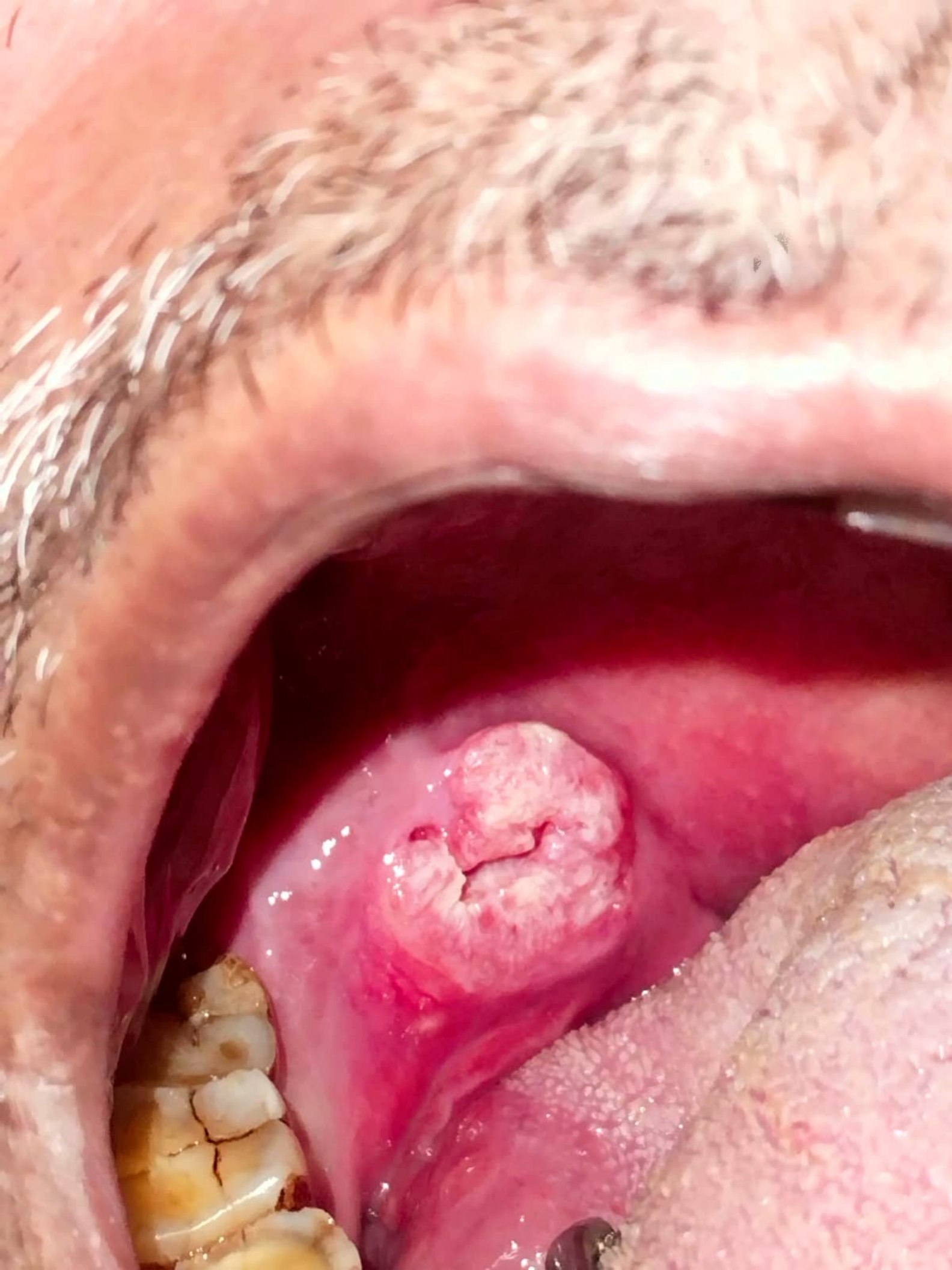

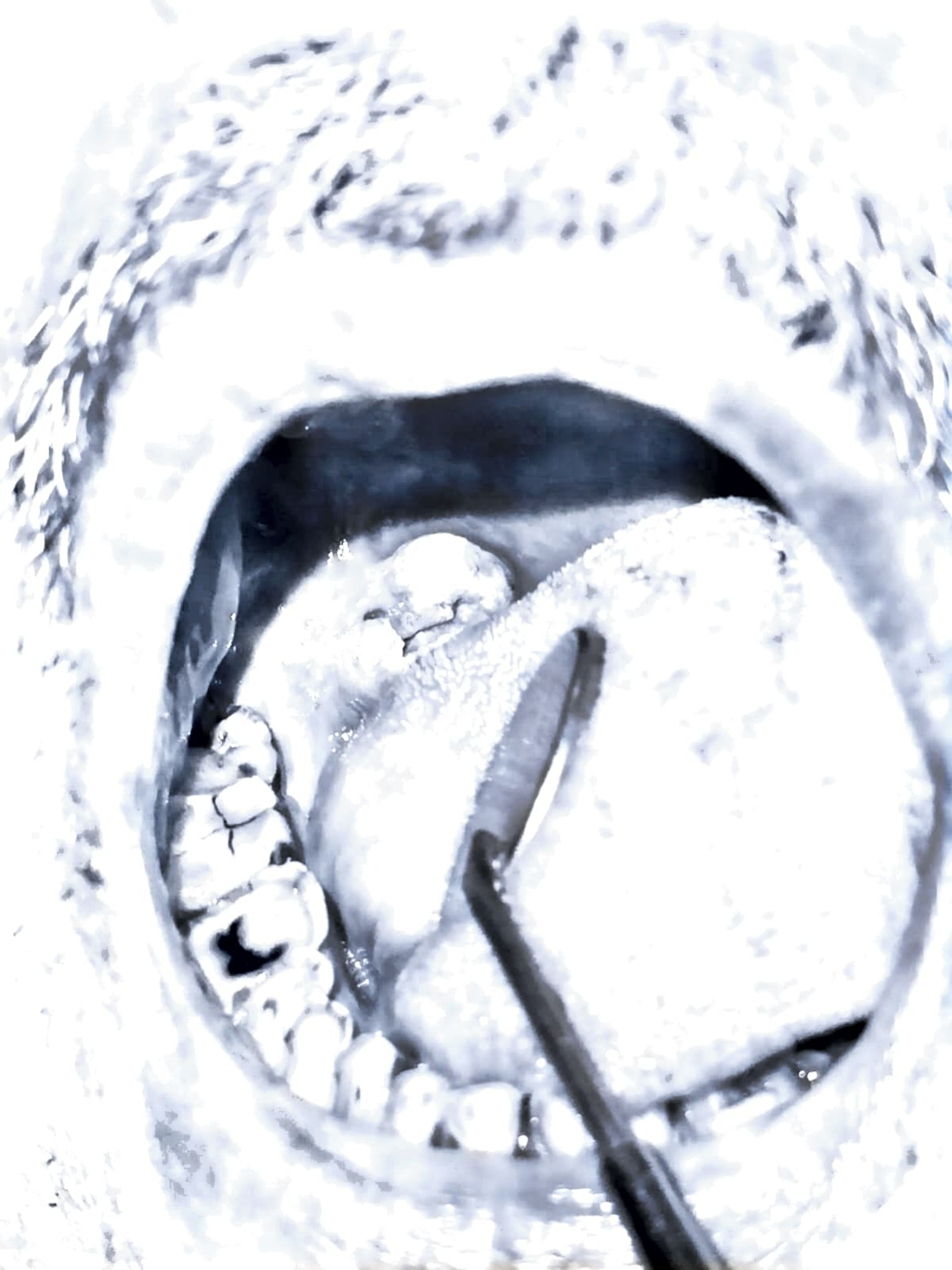

SARJUG DENTAL COLLEGE & MATA R. DEVI DENTAL HOSPITAL

Laheriasarai, DARBHANGA-846003



Approved by Dental Council of India, New Delhi
Recognised by- Govt. of India, Ministry of Health & Family Welfare, New Delhi
Permanently affiliated to- L.N. Mithila University (Darbhanga)

(सेवा ही धर्म)

Reg. No. -

Patient Name -

Address -

C/O :-

103 J. E. J. J.

DATE - 06/07/26

AGE - 23

SEX - CT

PH. No. -

Chief Complaint :- Patient Complaint of restricted mouth opening since 1 week

M/H :- MRH

Allergy	Diabetes	Heart/Bleeding Disorder	Pregnancy	Fracture	Non-Vital	Edentulous.
---------	----------	-------------------------	-----------	----------	-----------	-------------

Gingival	Reccssion	Impacted	Carious Exposed	Malocclusion	Gingivitis	Root Stamp
----------	-----------	----------	-----------------	--------------	------------	------------

O/E :-

87634321 | 12345678

87654321 | 12345678

EDCBA | ABCDE

EDCBA | ABCDE

O/E - Restricted mouth opening - 12mm

- OSMF seen on oral mucosa

Buccal mucosa

- OSMF Grade III clinical & functional grade III

Referred to :-

Investigation :-

Advice -

- ① Quit the Habit
- ② Mouth stretching exercise
- ③ Increase intake of green leafy vegetables like Spinach, papaya, Cucumber

FF/PP

Others

X-Ray :-

TOPA

- ① SM Fibero - BD ≤ 0 - 30 tablets
- ② Oint. Kenacort - 4 times
- ③ Aquasol - 30 tablets - 01

15 days

OPG Digital

Valid for one month only.

Ph. No. - 06272-233773

Timing :- Mon to Fri : 09 AM to 01 PM, 02 PM to 04 PM

Sat :- 09.30 AM to 02 PM Sunday Closed



