

Dept. Of Oral & Maxillofacial Surgery

Sarjug Dental College & Hospital

CLINICAL CASE REPORT Aug 2026

SL.No.	Pt. Profile	Diagnosis	Radiographic finding	Photographs	Treatment done
1	Arodhi Devi Age- 65yr/F Reg. No.-10177 Date- 11-08-2026	Osteoma as per Histopathological	Well defined radio opaque mass noted i.r.t. 35,36,37 region with radiolucent margin.		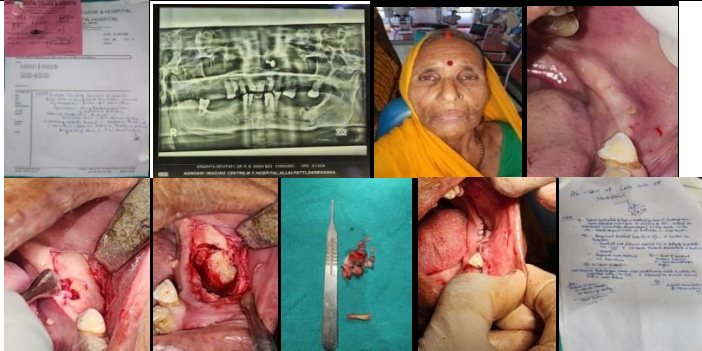 Complete excision done under LA closure done in layer
2	Sangeeta Kumari Age- 35yr/F Reg. No.-10224 Date- 13-08-2026		Well defined radio opaque mass noted i.r.t. 48 region. Severe bone loss noted i.r.t. 46 & 47		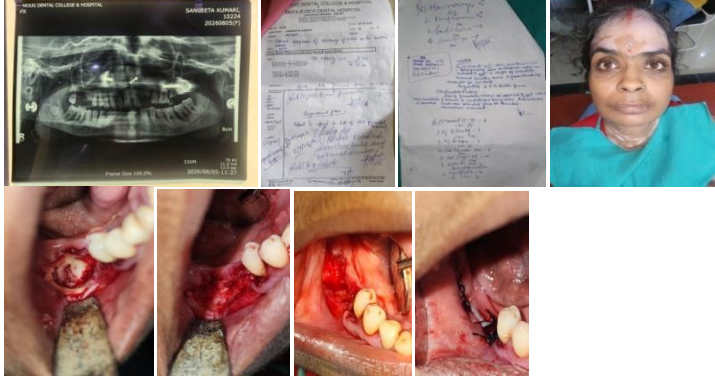 Surgical extraction of 46 and 47 with decortication with bone grinding done on 47,48 region. Primary suturing & P.O instruction given.
3	Pramila Devi Age- 60yr/F Reg.No.-11754 Date-25-08-2026	Radicular cyst / periapical granuloma	Well defined radiolucent area extending from 13 to 23 noted		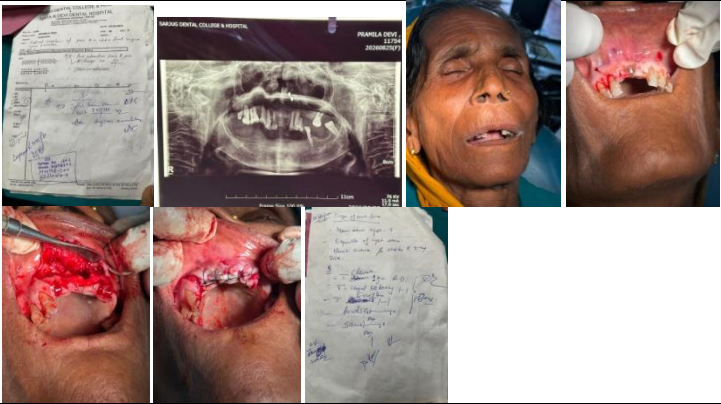 Enucleation of Cyst i.r.t. 11,12,13,21,22,23 region under L.A . Primary closure done.