



PARJUG DENTAL COLLEGE & HOSPITAL & MATA R.DEVI DENTAL HOSPITAL

Laheriasarai, Darbhanga - 846 003

Approved by - Dental Council of India, New Delhi
Recognized by - Govt. of India, Ministry of Health Family Welfare, New Delhi
Permanently Affiliated to - L.N.Mithila University, Darbhanga

Reg. No - 3843

DATE - 19-05-2026

Patient Name - DURGANAND KUMAR

AGE - 21

SEX - M

Address - ZEROGA

PHNO -

C/O :- Patient Complains of sensitivity in lower right left and front teeth region since 1 week

M/H:- MRU

Allergy	Diabetes	Hypertension	Bleeding Disorder	Pregnancy	Others
---------	----------	--------------	-------------------	-----------	--------

O/E:-

8 7 6 5 4 3 2 1	1 2 3 4 5 6 7 8
8 7 6 5 4 3 2 1	1 2 3 4 5 6 7 8

EDCBA	ABCDE
EDCBA	ABCDE

O/E - Stain grade II
calculus grade II
Apthous ulcer present on labial mucosa
ref

Referred to:-

Investigation:-

BP

BT

CT

HB%

Blood Sugar-

FF/PP

Others

H2N4S1

X-Ray:-

IOPA

OPG

Rx

Cap Becussule
10-1

Oint Kamaxol
4 times a day

X05 days

ref









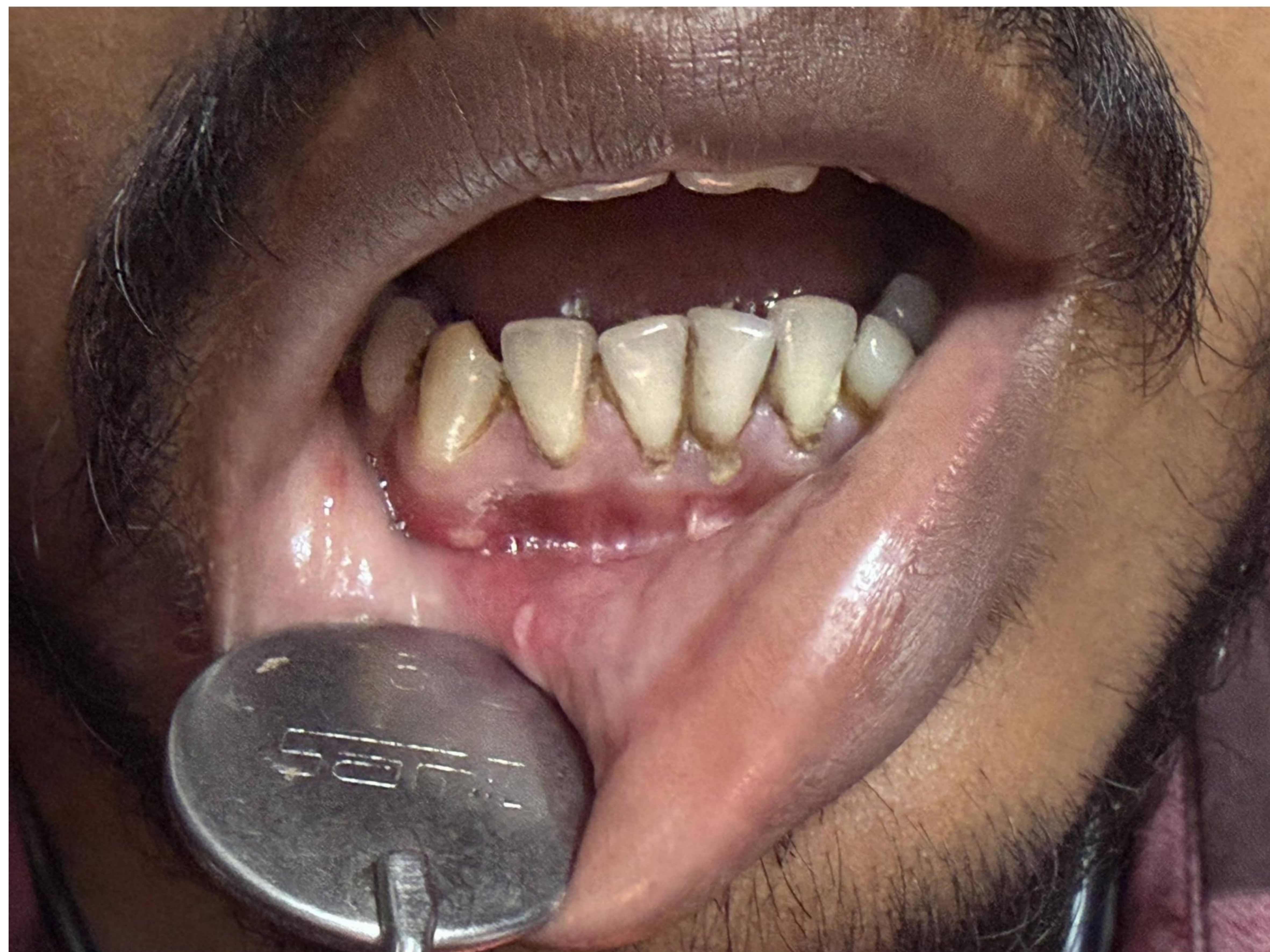

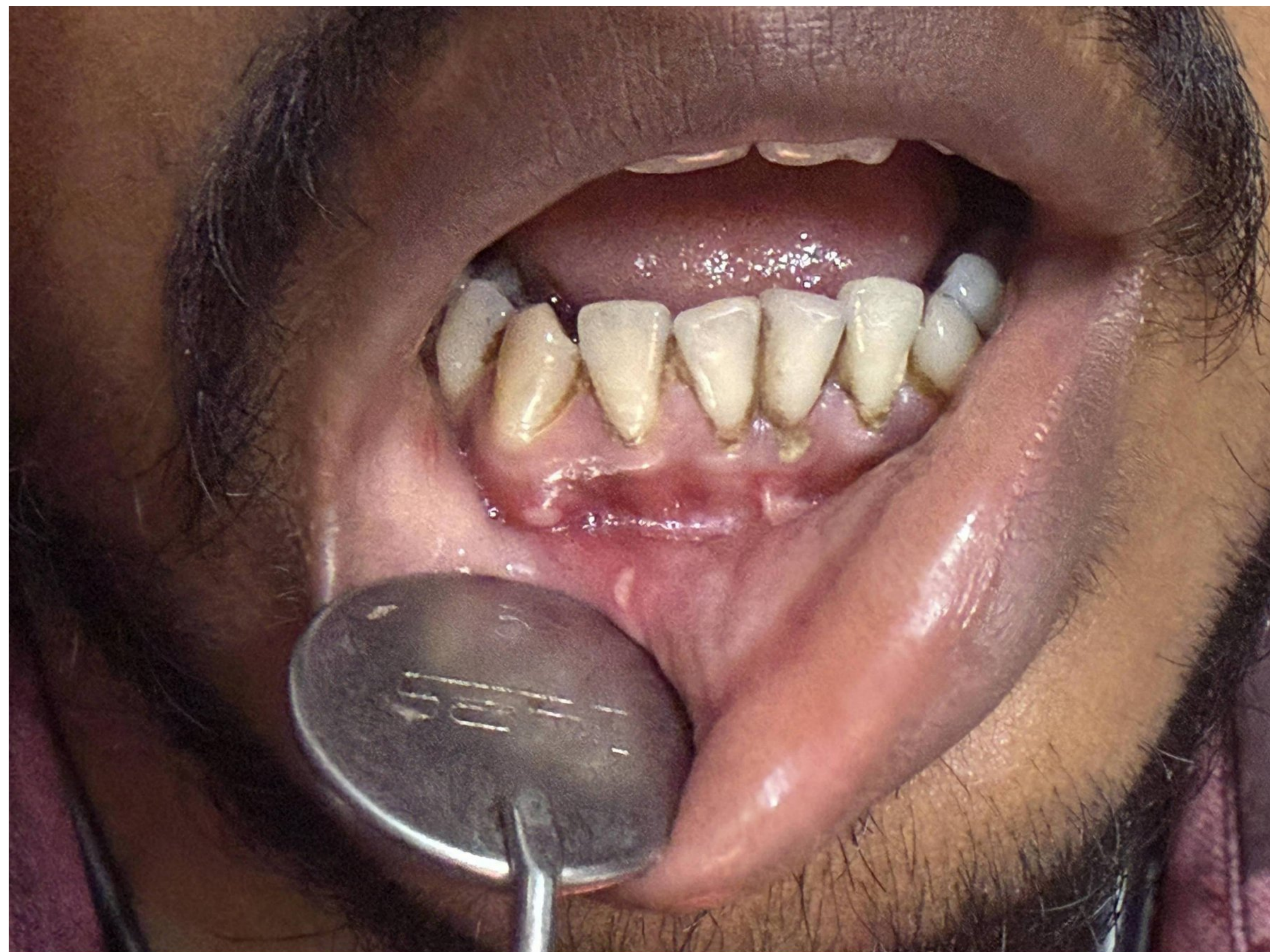

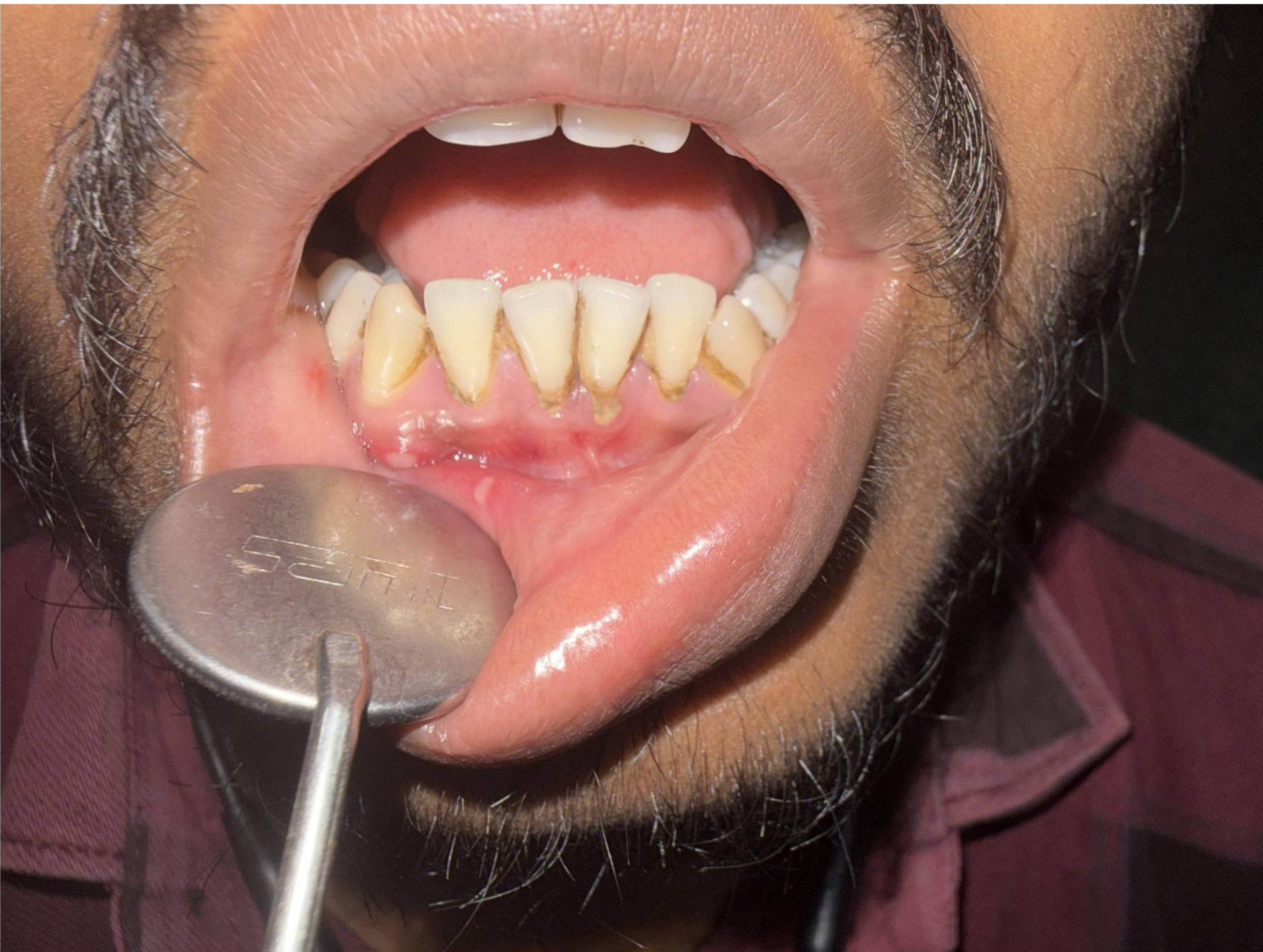

SARJUG DENTAL COLLEGE & HOSPITAL & MATA R.DEVI DENTAL HOSPITAL

Laheriasarai, Darbhanga - 846 003

Approved by - Dental Council of India, New Delhi
Recognized by - Govt. of India, Ministry of Health Family Welfare, New Delhi
Permanently Affiliated to - L.N.Mithila University, Darbhanga

DATE - 29-05-2026

Reg. No - 4644

Patient Name - SUJEET KAPRI

AGE - 35

SEX - M

Address - BHOJ PANDAUL

PHNO -

C/O :- Patient complains of reduce mouth opening

M/H:- NRS

Allergy	Diabetes	Hypertension	Bleeding Disorder	Pregnancy	Others
---------	----------	--------------	-------------------	-----------	--------

O/E:-
8 7 6 5 4 3 2 1 | 1 2 3 4 5 6 7 8
8 7 6 5 4 3 2 1 | 1 2 3 4 5 6 7 8

O/E - ~~OSMF~~ Reduced mouth opening 28 cm.

Burning sensation present
OSMF

Marble like appearance
present on left & right
mucosa.

EDCBA | ABCDE
EDCBA | ABCDE

Referred to:-

Investigation:-

BP
BT
CT
HB%
Blood Sugar-

FF/PP
Others

Handwritten signature

X-Ray:-
IOPA

OPG









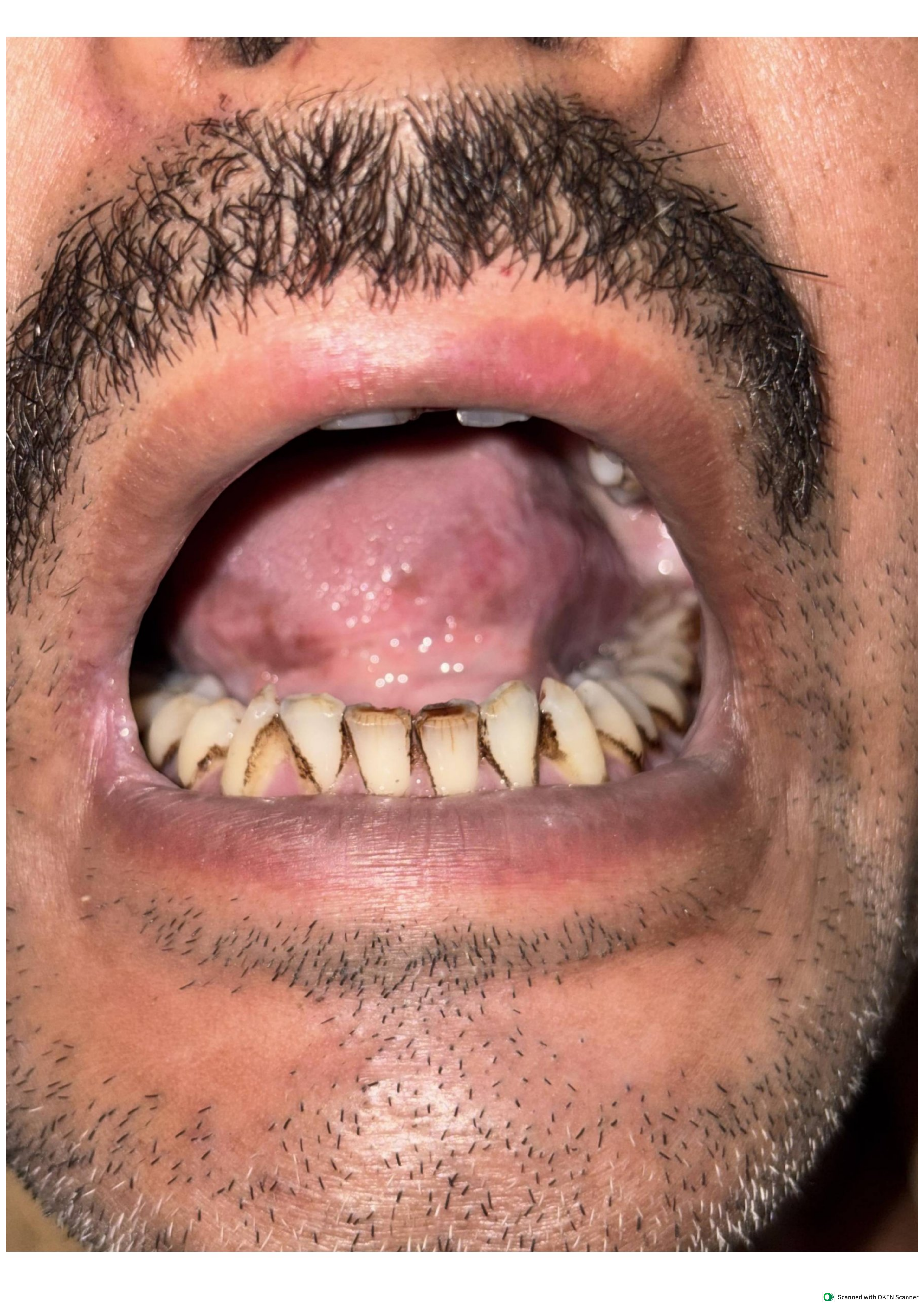

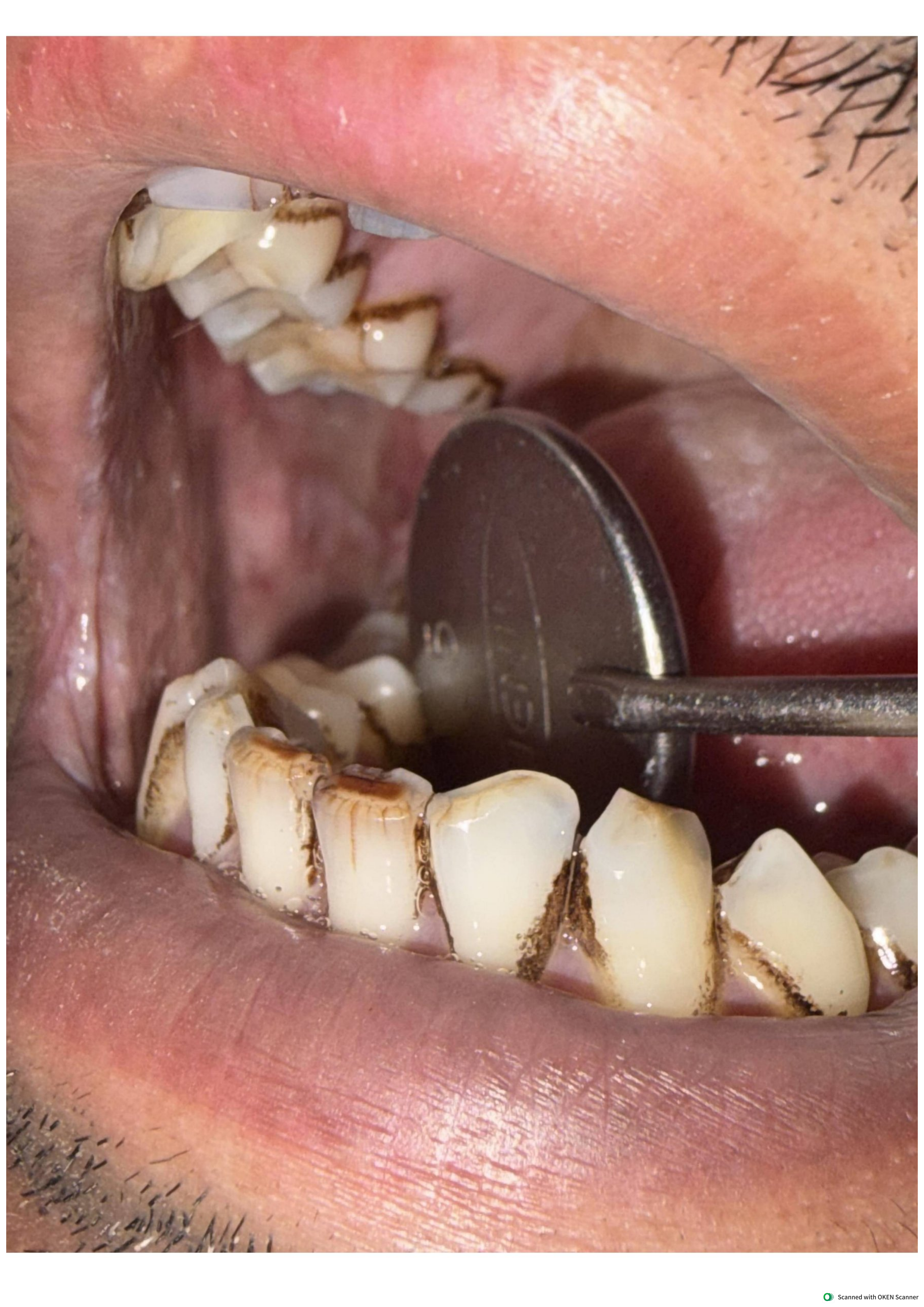

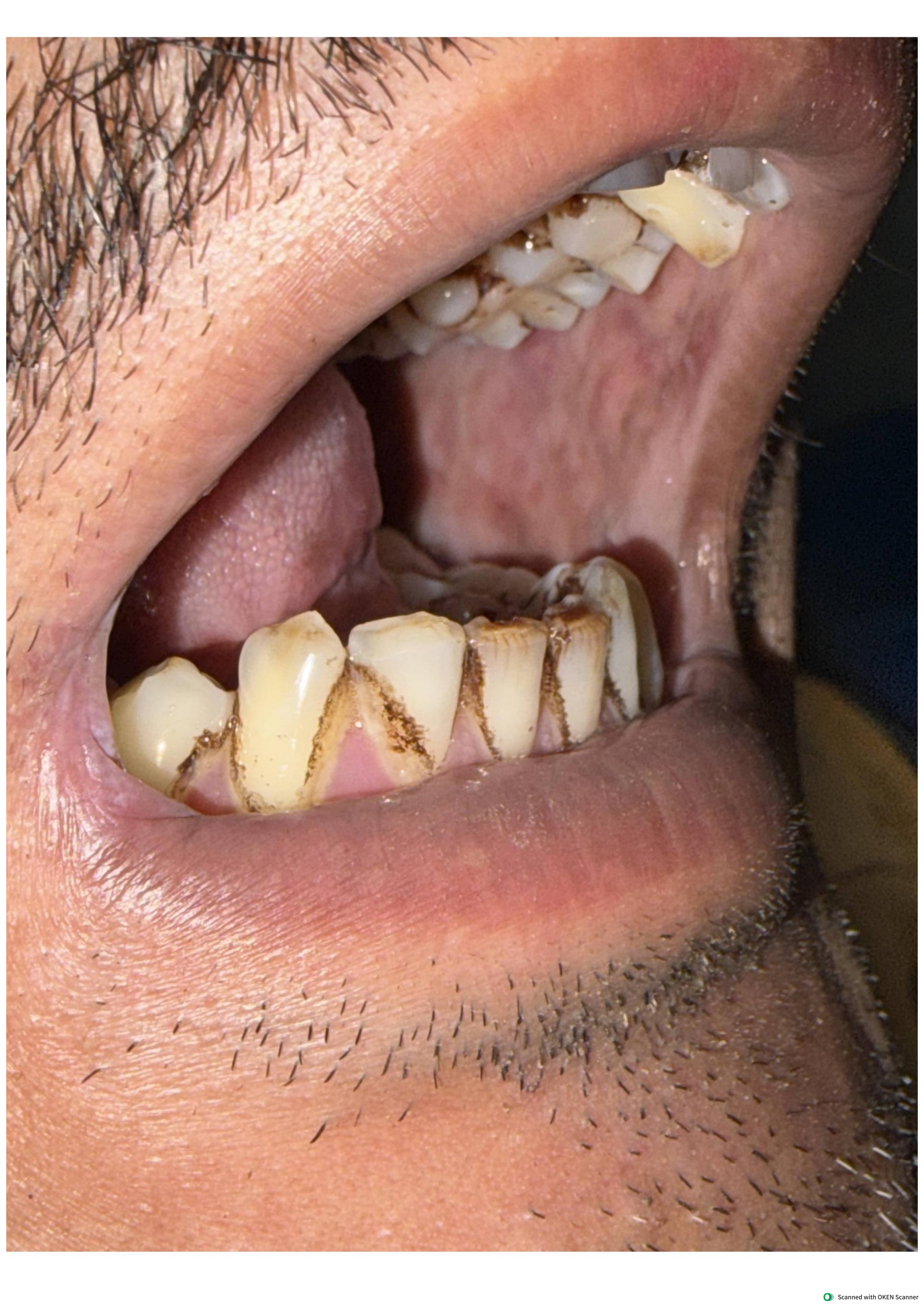

SARJUG DENTAL COLLEGE & HOSPITAL
&
MATA R.DEVI DENTAL HOSPITAL

Laheriasarai, Darbhanga - 846 003

Approved by - Dental Council of India, New Delhi
Recognized by - Govt. of India, Ministry of Health Family Welfare, New Delhi
Permanently Affiliated to - L.N.Mithila University, Darbhanga

Reg. No - 3839

Patient Name - **SUNDAR MUKHIYA**

DATE - 19-05-2026

Address - **NARUAR**

AGE - 40

SEX - M

C/O :- Patient complains of Sorely gum in lower left back teeth region since 10-12 days

M/H:- **NRH**

PHNO -

Allergy	Diabetes	Hypertension	Bleeding Disorder	Pregnancy	Others
---------	----------	--------------	-------------------	-----------	--------

O/E:-

8	7	6	5	4	3	2	1	1	2	3	4	5	6	7	8
8	7	6	5	4	3	2	1	1	2	3	4	5	6	7	8

E	D	C	B	A	A	B	C	D	E
E	D	C	B	A	A	B	C	D	E

O/E - ulceroproliferative lesion in floor of mouth & int.

65%

Reduced mouth opening

Referred to:-

Investigation:-

BP

BT

CT

HB%

Blood Sugar-

FF/PP

Others

Hxtest

X-Ray:-

IOPA

OPG
Digital

Valid for one month only.
Ph. No. - 06272-233775

Timing:- Mon to Fri : 09 AM to 01 PM 02 PM to 4 PM
Sat:- 09 AM to 01 PM, Sunday Closed



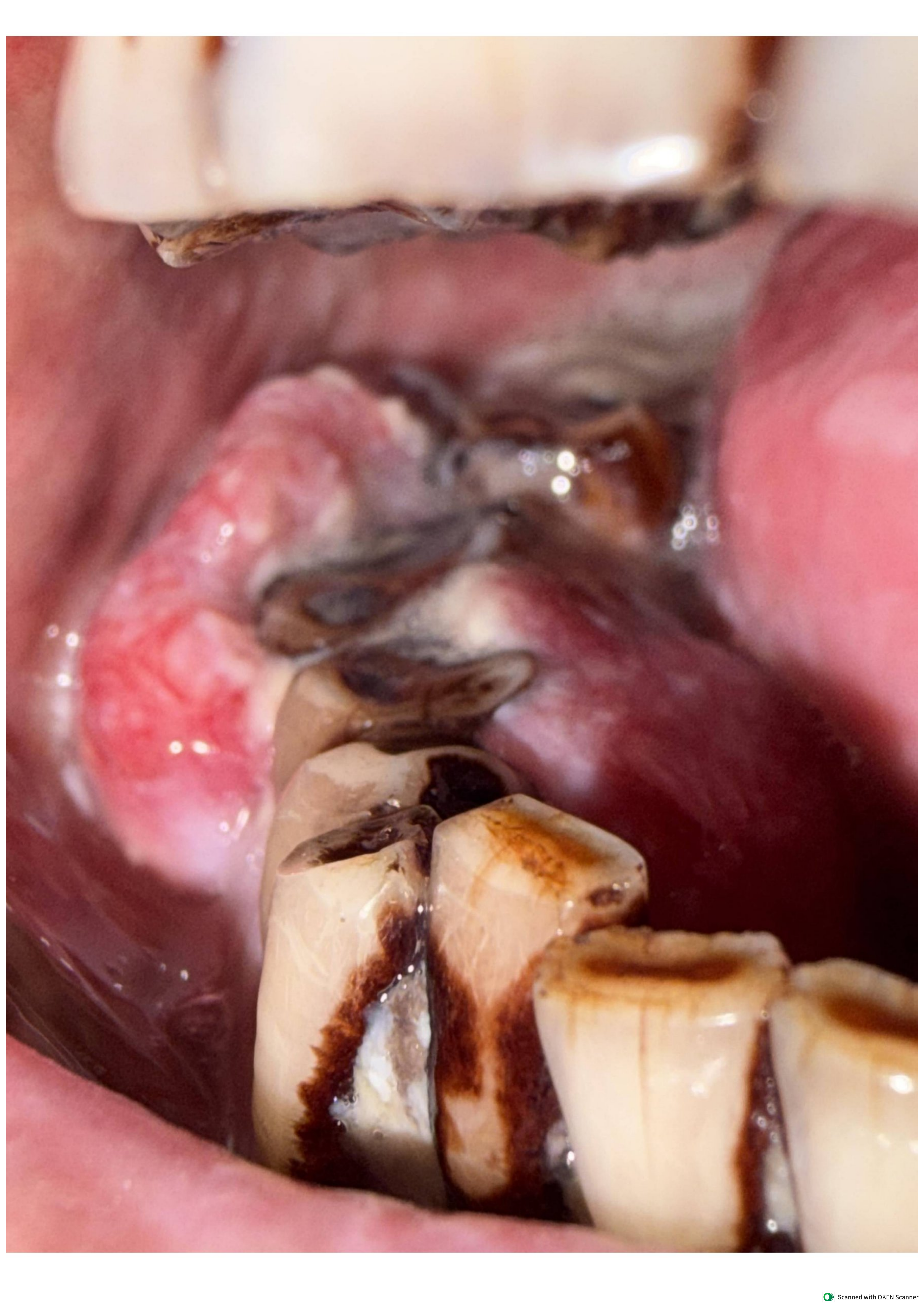

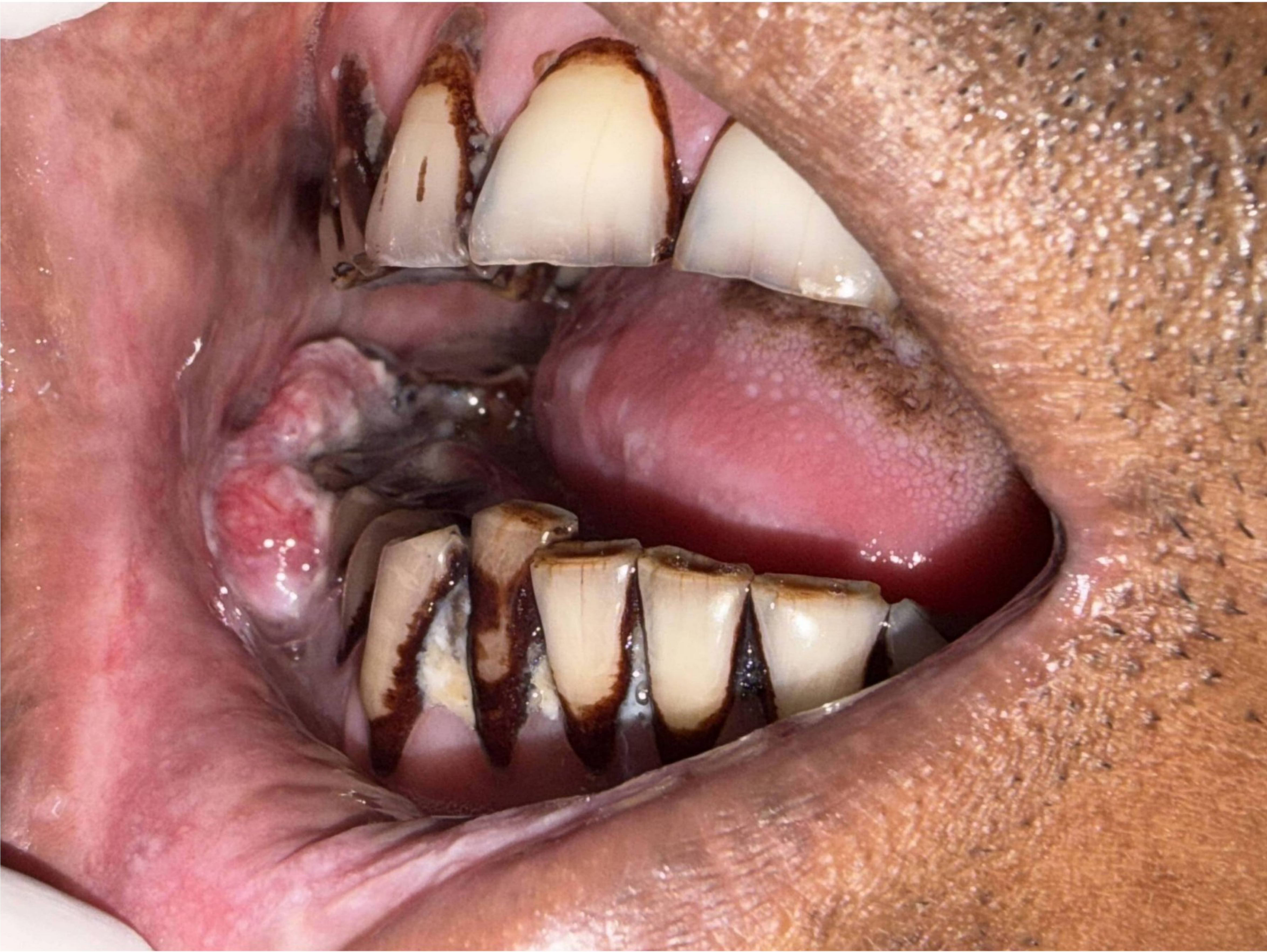

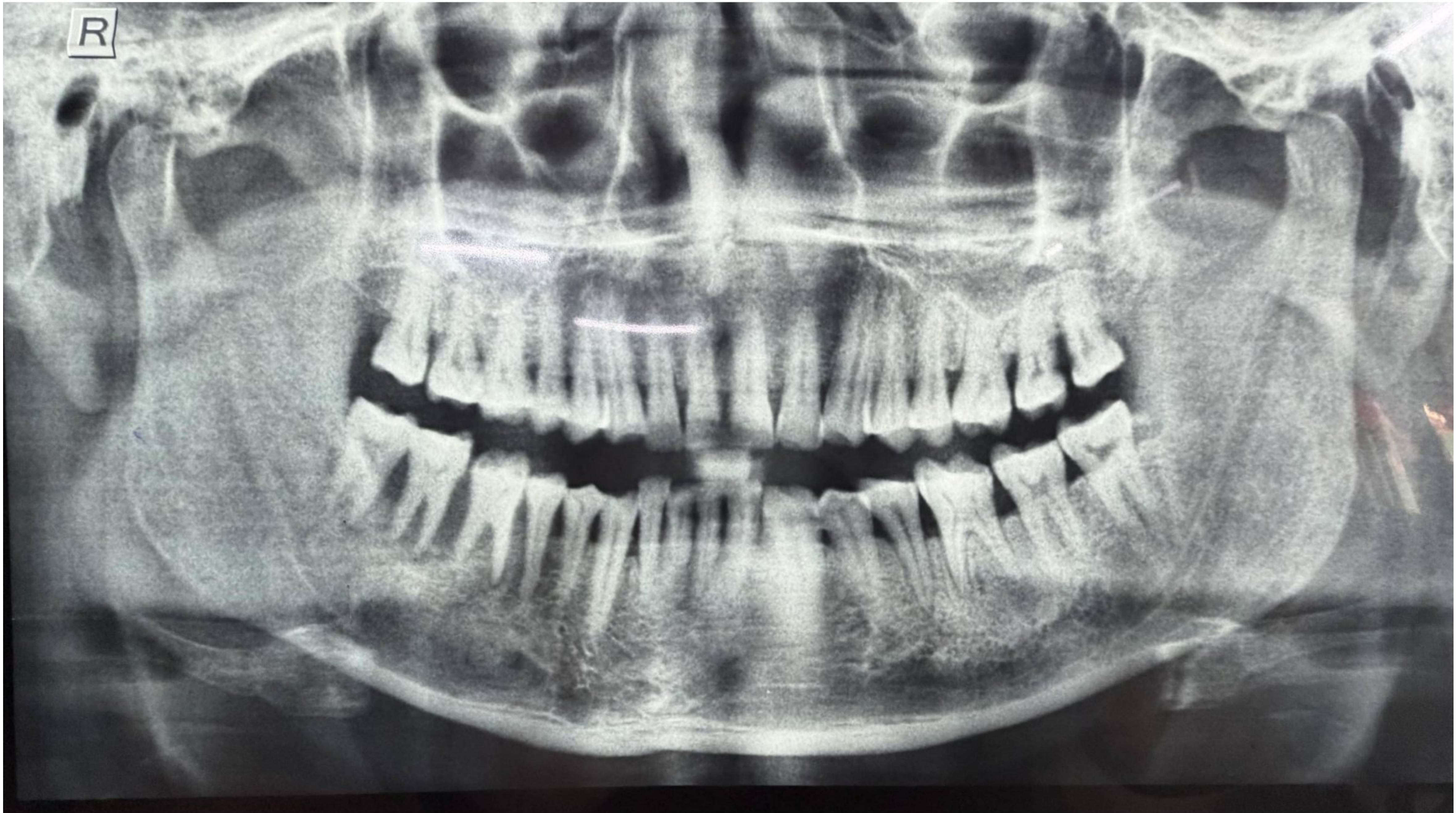

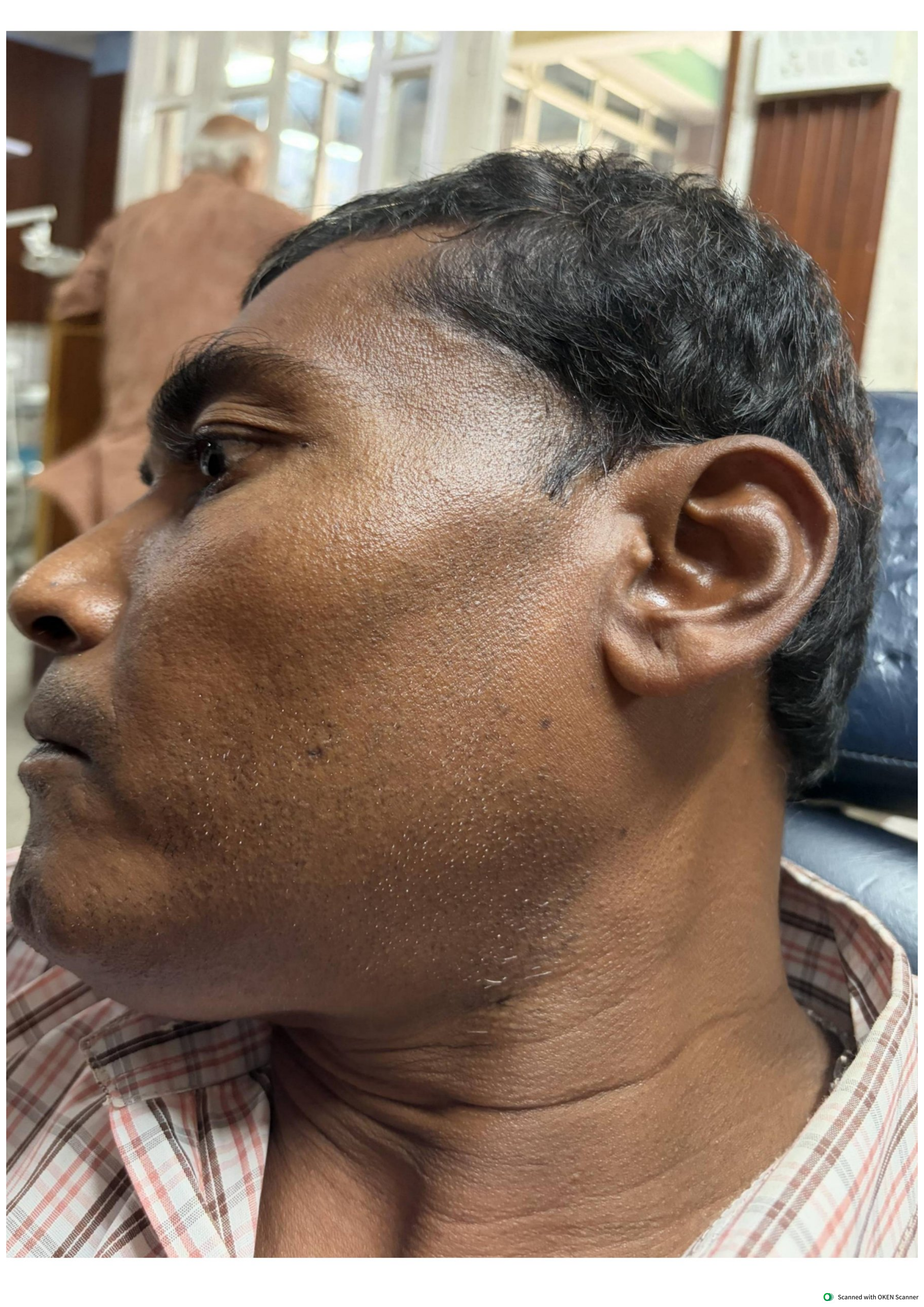

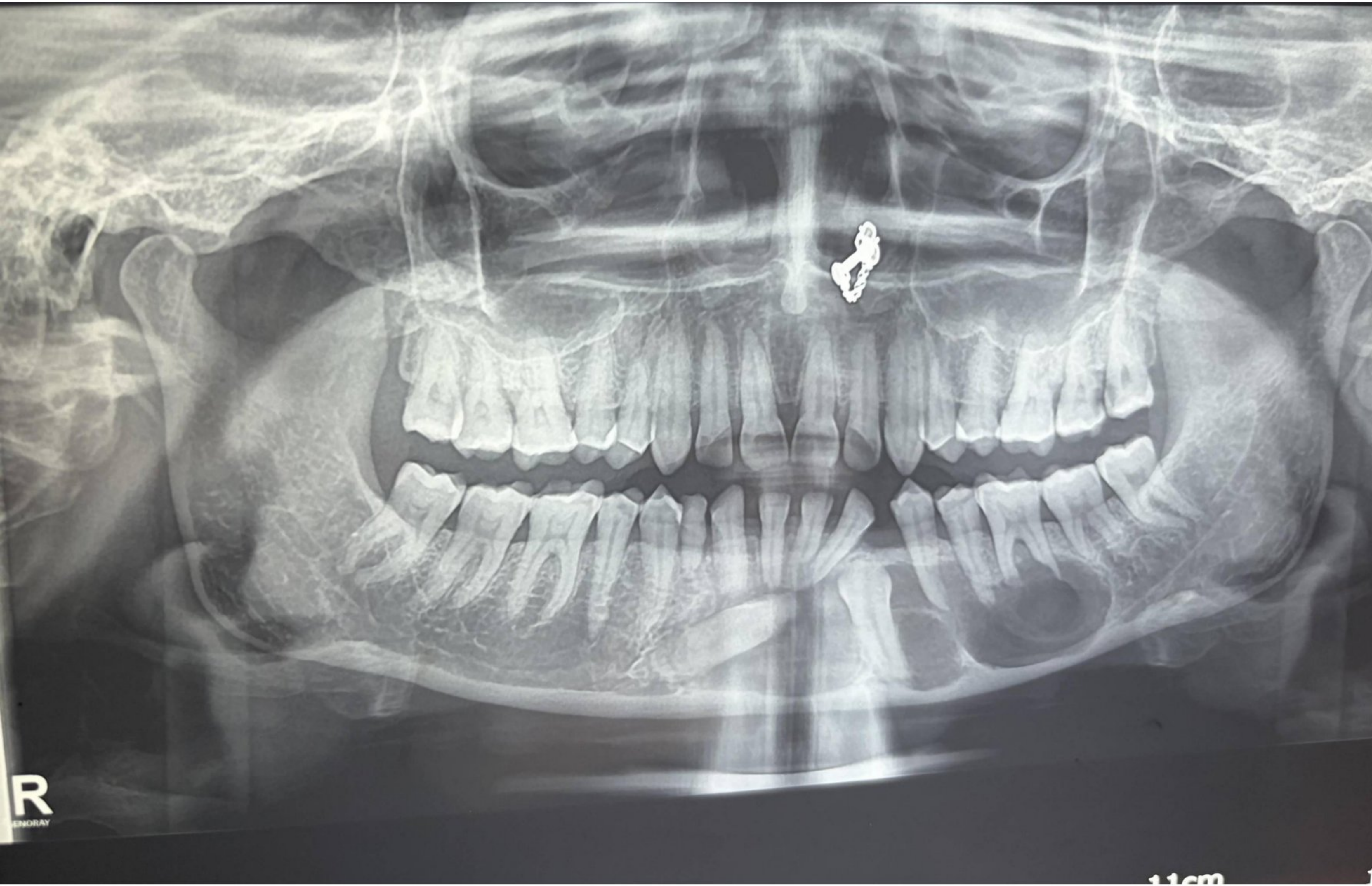

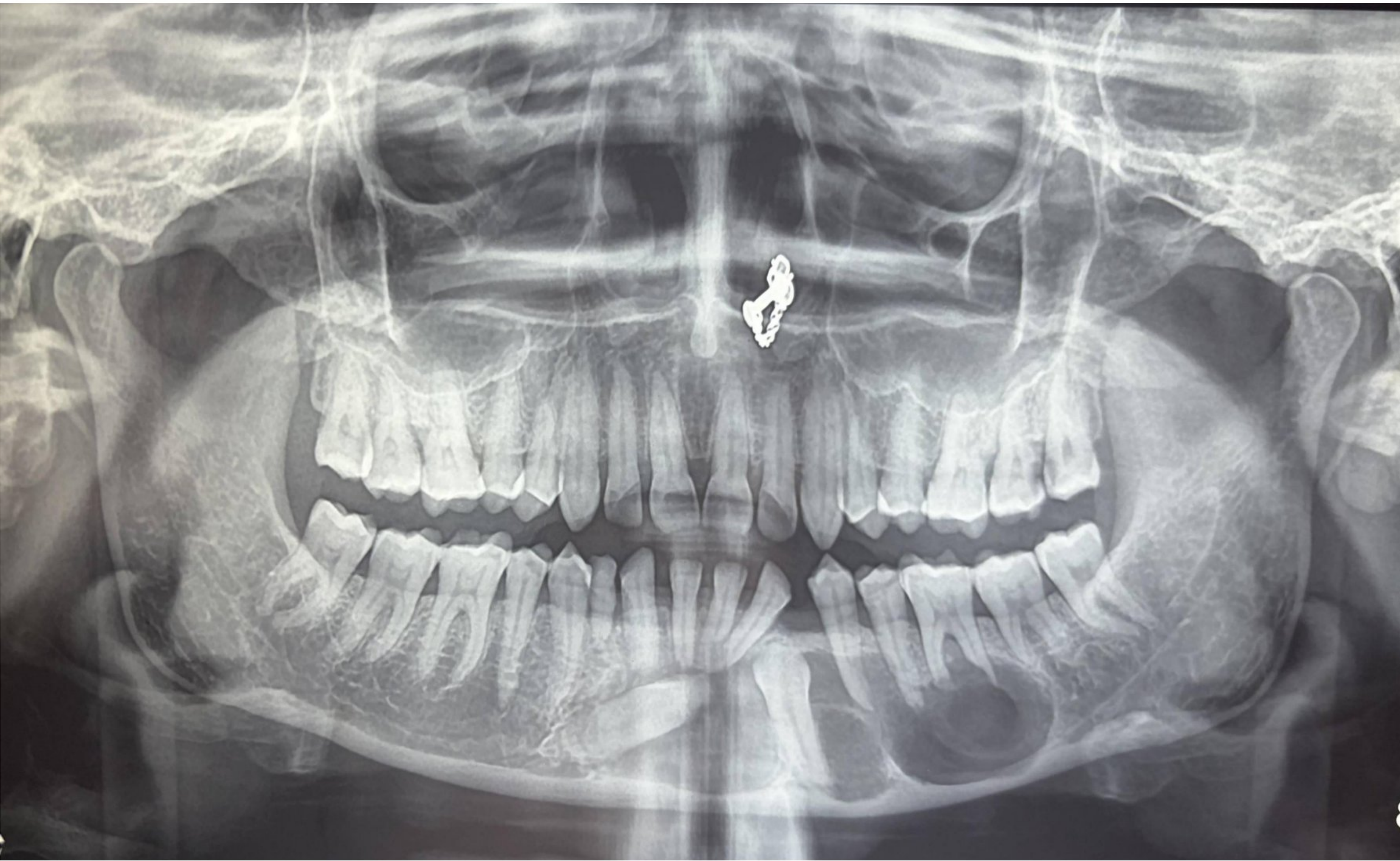

SARJUG DENTAL COLLEGE & HOSPITAL & MATA R.DEVI DENTAL HOSPITAL

Laheriasarai, Darbhanga - 846 003

Approved by - Dental Council of India, New Delhi
Recognized by - Govt. of India, Ministry of Health Family Welfare, New Delhi
Permanently Affiliated to - L.N.Mithila University, Darbhanga

Reg. No - 3343

DATE - 13-05-2026

Patient Name - ANITA YADAV

AGE - 36

SEX - F

Address - MANHORPUR

PHNO -

CO:- Pt. c/o 4 months in lower front teeth region since 4-6 months.
M/H:- H/o T.B treatment 1 year ago. Pt. is now fit for dental procedure according to TM hospital

Allergy	Diabetes	Hypertension	Bleeding Disorder	Pregnancy	Others
---------	----------	--------------	-------------------	-----------	--------

O/E:-

8 7 6 5 4 3 2 1	1 2 3 4 5 6 7 8
-----------------	-----------------

8 7 6 5 4 3 2 1	1 2 3 4 5 6 7 8
-----------------	-----------------

EDCBA	ABCDE
-------	-------

EDCBA	ABCDE
-------	-------

Spacing observed in lower anterior region.
Retained deciduous
Impacted canine 3/3

Referred to ~~Dental~~ Radiology wrt 3/3
Radiology wrt 3/3

Investigation:-

BP

BT

CT

HB%

Blood Sugar

FF/PP

Others

X-Ray:-

IOPA

OPG

Digital

Pt. referred to Oral Surgery,

9/10th Cybe beam extended for

4-1/1-2

For onelux

13/12

Valid for one month only.

Ph.No. - 06272-233775

Timing:- Mon to Fri : 09 AM to 01 PM 02 PM to 4 PM

Sat:- 09 AM to 01 PM,

Sunday Closed

MATA R.DEVI DENTAL HOSPITAL

Laheriasarai, Darbhanga - 846 003

Approved by - Dental Council of India, New Delhi
 Reconized by - Govt. of India, Ministry of Health Family Welfare, New Delhi
 Permanentely Affiliated to - L.N.Mithila University, Darbhanga

DATE - 18-05-2026

Reg. No - 3796

Patient Name - Dipendra Kumar Mishra

AGE - 50 SEX - M

Address - Patna

PHNO -

C/O :- Patient Complains pain in the tongue since 1 week

M/H:- NRH

Allergy	Diabetes	Hypertension	Bleeding Disorder	Pregnancy	Others
---------	----------	--------------	-------------------	-----------	--------

O/E:-

8 7 6 5 4 3 2 1	1 2 3 4 5 6 7 8
8 7 6 5 4 3 2 1	1 2 3 4 5 6 7 8

EDCBA	ABCDE
EDCBA	ABCDE

Aphthous ulcer on (RT)
 lateral surface of tongue.

Referred to:-

Investigation:-

BP
 BT
 CT
 HB%
 Blood Sugar- (R)
 FF/PP
 Others
 HIV test
 X-Ray:-
 IOPA
 OPG

Rx ① Residin-M forte gel
 Apply twice daily
 ② Rebagen 100 mg
 Twice daily x one month
 Hui

Valid for one month only.
 Ph.No. - 06272-233775

Timing:- Mon to Fri : 09 AM to 01 PM 02 PM to 4 PM
 Sat:- 09 AM to 01 PM, Sunday Closed







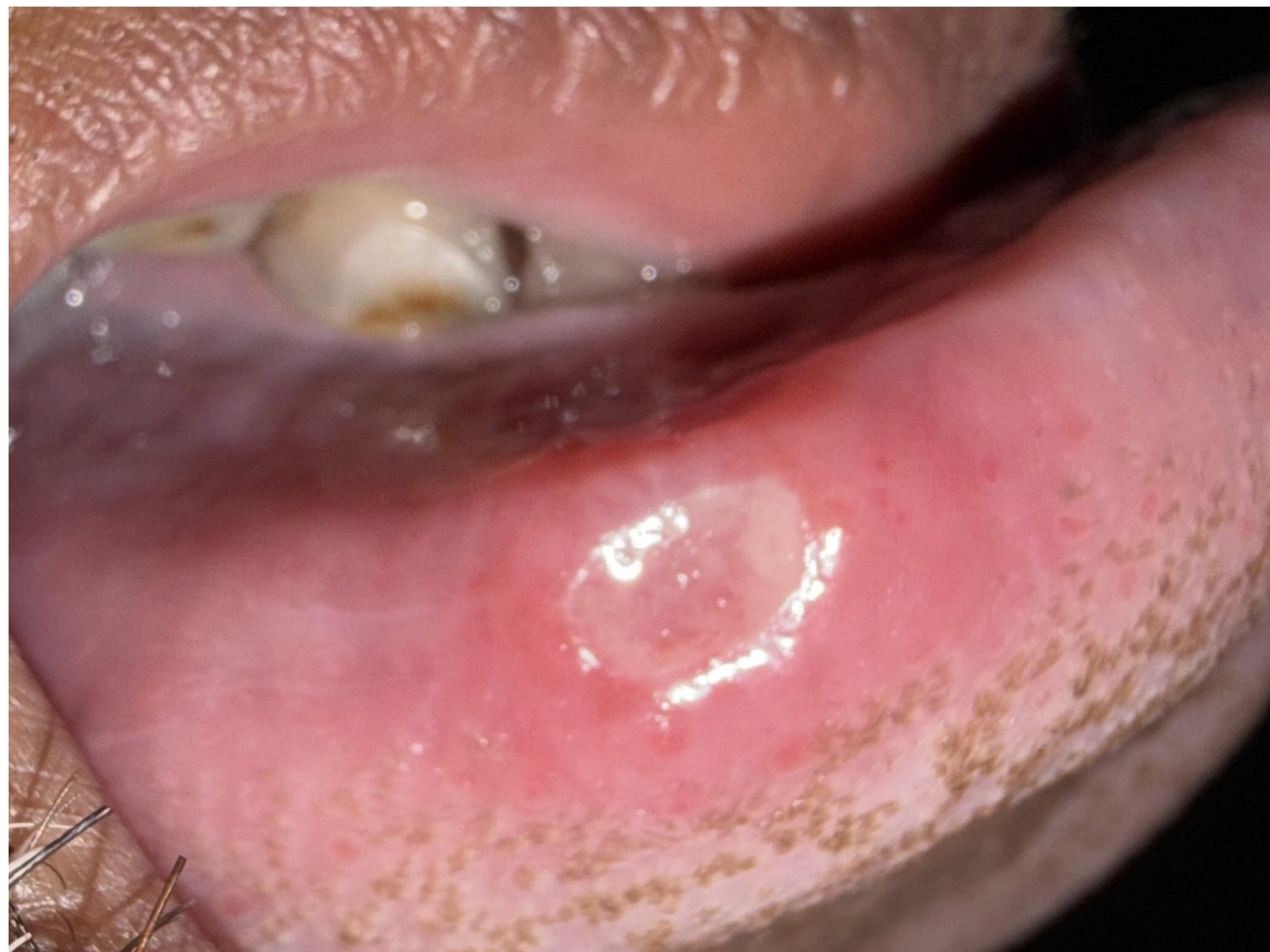

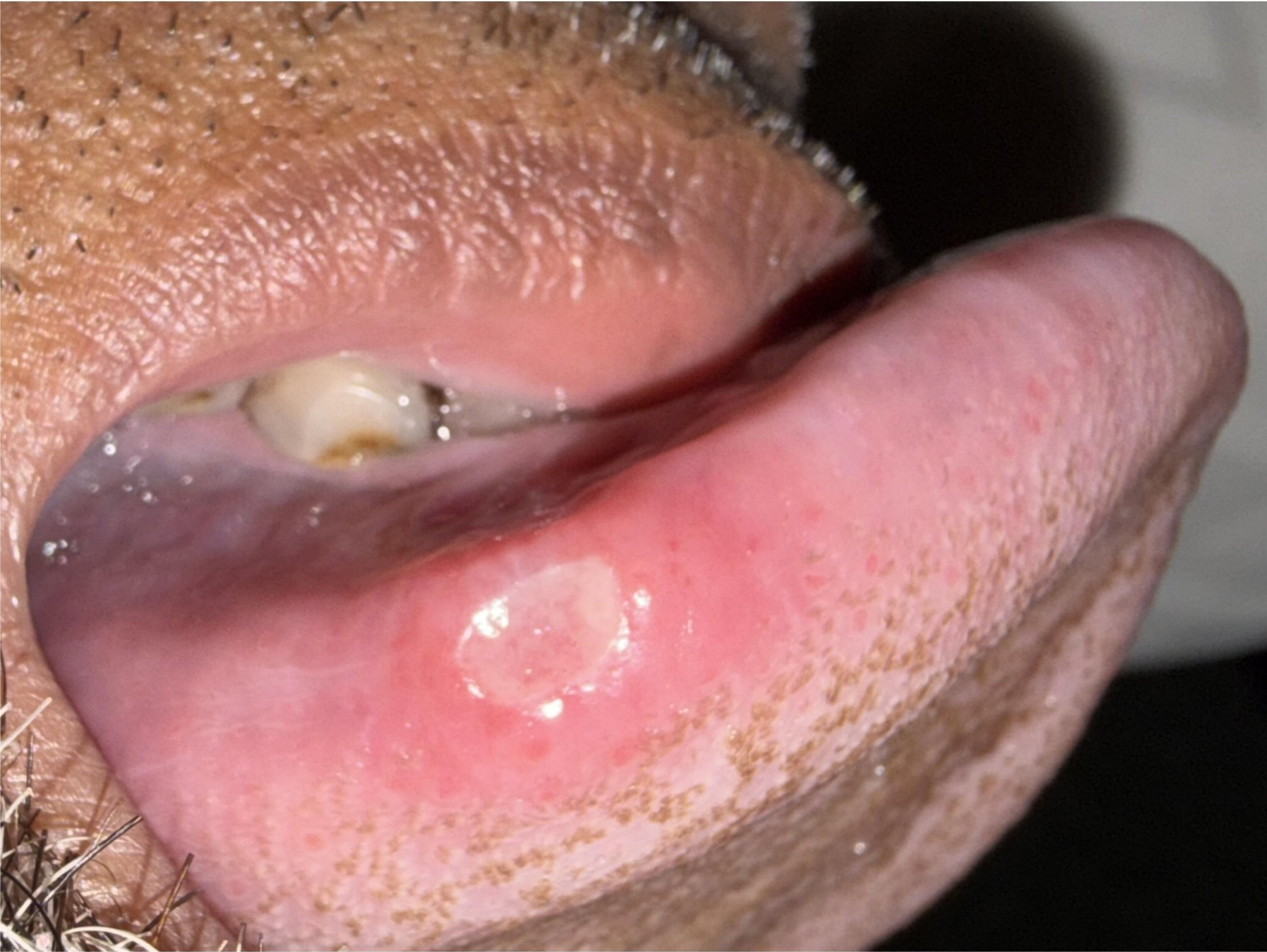

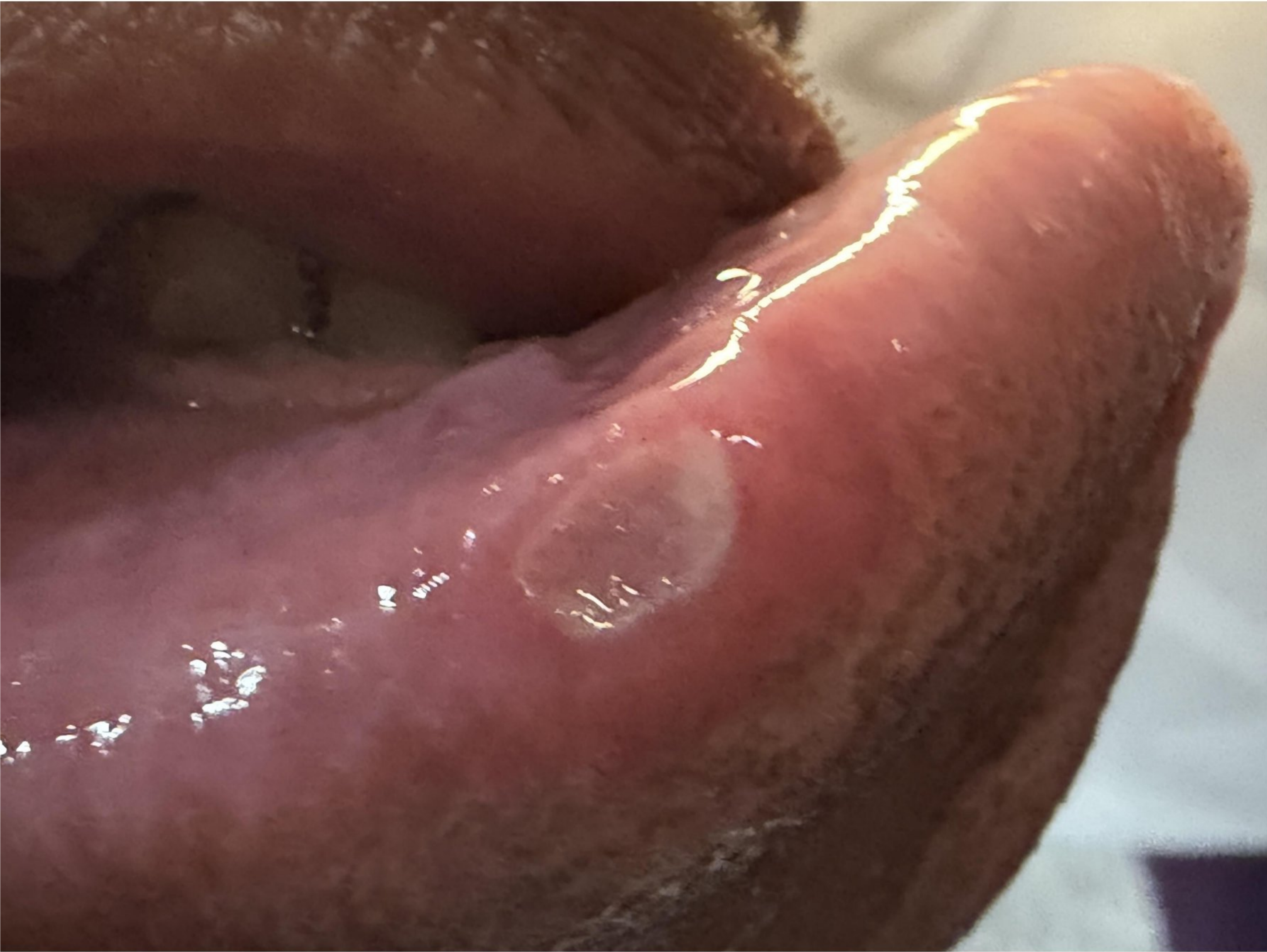

SARJUG DENTAL COLLEGE & MATA R. DEVI DENTAL HOSPITAL

Laheriasarai, DARBHANGA-846003



Approved by Dental Council of India, New Delhi

Recognised by- Govt. of India, Ministry of Health & Family Welfare, New Delhi

Permanently affiliated to- L.N. Mithila University (Darbhanga)

(सेवा ही धर्म)

Reg. No. - 3624

Patient Name - Ganga Kumari

Address - Darbhanga

C/O :- Patient complains of pain in upper right and left back teeth region since 1 week

M/H :- lactating mother

DATE - 16/05/26

AGE - 21 SEX - F

PH. No. -

Allergy	Diabetes	Heart/Bleeding Disorder	Pregnancy	Fracture	Non-Vital	Edentulous.
---------	----------	-------------------------	-----------	----------	-----------	-------------

Gingival Recession	Impacted	Carious Exposed	Malocclusion	Gingivitis	Root Stamp
--------------------	----------	-----------------	--------------	------------	------------

O/E :-

87634321 | 12345678

87654321 | 12345678

EDCBA | ABCDE

EDCBA | ABCDE

OE :- Dental caries I.O. + 6 / 6

:-> Mucocle at lower lip.

:- stain grade II

:- calculus grade II

Referred to :-

Investigation :-

~~BT~~

~~CT~~

~~HB%~~

~~Blood Sugar-~~

~~HIV-test~~

FF/PP

Others

X-Ray :-

TOPA

OPG

Timing :- Mon to Fri : 09 AM to 01 PM, 02 PM to 04 PM
Saturday : 09 AM to 02 PM Sunday Closed









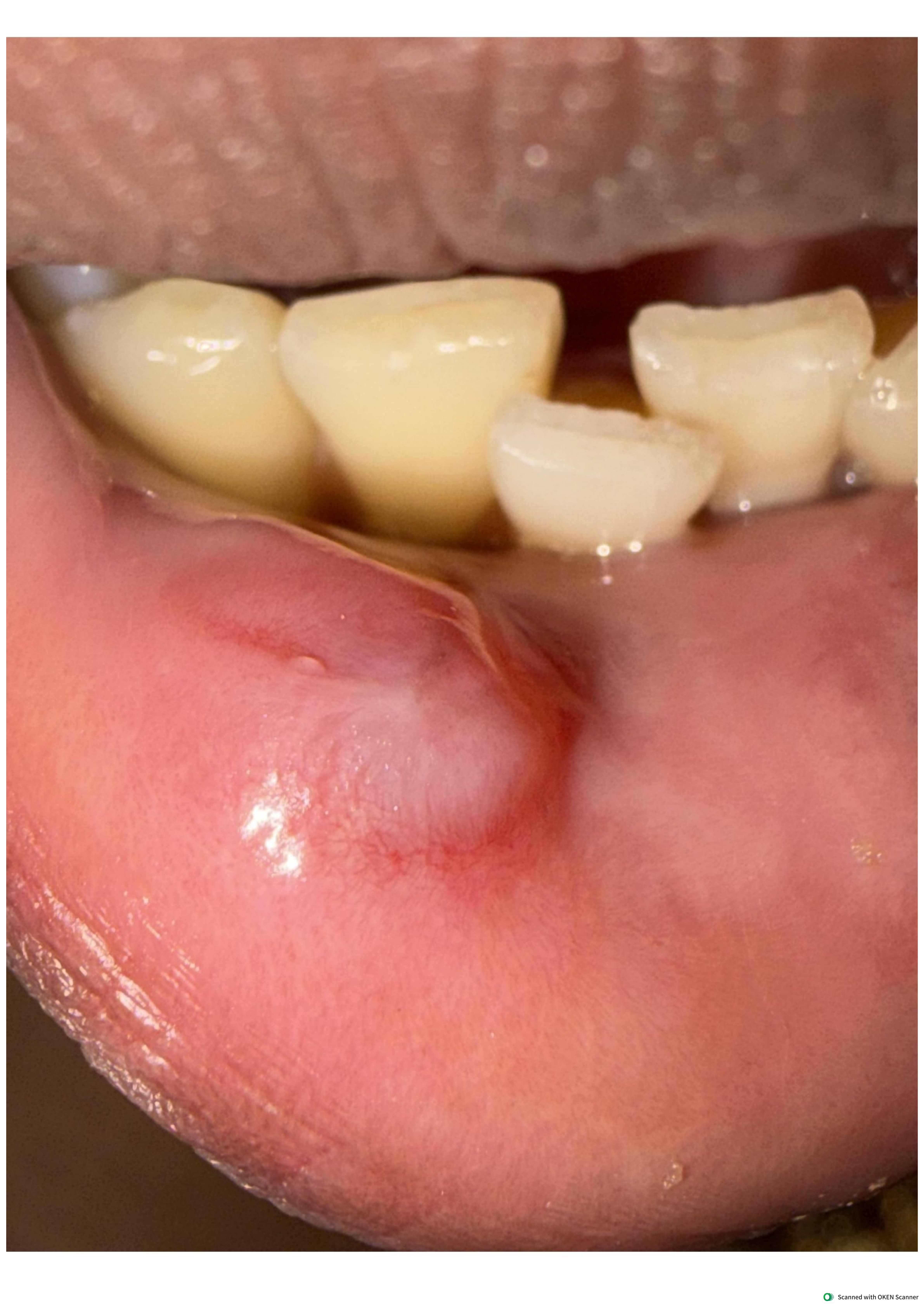

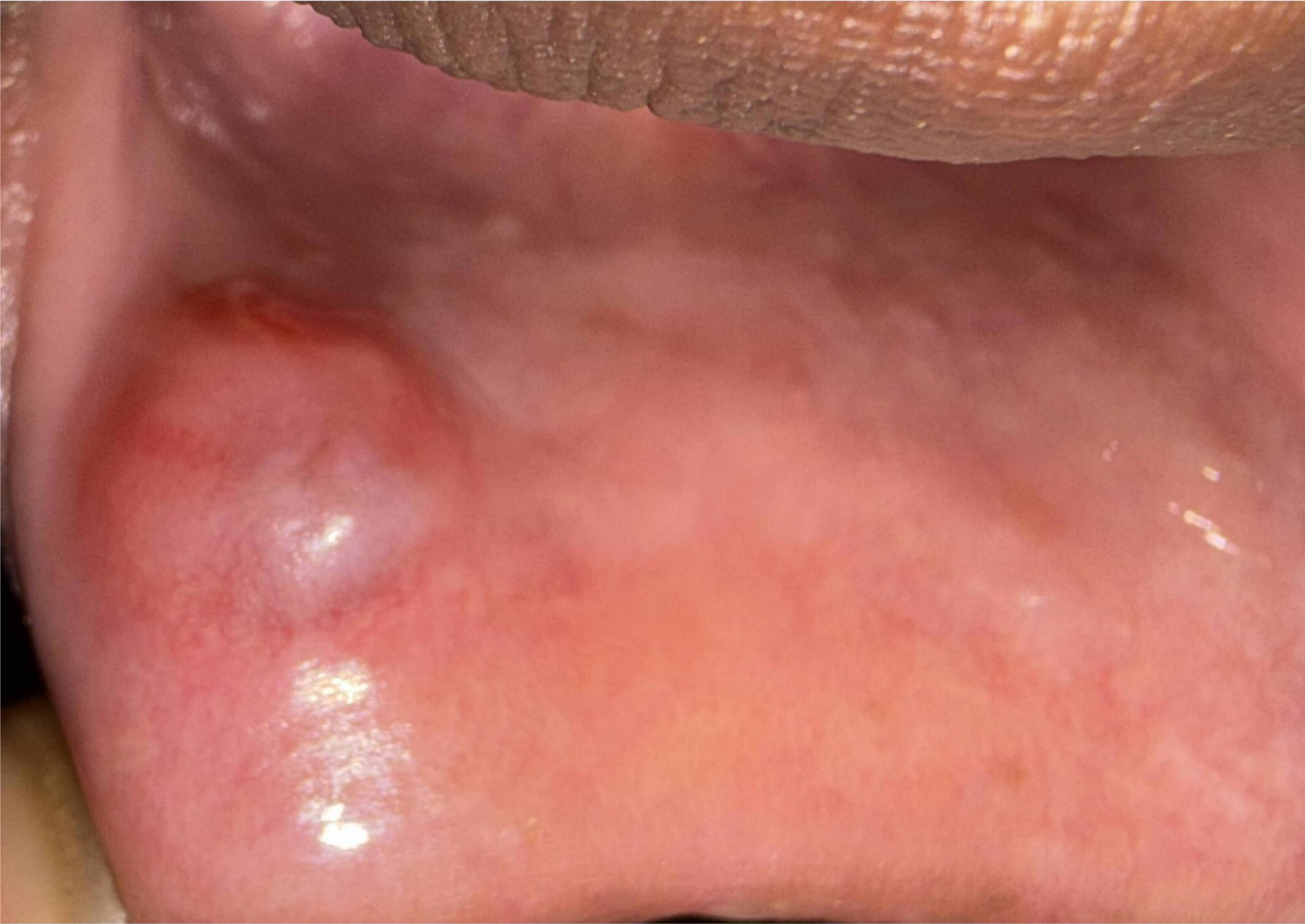

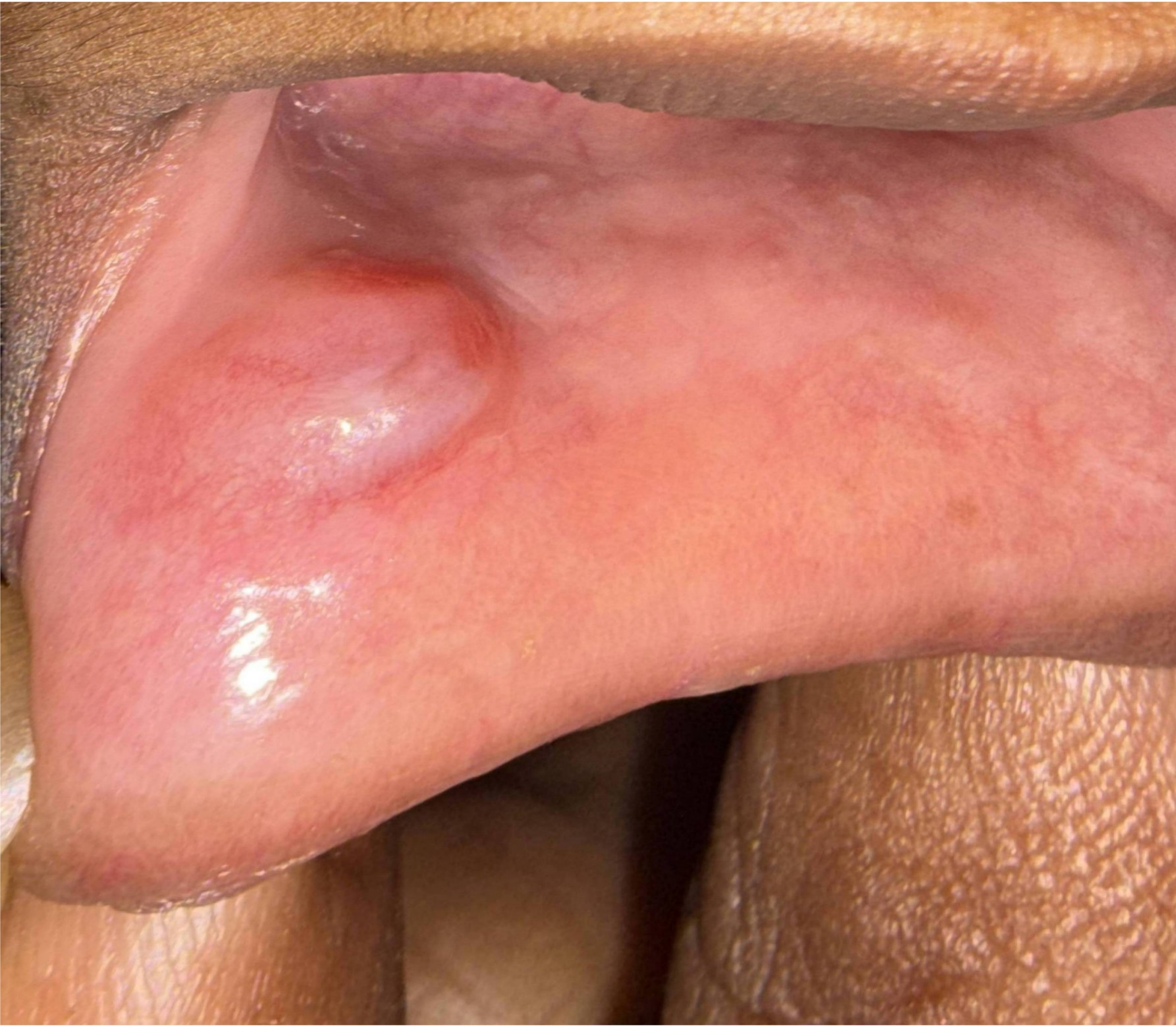

SARJUG DENTAL COLLEGE & HOSPITAL & MATA R.DEVI DENTAL HOSPITAL

Laheriasarai, Darbhanga - 846 003

Approved by - Dental Council of India, New Delhi
Recognized by - Govt. of India, Ministry of Health Family Welfare, New Delhi
Permanently Affiliated to - L.N.Mithila University, Darbhanga

DATE - 25-05-2026

Reg. No - 4319

AGE - 52 SEX - M

Patient Name - KAILASH MAHTO

Address - DARBHANGA

C/O :- *PT complain of pain in upper & lower left back tooth region since 1 hr*

M/H:- *NRM*

Allergy	Diabetes	Hypertension	Bleeding Disorder	Pregnancy	Others
---------	----------	--------------	-------------------	-----------	--------

O/E:-

8 7 6 5 4 3 2 1	1 2 3 4 5 6 7 8
8 7 6 5 4 3 2 1	1 2 3 4 5 6 7 8

EDCBA	ABCDE
EDCBA	ABCDE

O/E - Dental caries i.r.t $\frac{5}{5}$ TOP
- Generalised recession present.
- Grade II mobility i.r.t $\frac{123}{123}$
- Tobacco pouch keratinise on lower left cheek region i.r.t $\frac{123456}{123456}$

Referred to:-

Investigation:-

BP ☒
BT ☒
CT ☒
HB% ☒
Blood Sugar- ☒
FF/PP ☒
Others ☒
MI ☒

X-Ray:-
IOPA

$\frac{56}{56}$
OPG

- Missing teeth i.r.t $\frac{871}{76}$
- Stain grade III
- Calculus grade III













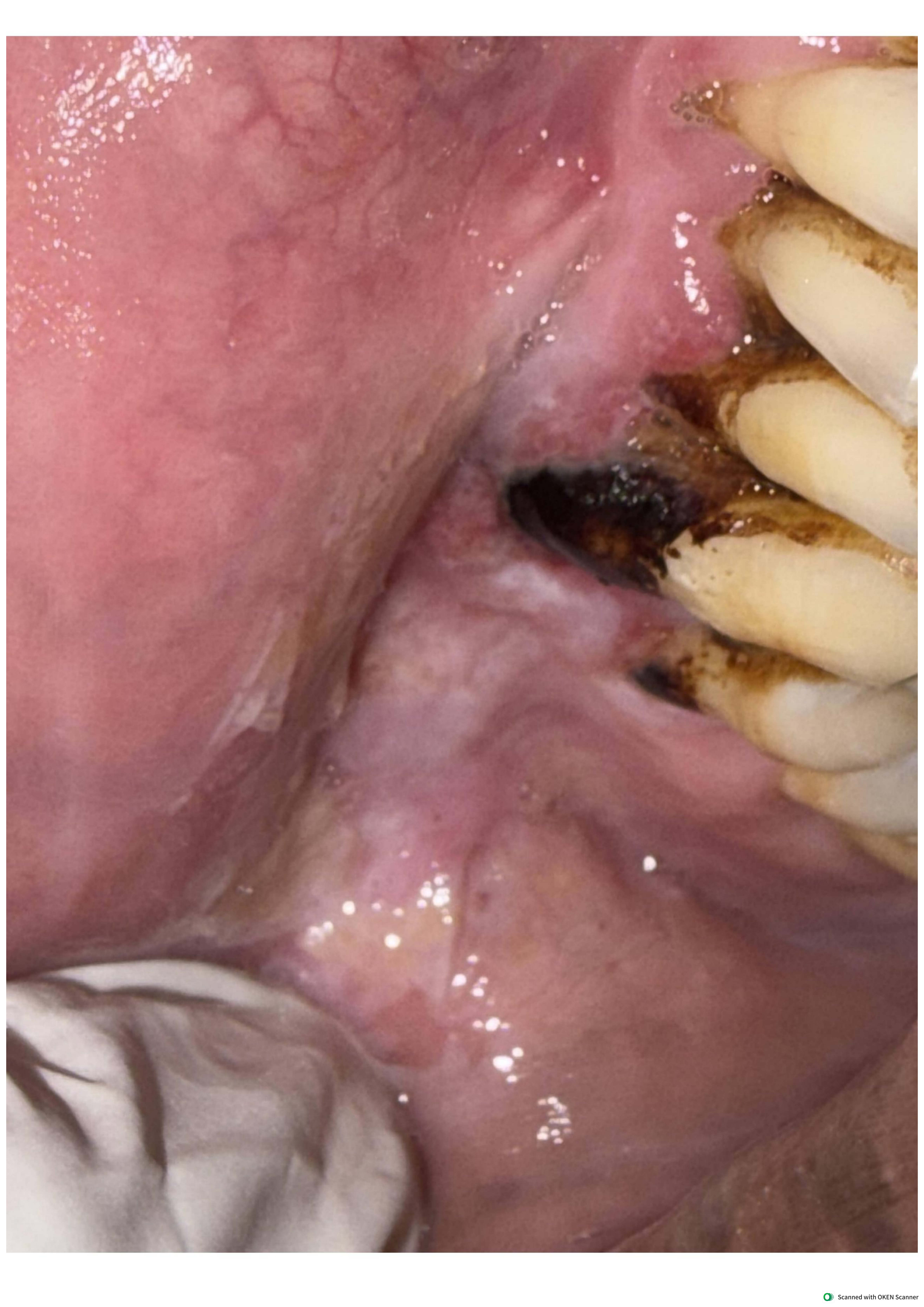

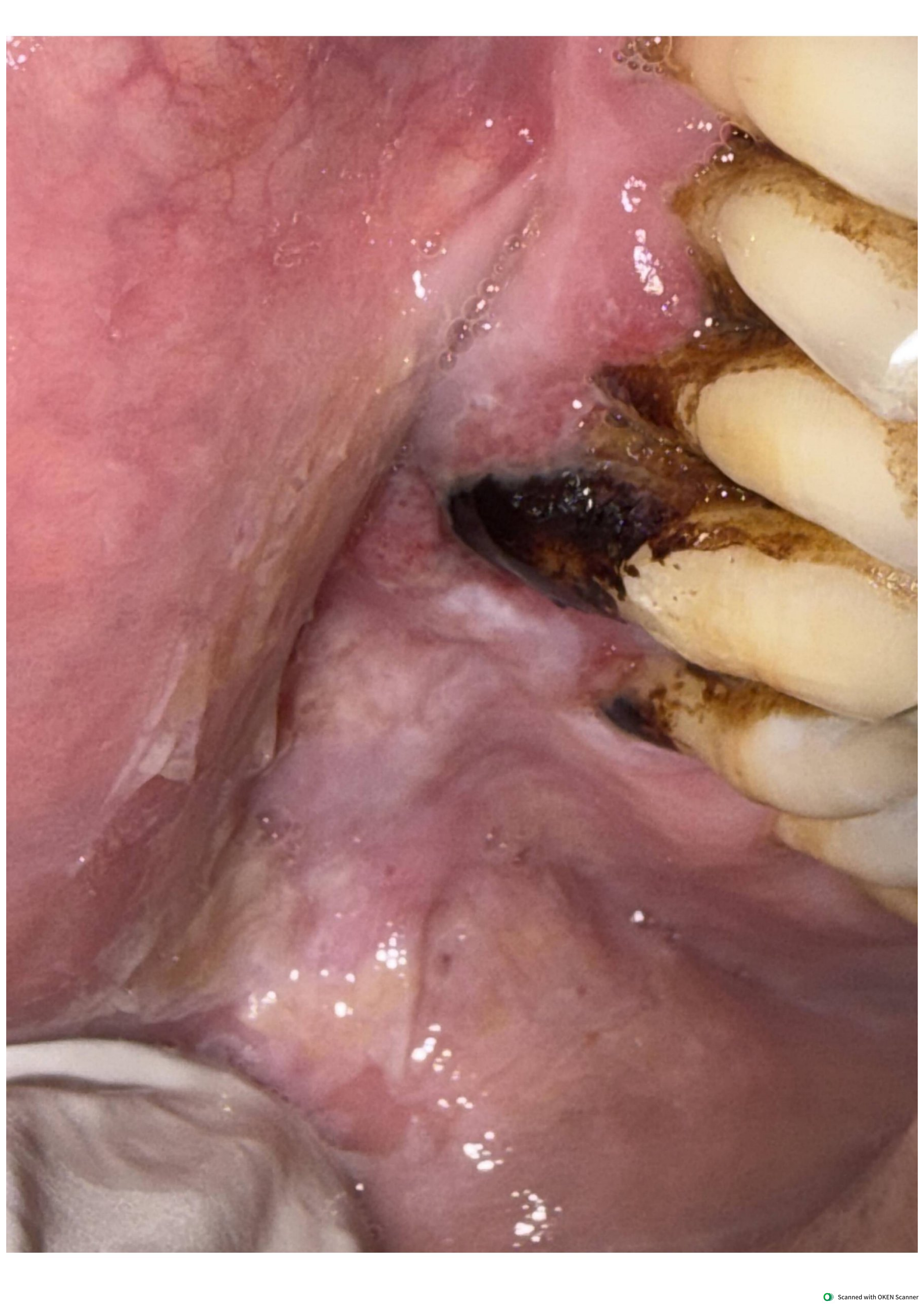

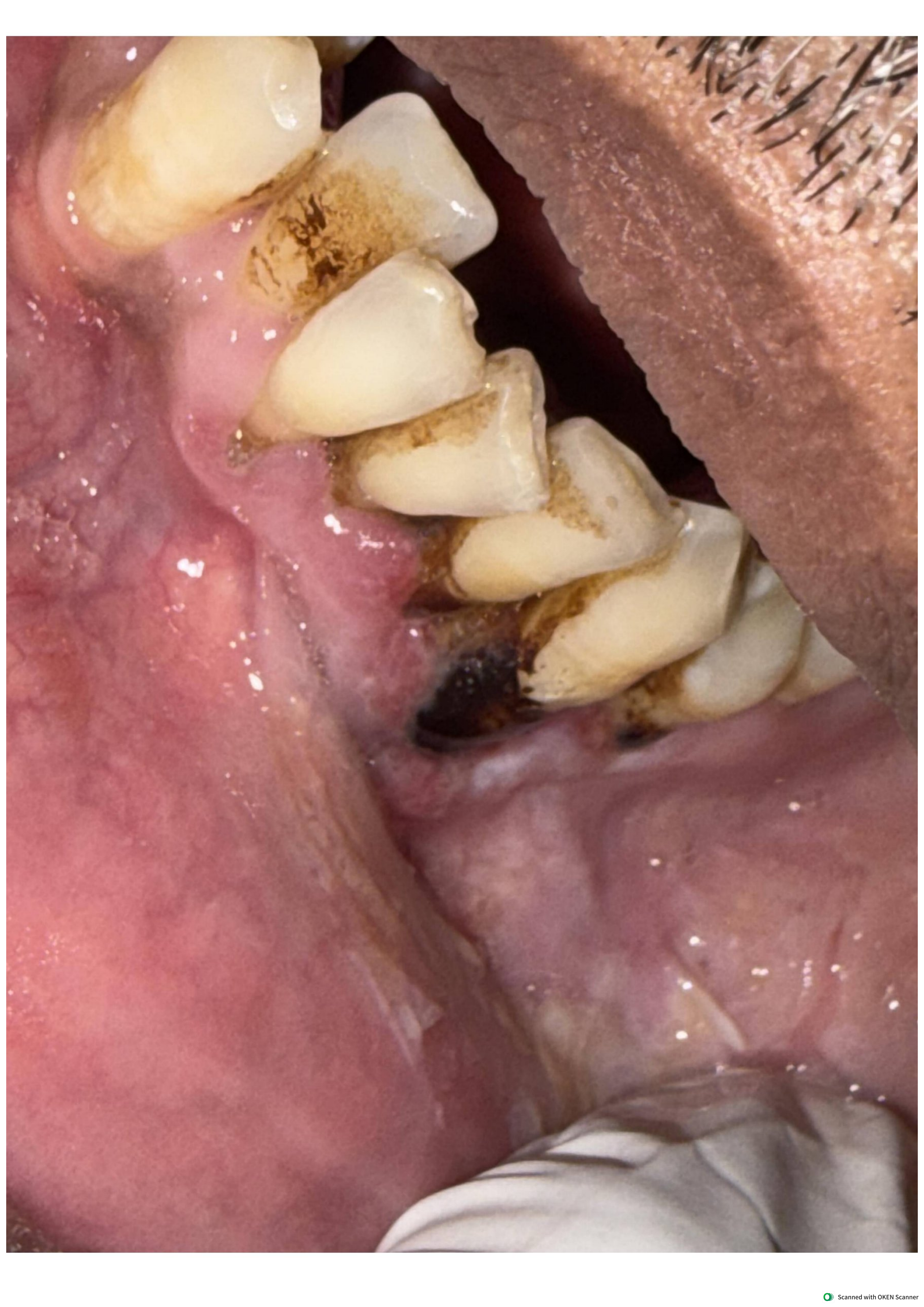

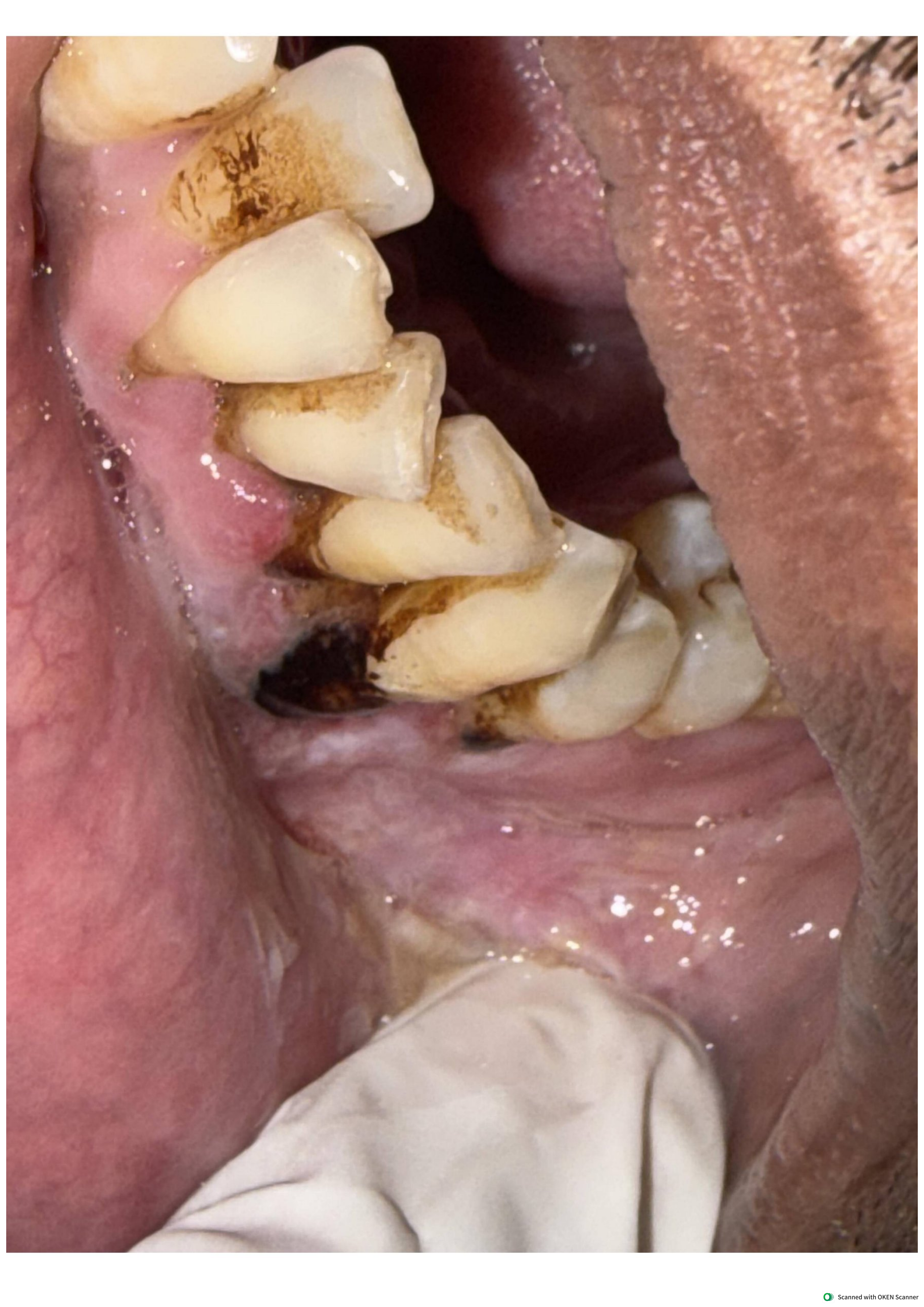

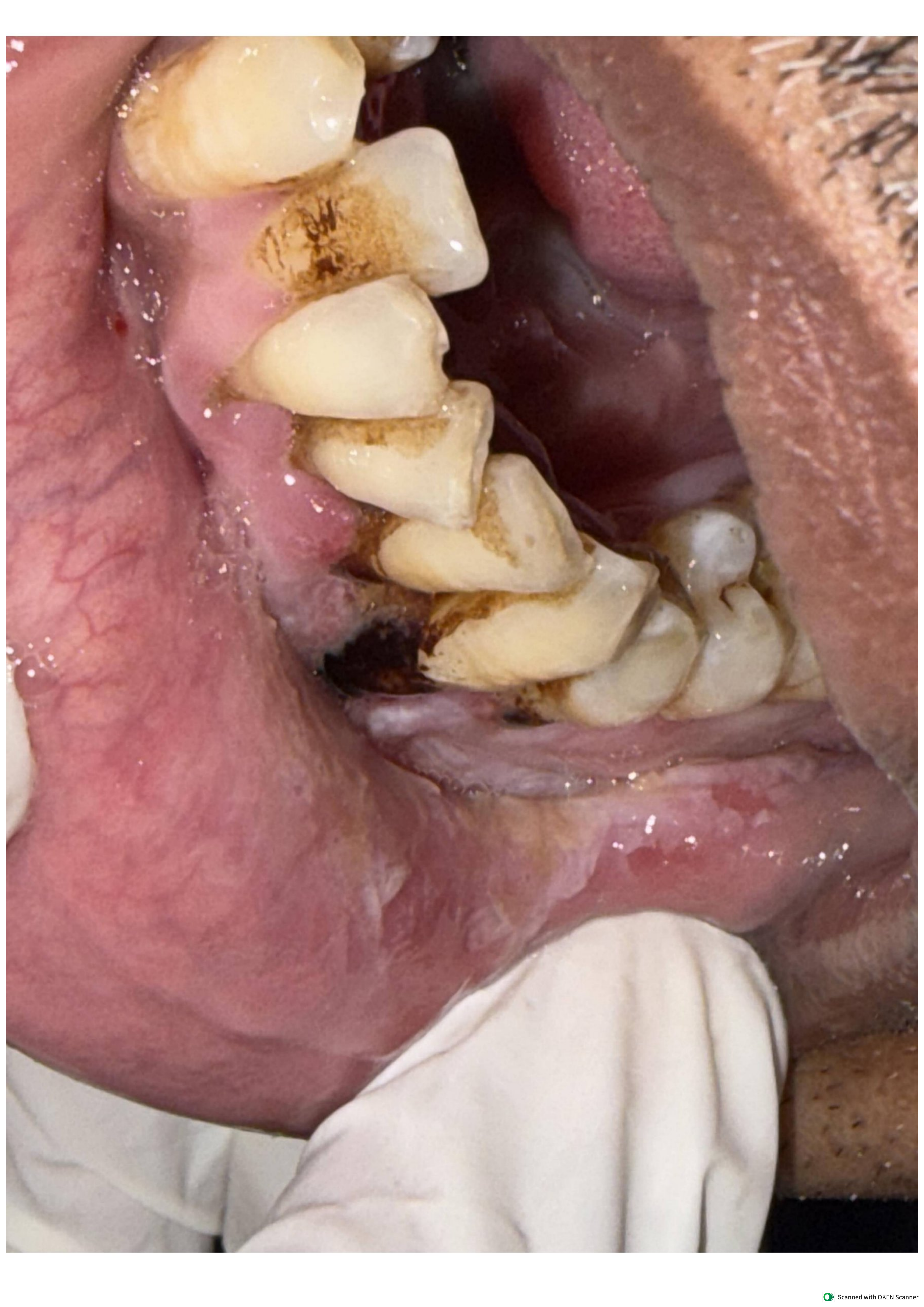

SARJUG DENTAL COLLEGE & HOSPITAL

&

MATA R.DEVI DENTAL HOSPITAL

Laheriasarai, Darbhanga - 846 003

Approved by - Dental Council of India, New Delhi

Recognized by - Govt. of India, Ministry of Health Family Welfare, New Delhi

Permanently Affiliated to - L.N.Mithila University, Darbhanga

Reg. No - 3241

DATE - 12-05-2026

Patient Name - MD.ANITULLA

AGE - 13

SEX - M

Address - PHULPARAS

PHNO -

C/O:- Patient complains of swelling in upper left tooth region since 2 month.

M/H:- NRH

Allergy	Diabetes	Hypertension	Bleeding Disorder	Pregnancy	Others
---------	----------	--------------	-------------------	-----------	--------

O/E:-

8 7 6 5 4 3 2 1	1 2 3 4 5 6 7 8
8 7 6 5 4 3 2 1	1 2 3 4 5 6 7 8

EDCBA	ABCDE
EDCBA	ABCDE

O/E - Extraoral swelling

Stain grade I

Calculus grade I

+3 Labially erupting

Referred to:-

MD's Adenomatoid Odontogenic Tumour.

Investigation:-

BP

BT

CT

HB%

Blood Sugar-

FF/PP

Others

X-Ray:-

IOPA

OPG

MD Ameloblastoma

C/O:- Swelling & occasional pain in relation upper left anterior region for last 2-3 months & H/O:- Trauma 2-3 months and swelling appeared.

O/E:- firm swelling noted in relation 11234 extending & swelling maxilla - infra-orbital margin & expanding labial buccal plate. Cariously involved 12 & 13. Mevel tilting of 123. Top-ye. Mobility - ye. No - Parasthesia

OPs suggest:-

Int 112345 well defined radiolucant cystic lesion & Carious involved & out remphic 12 embedded 13. Lesion extending supra-orbital margin & nasal bridge on upper

P/O:- AOT, Dentogenic cyst, Periapical cyst or. Residual cyst !!

Valid for one month only.
Ph.No. - 06272-233775

Timing:- Mon to Fri : 09 AM to 01 PM 02 PM to 4 PM
Sat:- 09 AM to 01 PM, Sunday Closed













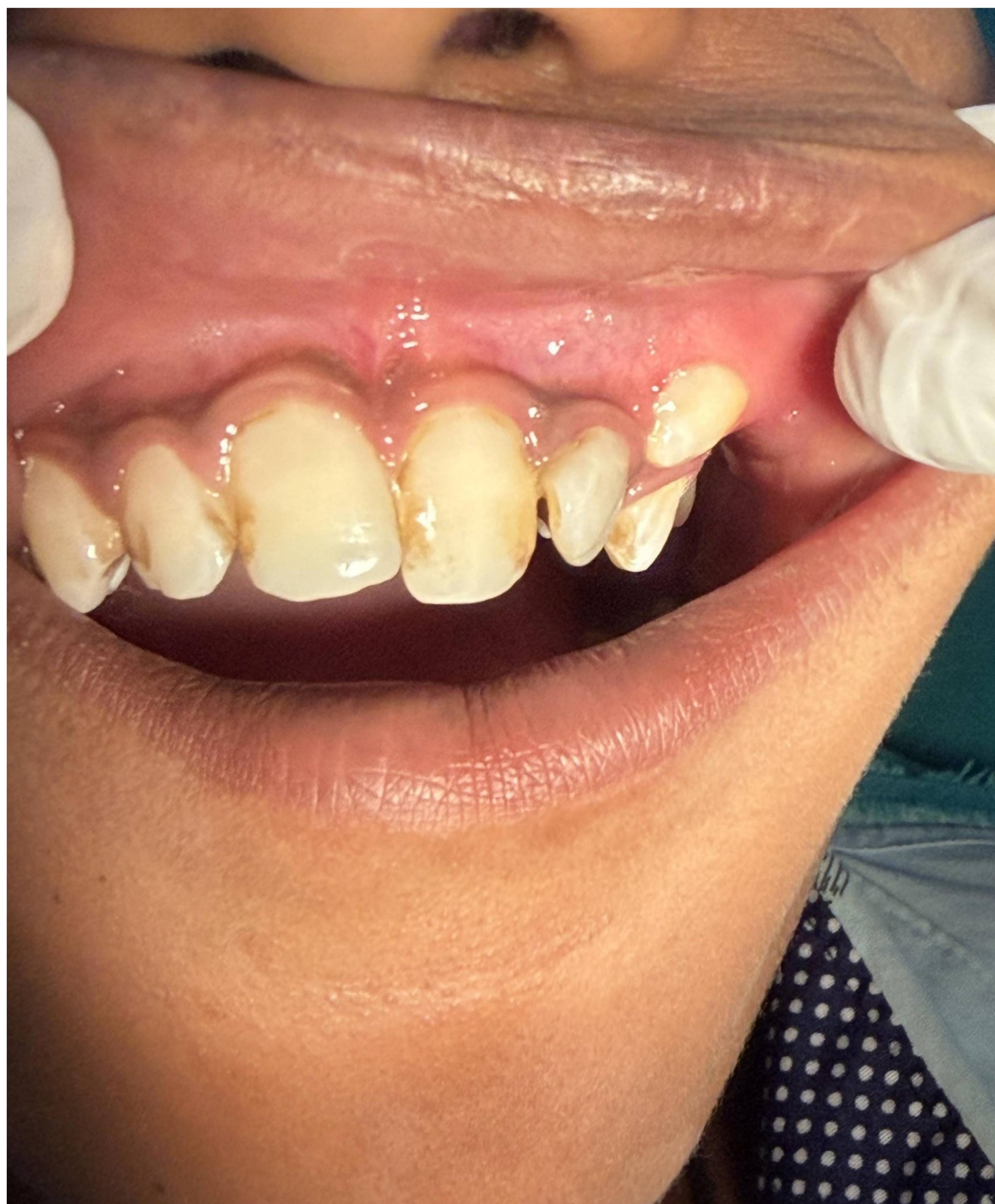

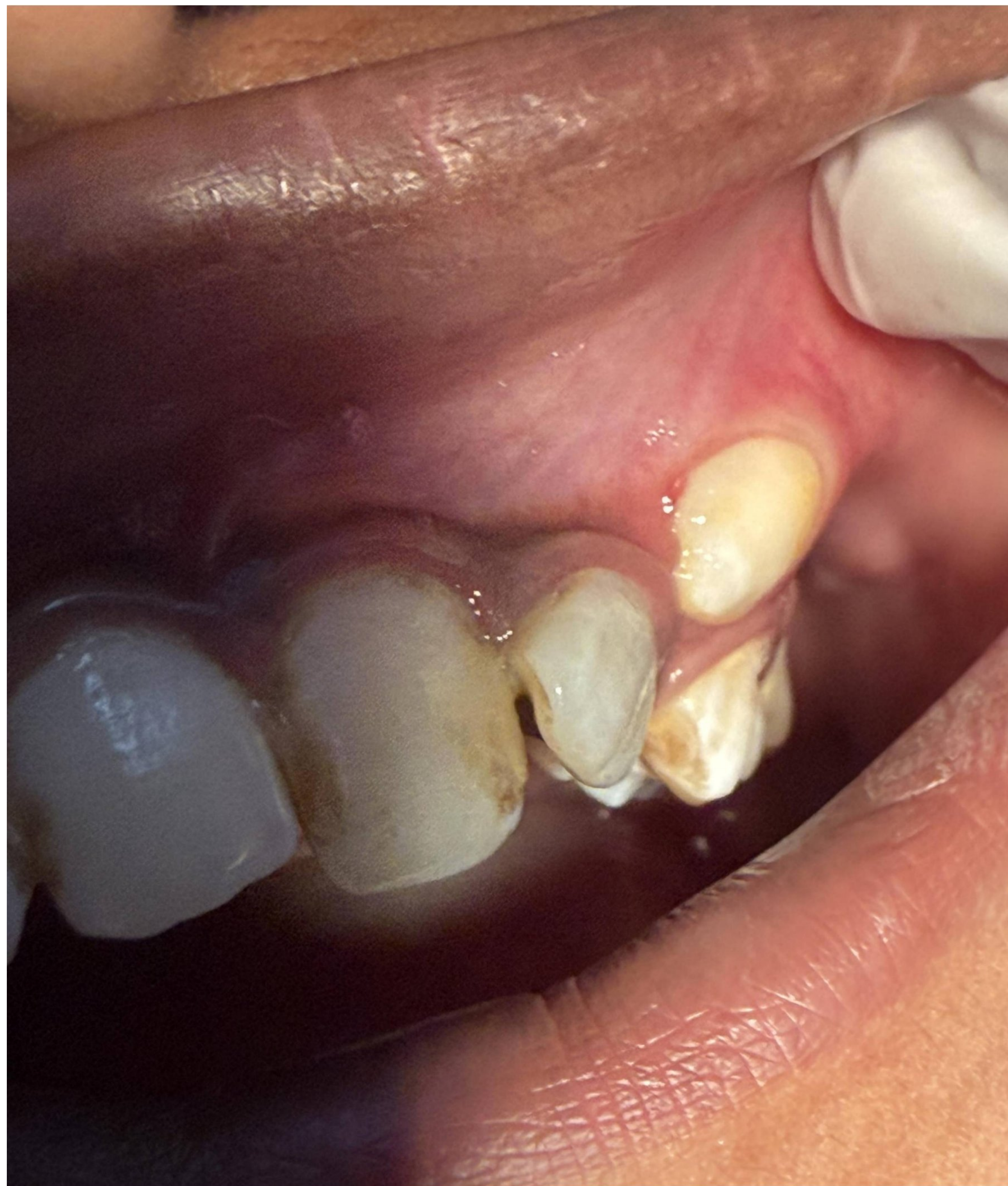

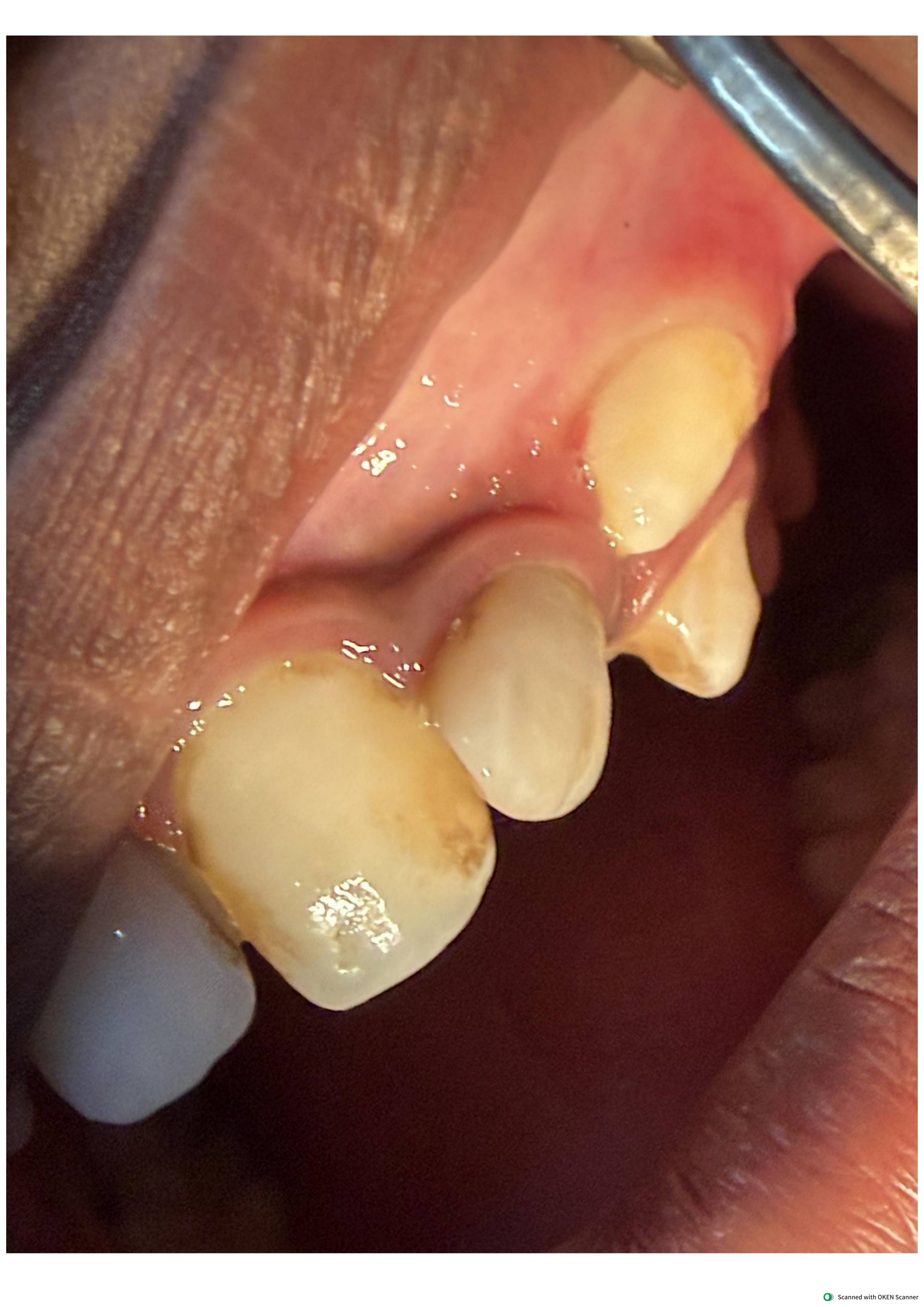

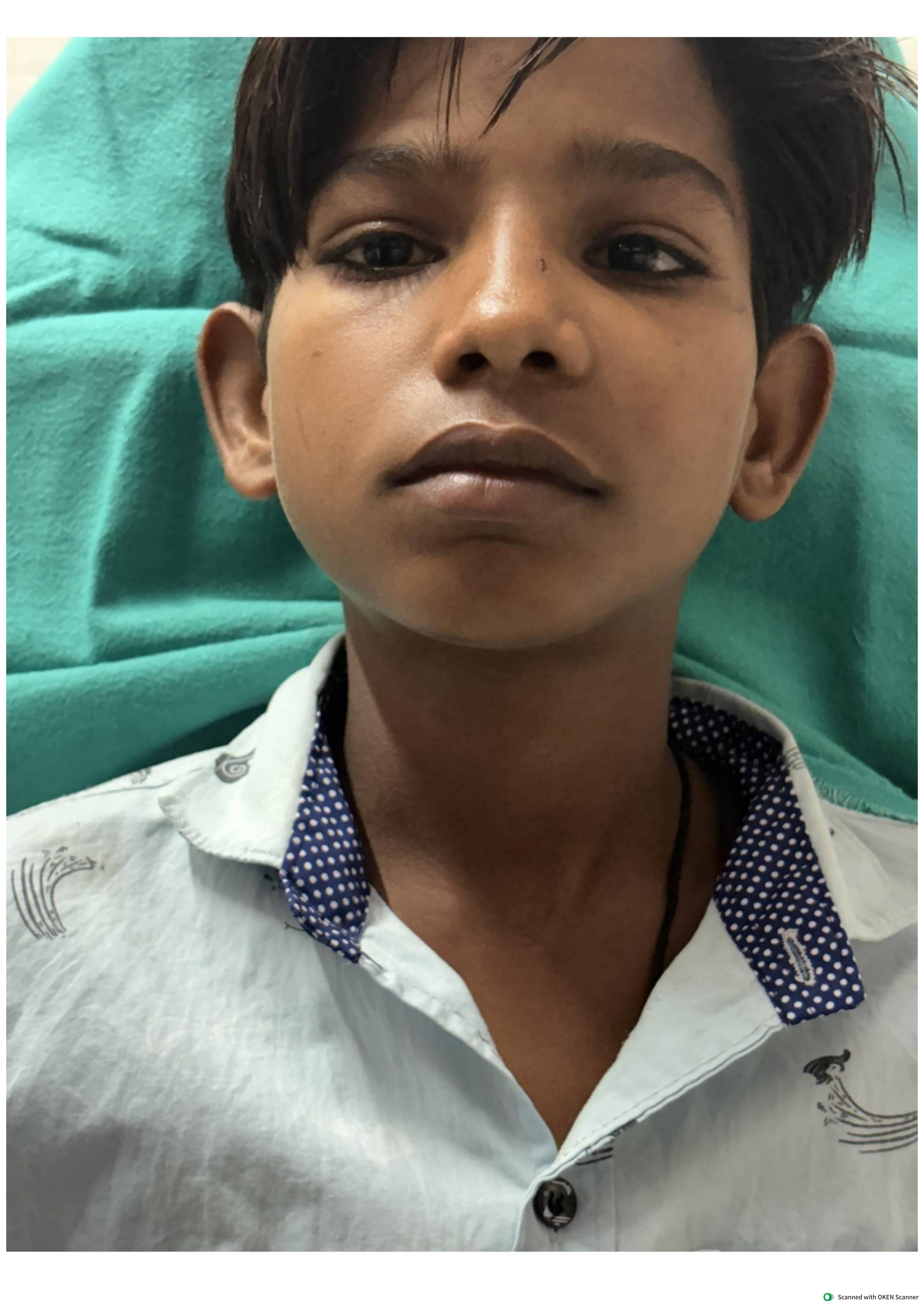

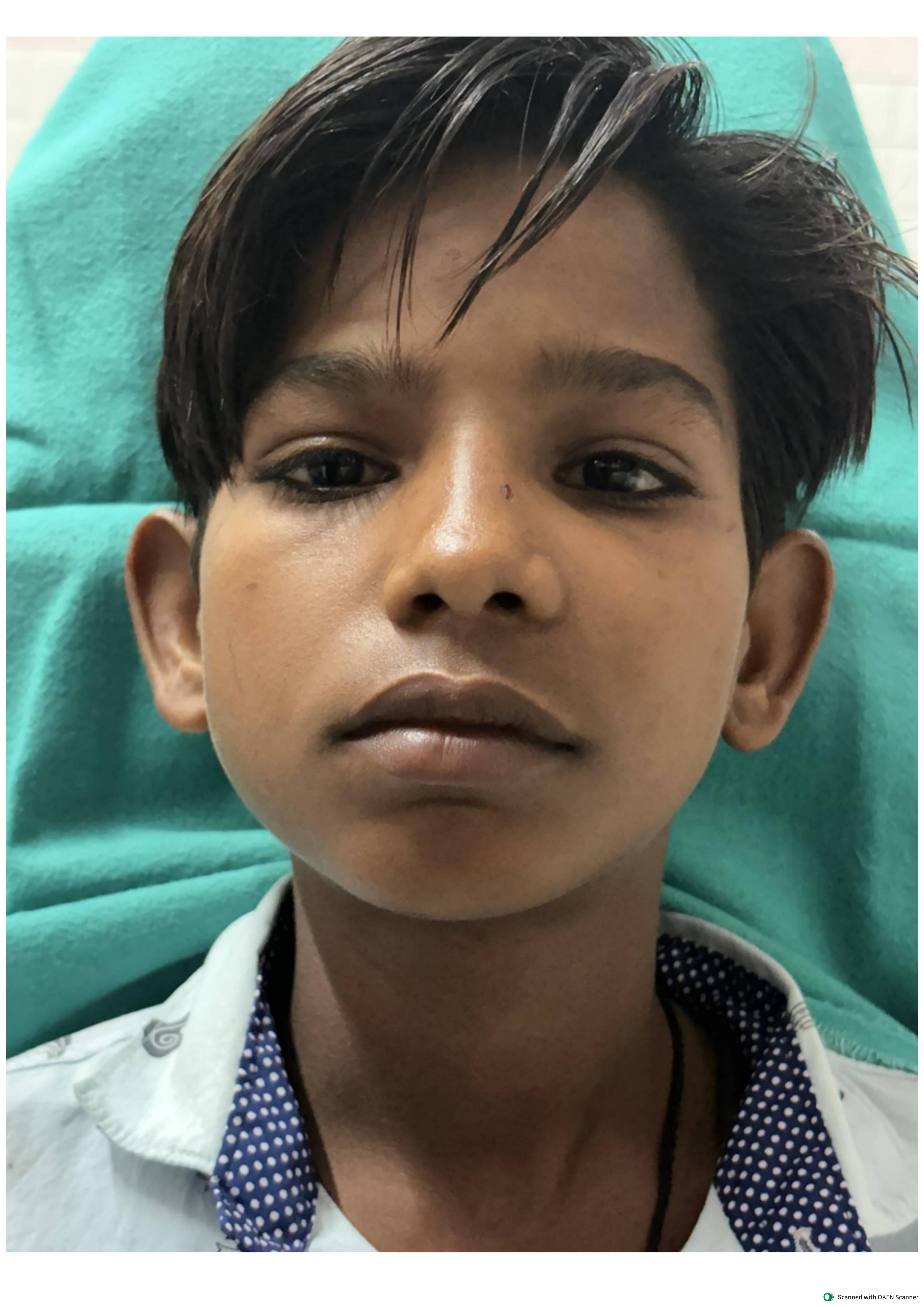

SARJUG DENTAL COLLEGE
&
MATA R. DEVI DENTAL HOSPITAL

Laheriasarai, Darbhanga - 846 003

Approved by - Dental Council of India, New Delhi
Recognized by - Govt. of India, Ministry of Health Family Welfare, New Delhi
Permanently Affiliated to - L.N. Mithila University, Darbhanga

Reg. No - 3979

Patient Name - PUNITA DEVI

Address - SUPAUL

DATE - 20-05-2026

AGE - 62 SEX - F

PHNO -

C/O:- pt complain of burning sensation in right side
since 2-4 yrs

M/H:- ~~ART~~ Hypotension (Not U/m)

Allergy Diabetes Hypertension Bleeding Disorder Pregnancy Others

O/E:-

8 7 6 5 4 3 2 1 | 1 2 3 4 5 6 7 8
8 7 6 5 4 3 2 1 | 1 2 3 4 5 6 7 8

EDCBA | ABCDE
EDCBA | ABCDE

O/E:- oral lichen planus

Dryness of mouth.

ref,

Referred to:-

Investigation:-

BP

BT

CT

HB%

Blood Sugar

FF/PP

Others

HIV

X-Ray:-

IOPA

OPG

T.B Wysolone 10mg

1-0-1

Carp 5.M Fibro Becosult P. X 15 day

1-0-1

Oral Kamawort

4 times a day

Oral Tacrolimus 0.3%

2 times a day

T.B Lincos 1-1-1-1

T.B Pantbi 50 1-0-1

X 15 days,

Valid for one month only.
Ph.No. - 06272-233775

Timing:- Mon to Fri : 09 AM to 01 PM 02 PM to 4 PM
Sat:- 09 AM to 01 PM,
Sunday Closed

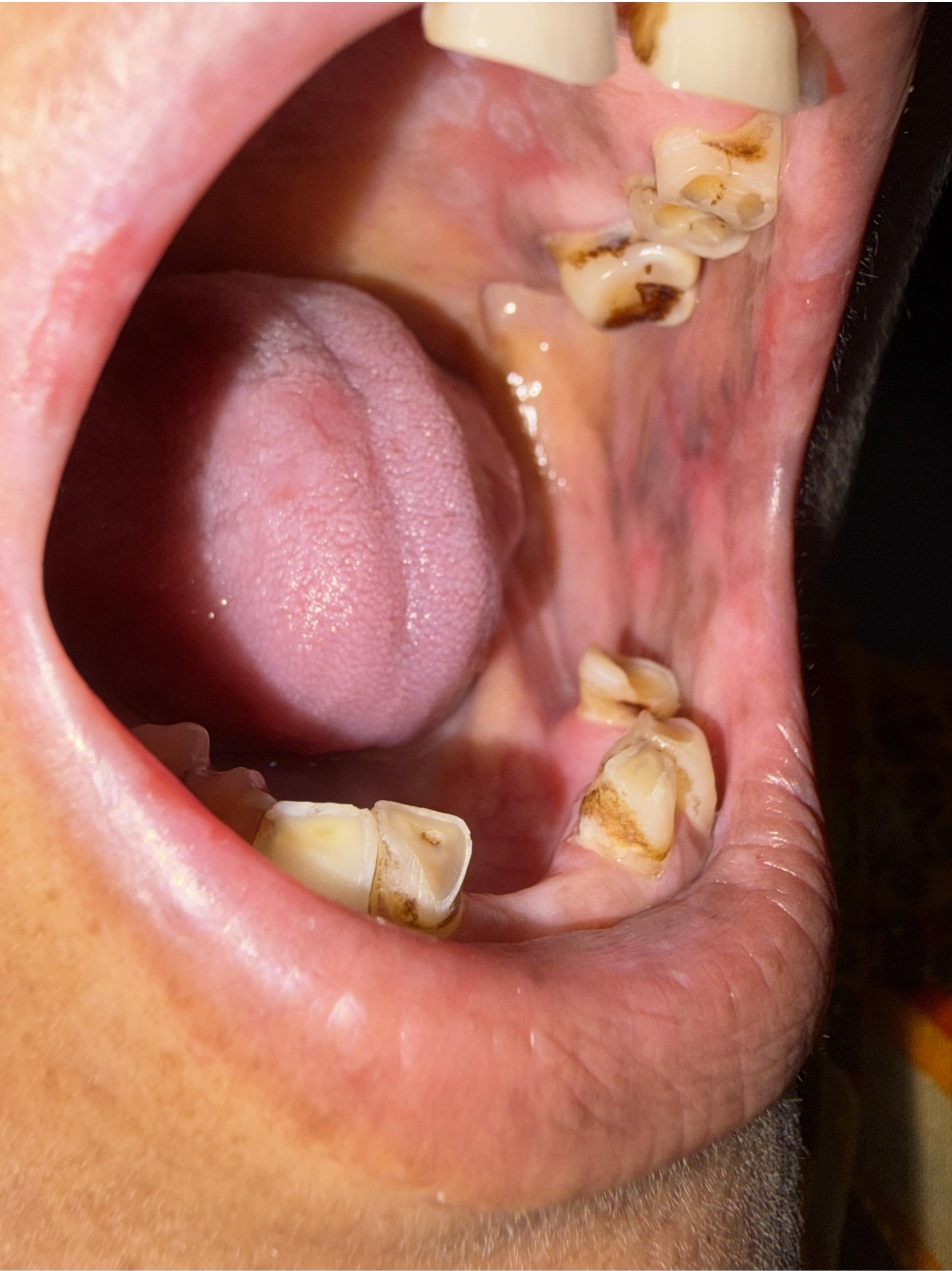

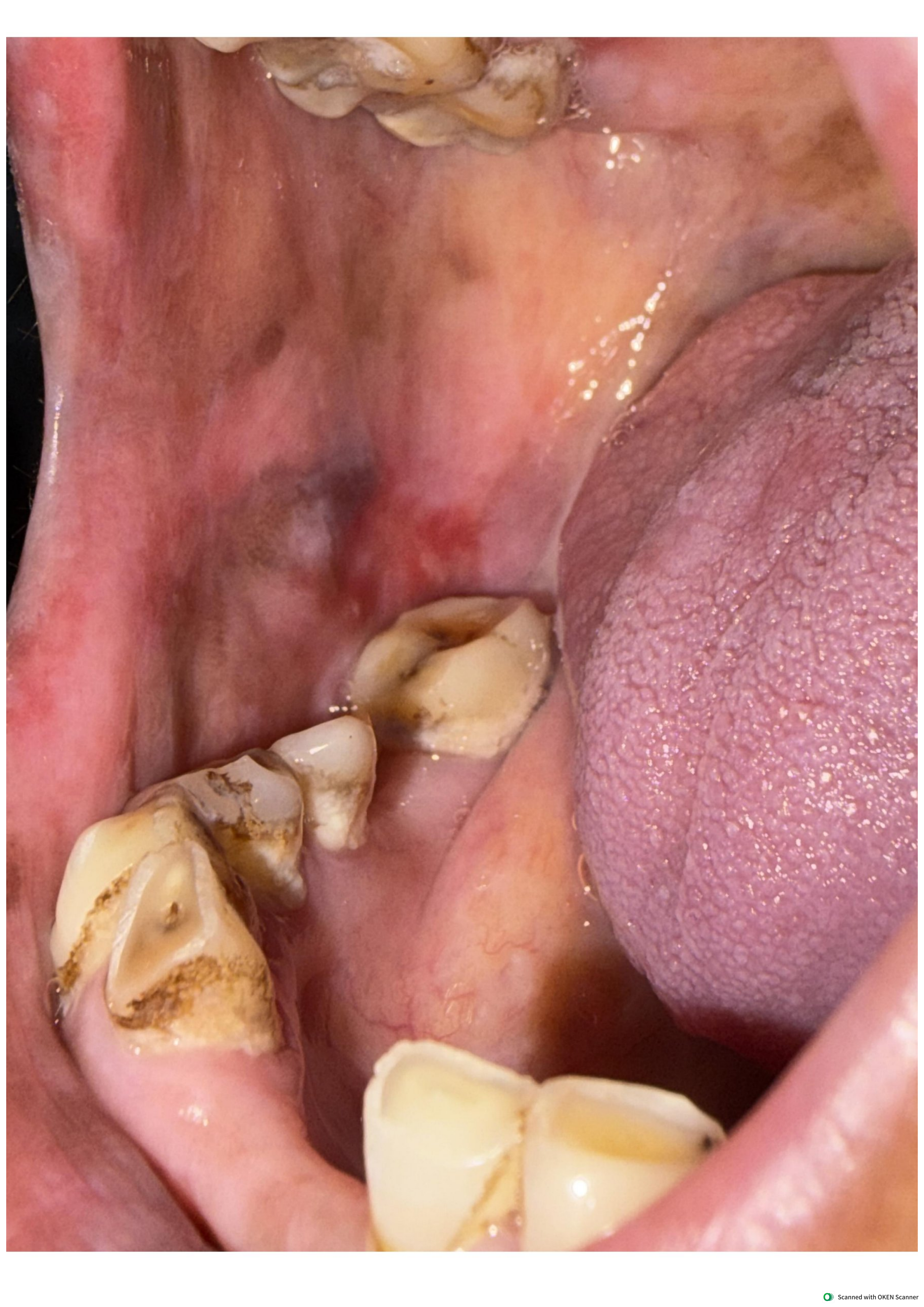

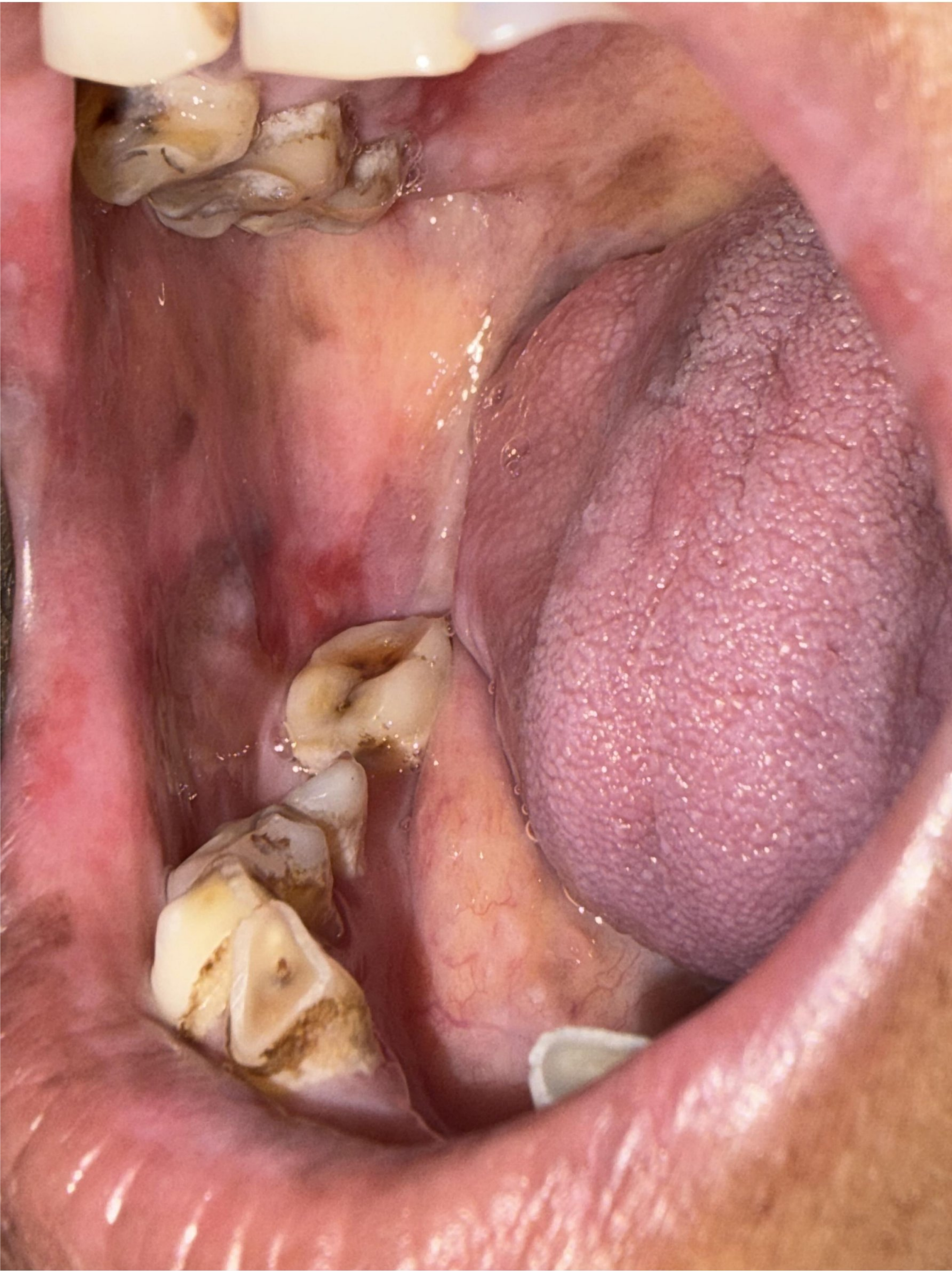

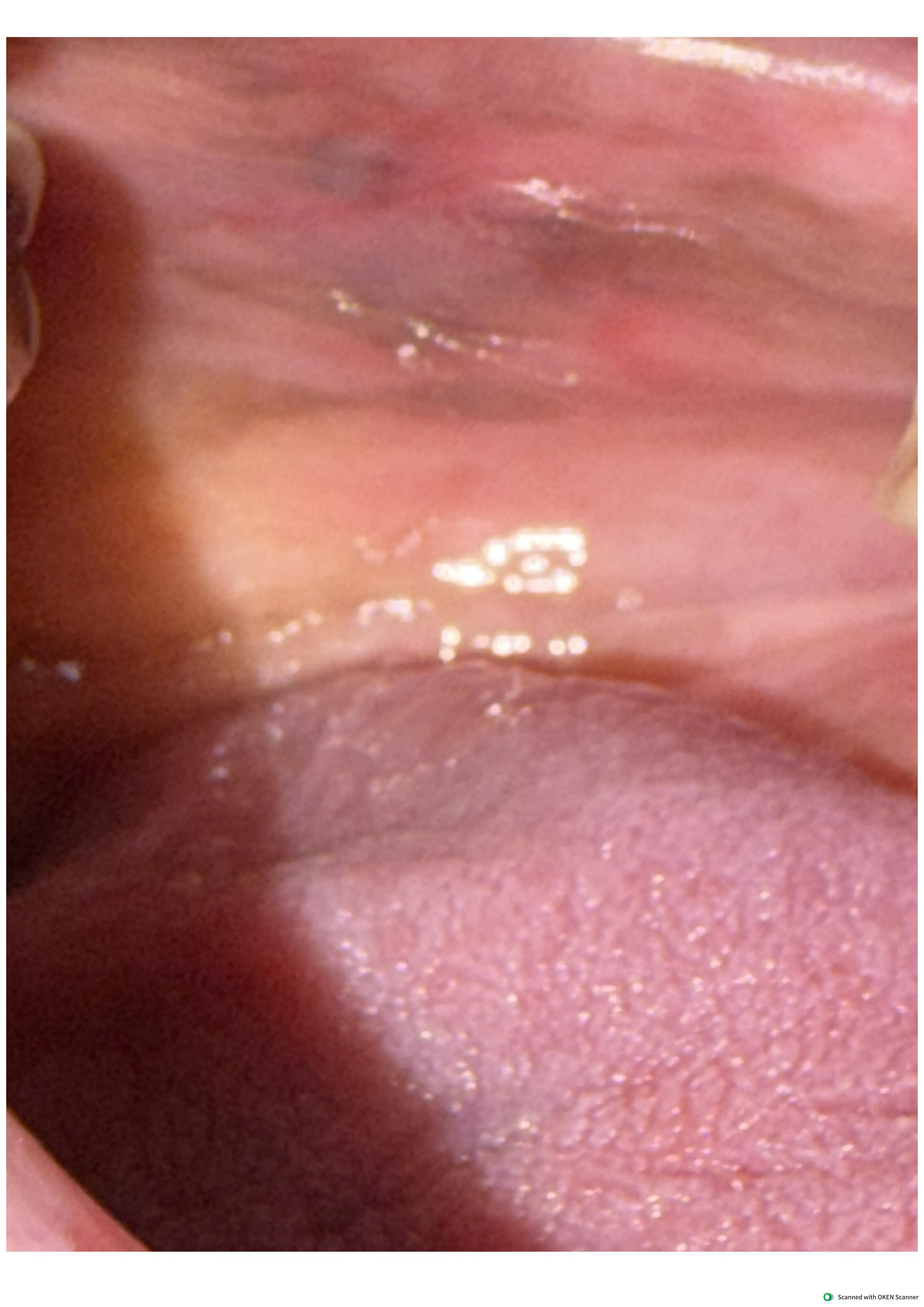

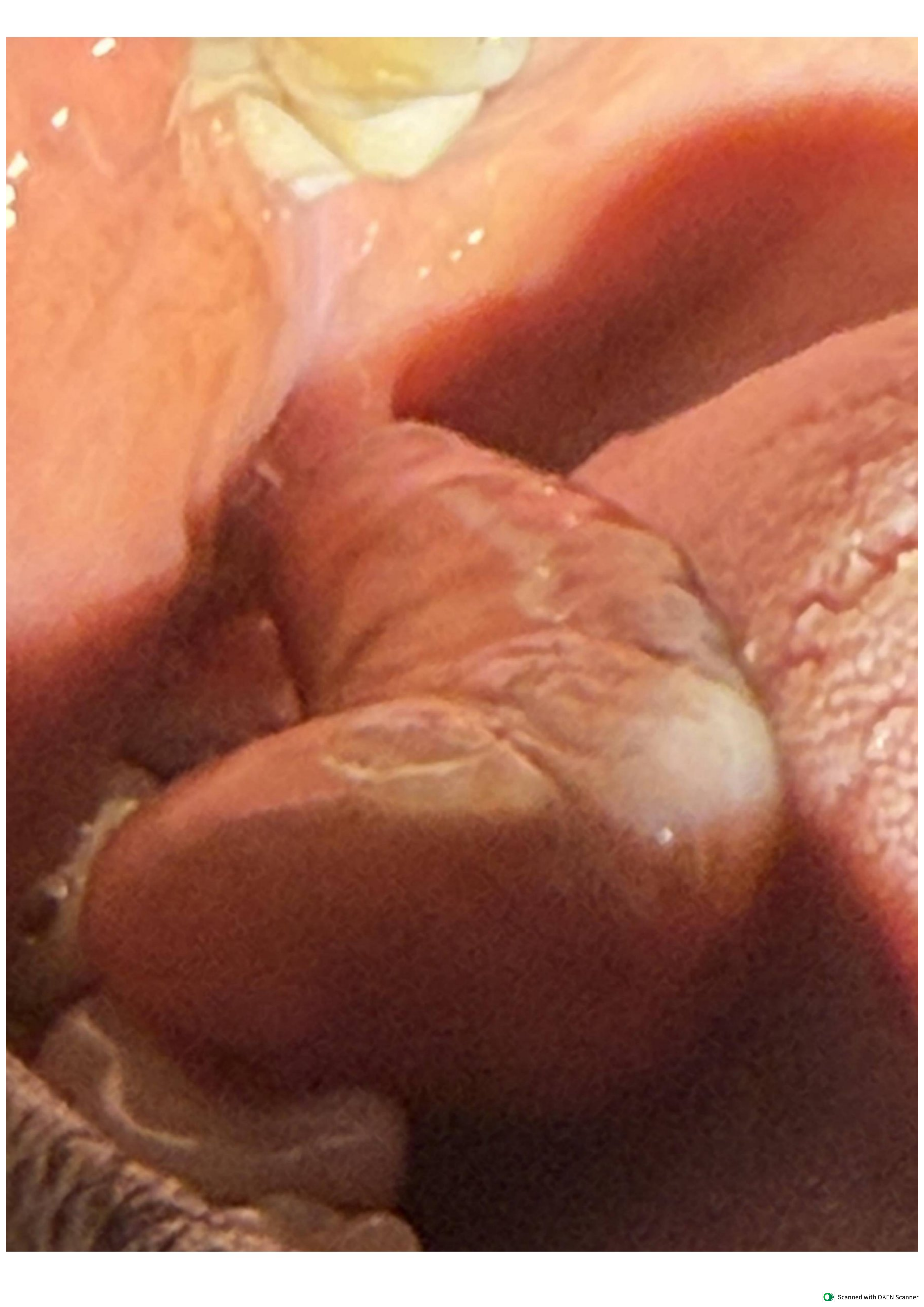

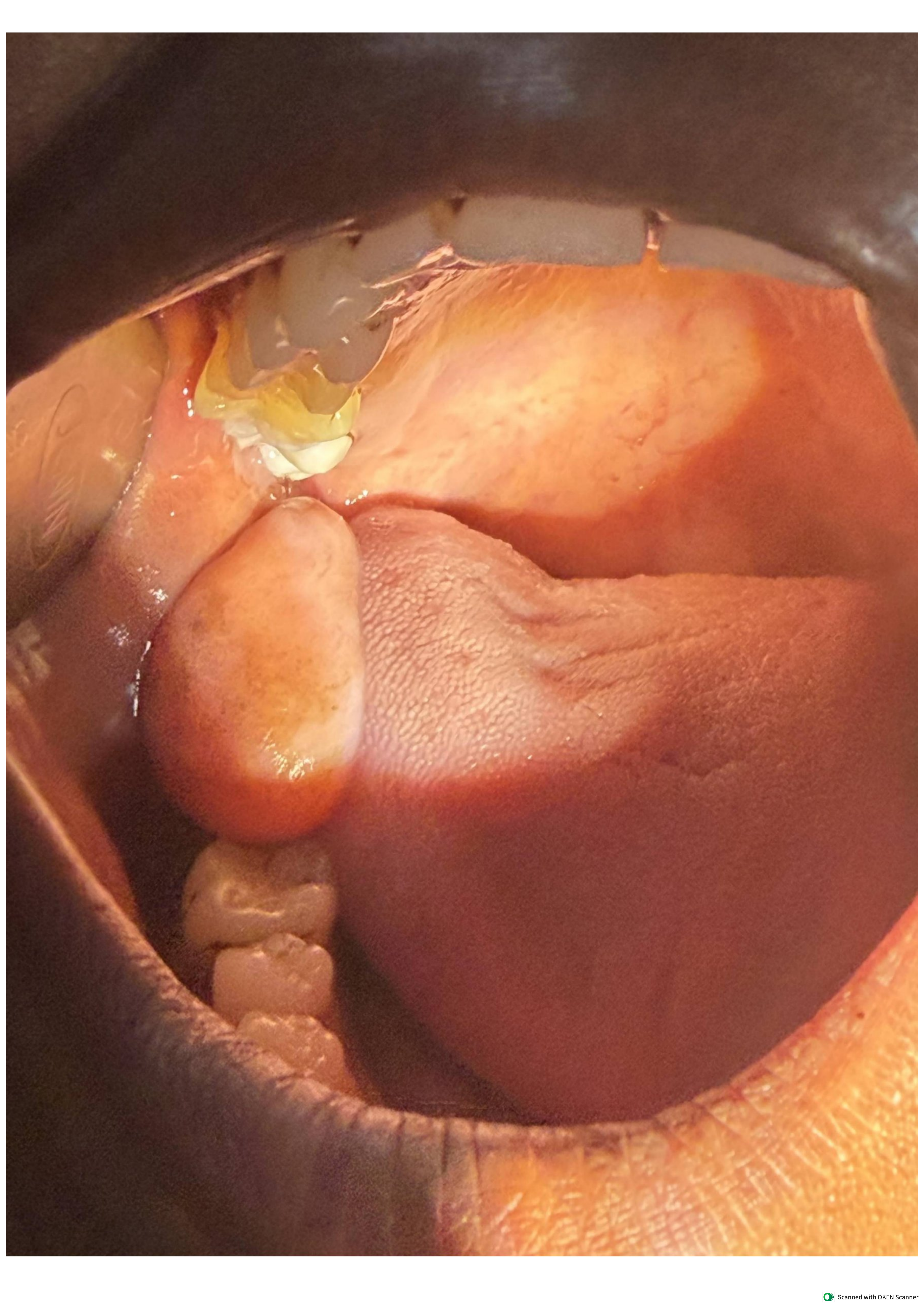

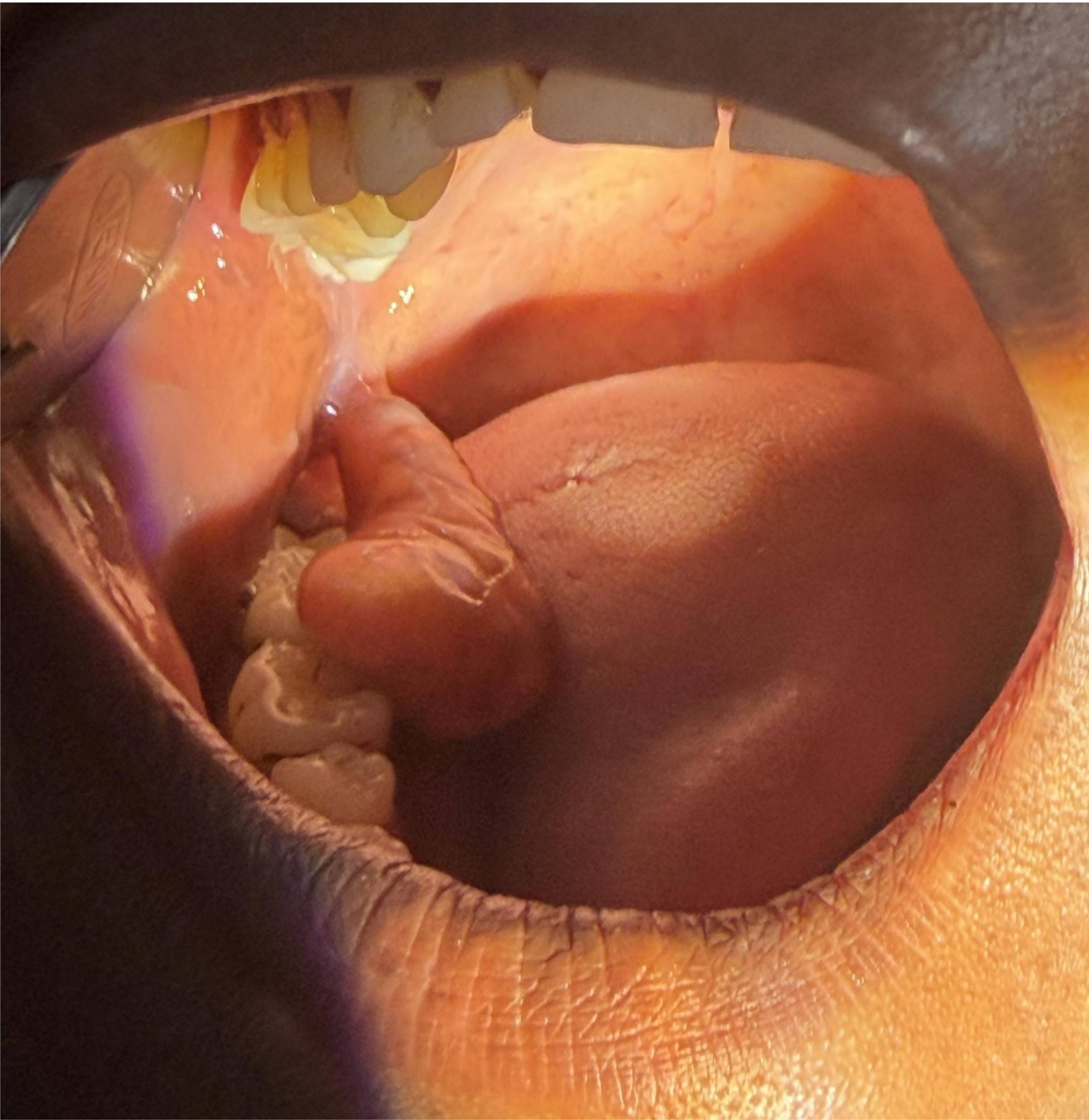

SARJUG DENTAL COLLEGE & MATA R. DEVI DENTAL HOSPITAL



Laheriasarai, DARBHANGA-846003

Approved by Dental Council of India, New Delhi
Recognised by- Govt. of India, Ministry of Health & Family Welfare, New Delhi
Permanently affiliated to- L.N. Mithila University (Darbhanga)

(सेवा ही धर्म)

Reg. No. - 2955

Patient Name - Vibha Kumari

Address - Bahadurpatti

C/O :- Proclamation of growth of

DATE - 08/05/21

AGE - 30

SEX - F

PH. No. - back portion of mouth at right side in buccal area since 5-6 years

M/H :- NRM

Allergy	Diabetes	Heart/Bleeding Disorder	Pregnancy	Fracture	Non-Vital	Edentulous.
Gingival Recession	Impacted	Carious Exposed	Malocclusion	Gingivitis	Root Stamp	

O/E :-

87634321 | 12345678

87654321 | 12345678

EDCBA | ABCDE

EDCBA | ABCDE

Referred to :-

Investigation :-

BT
CT
HB%
Blood Sugar-
HIV- Test

FF/PP
Others

X-Ray :-
TOPA

OPG

O/B:

Redundant soft tissue growth at right retromolar area.

P/O: Fibroma at right side buccal mucosa, retromolar area.

Referral to Oral Pathology.

Mh

SARJUG DENTAL COLLEGE & MATA R. DEVI DENTAL HOSPITAL



Approved by Dental Council of India, New Delhi
 Recognised by- Govt. of India, Ministry of Health & Family Welfare, New Delhi
 Permanently affiliated to- L.N. Mithila University (Darbhanga)

(सेवा ही धर्म)

Reg. No. - 3622

Patient Name - Rupani Devi

Address - Purni

C/O :-

DATE - 16/05/26

AGE - 61 SEX - F

PH. No. -

Patient complains of bleeding gum since 15-20 days

M/H :- Arthritis (4m)

Allergy	Diabetes	Heart/Bleeding Disorder	Pregnancy	Fracture	Non-Vital	Edentulous.
Gingival	Reccssion	Impacted	Carious Exposed	Malocclusion	Gingivitis	Root Stamp

O/E :-

87634321 | 12345678
 87654321 | 12345678

EDCBA | ABCDE
 EDCBA | ABCDE

O/E - Lichen Planus present on left & right buccal mucosa
 Stain grade II
 calculus grade II
 missing teeth i.u.t. 6/6
 RCT treated i.u.t. 5/5

Referred to :-

Investigation :-

BP
 BT
 CT
 HB%
 Blood Sugar-R
 HIV- test
 F/PP
 thers
 Ray :-
 PA

Rx
 Tab Wysolem 10mg
 1-0-1
 Cap E.M. Fibro
 1-0-1
 Bint Travonam 0.03%
 2 times daily
 Bint Kanavort
 4 times daily

x 15 days

~ Nth,

Timing :- Mon to Fri : 09 AM to 01 PM, 02 PM to 04 PM
 Sat :- 09.30 AM to 02 PM
 Sunday Closed









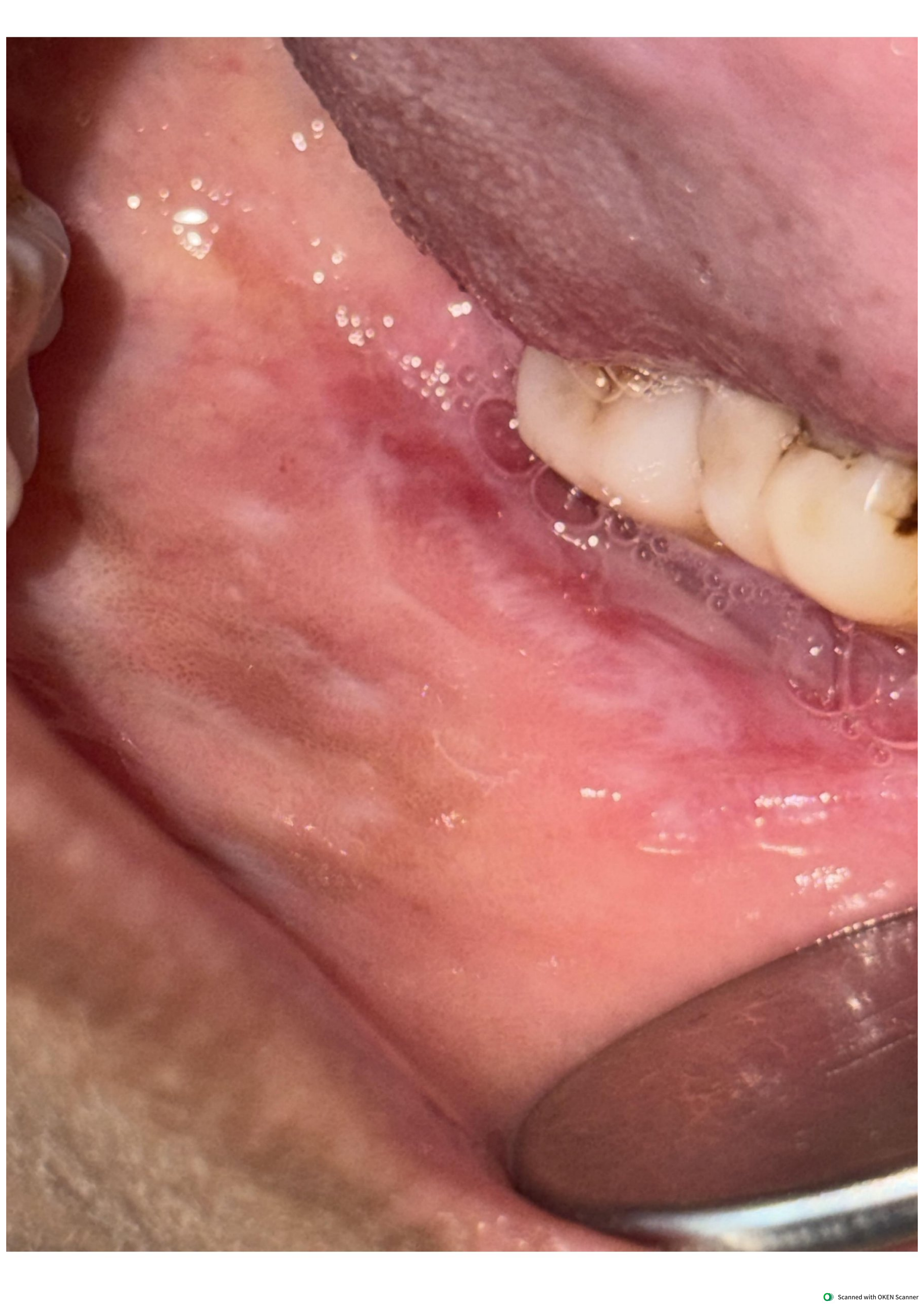

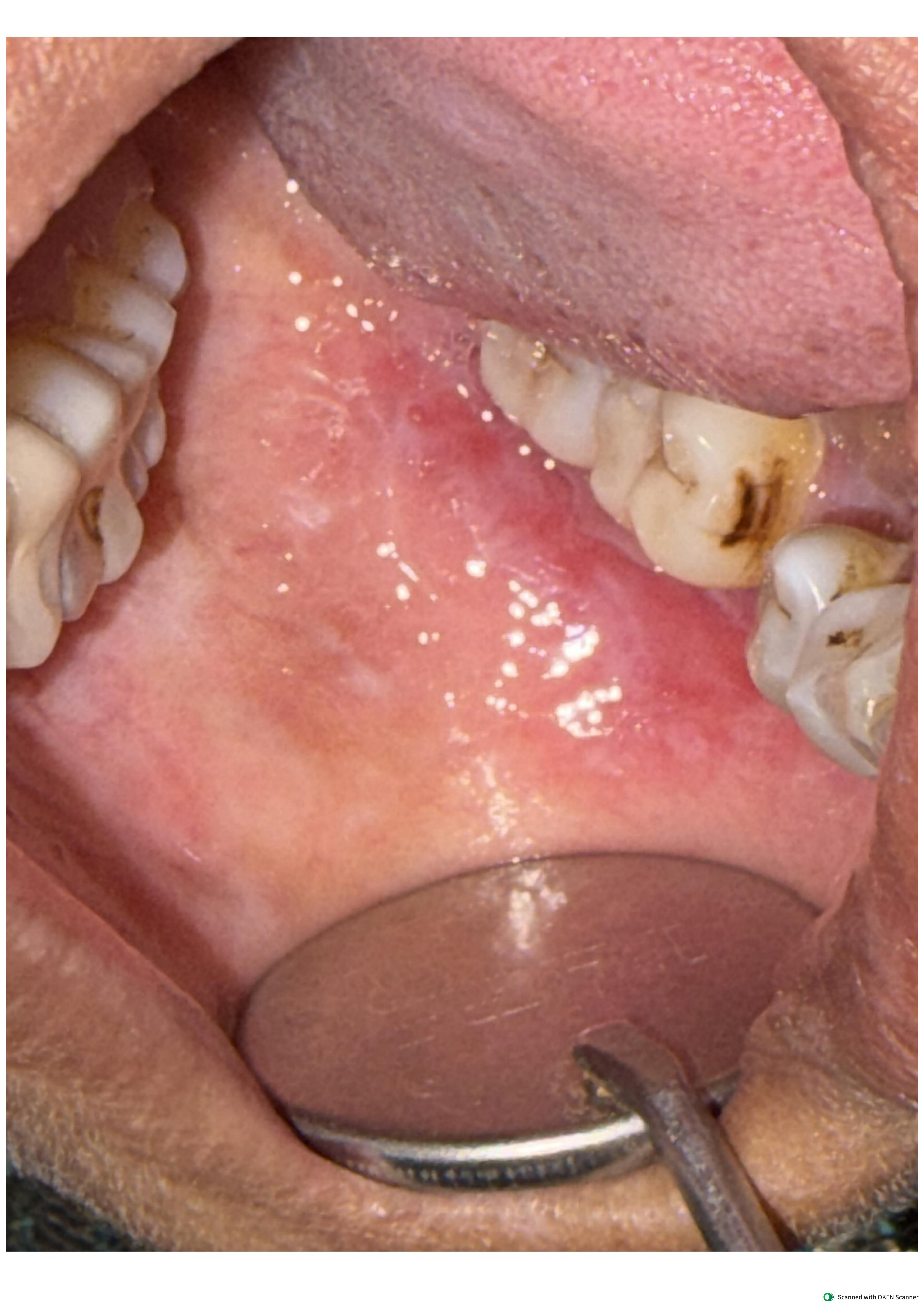

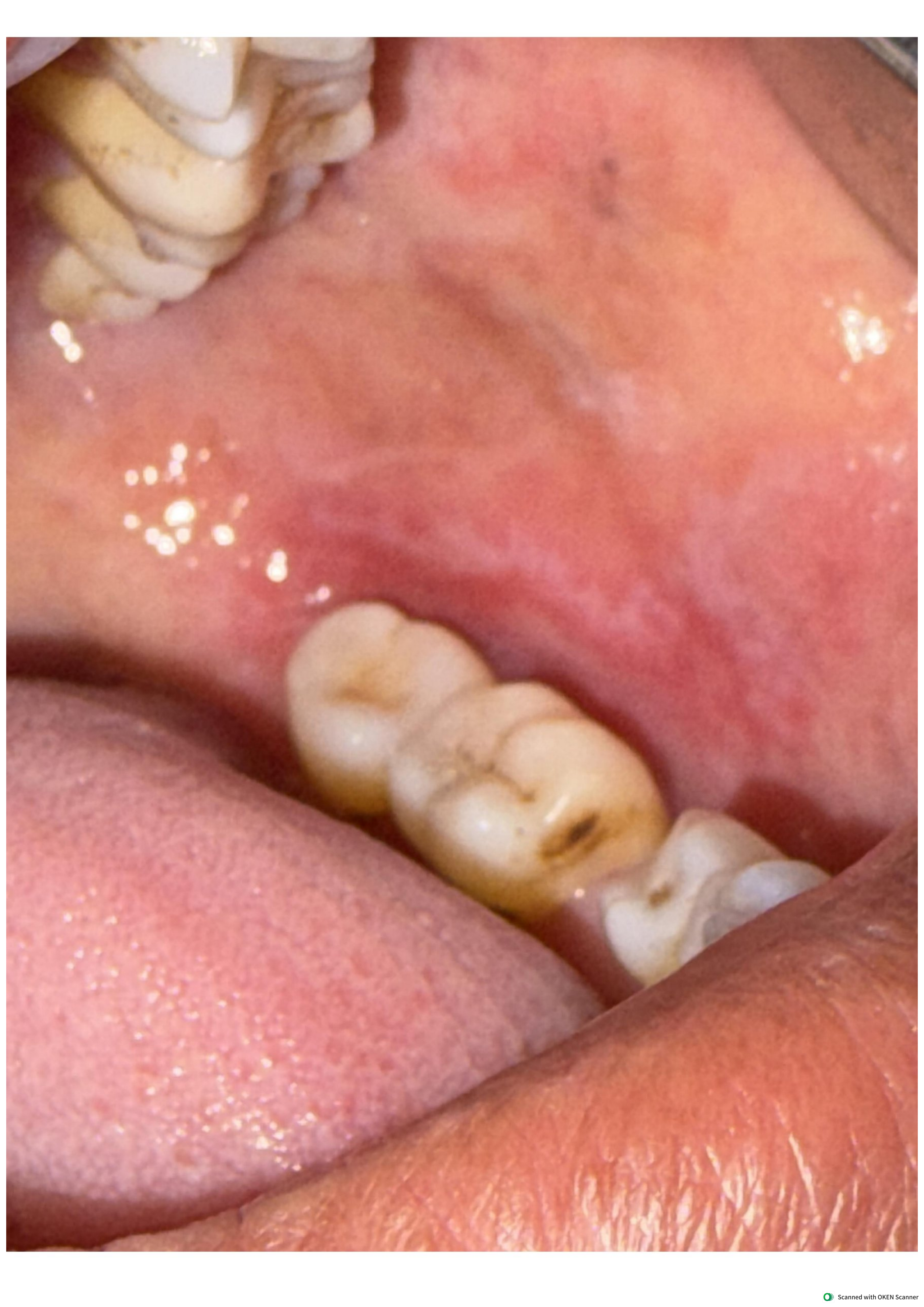

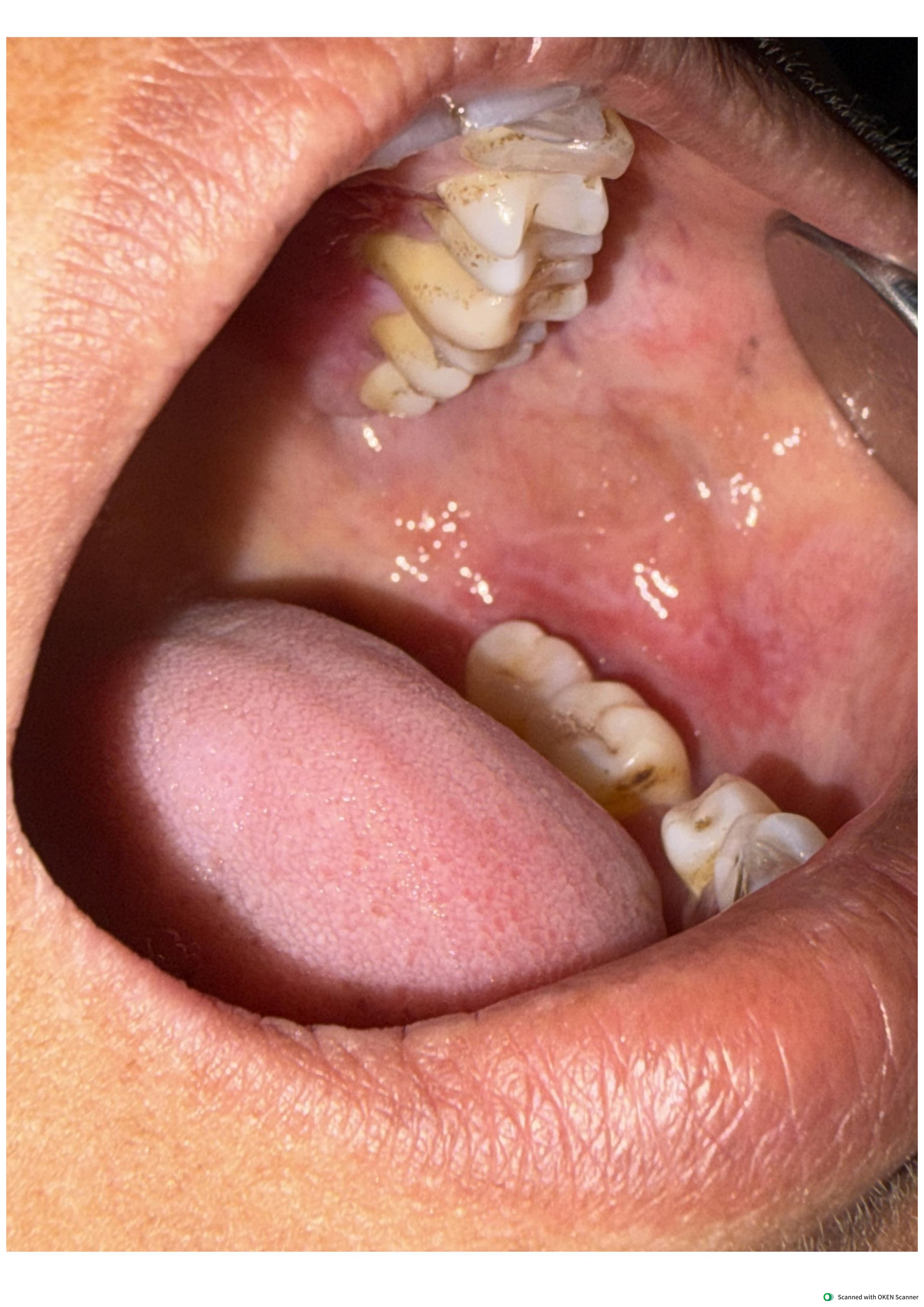

SARJUG DENTAL COLLEGE & MATA R. DEVI DENTAL HOSPITAL

Laheriasarai, DARBHANGA-846003



Approved by Dental Council of India, New Delhi

Recognised by- Govt. of India, Ministry of Health & Family Welfare, New Delhi

Permanently affiliated to- L.N. Mithila University (Darbhanga)

(सेवा ही धर्म)

Reg. No. -

3506

Patient Name -

Surendar Sahni

Address -

Hanumanagar

C/O :-

Patient complains of not able to eat since masticate since 3-4 months

M/H :- Diabetes (U/M)

DATE - 15/05/26

AGE - 55

SEX - M

PH. No. -

Allergy	Diabetes	Heart/Bleeding Disorder	Pregnancy	Fracture	Non-Vital	Edentulous.
---------	----------	-------------------------	-----------	----------	-----------	-------------

Gingival	Reccssion	Impacted	Carious Exposed	Malocclusion	Gingivitis	Root Stamp
----------	-----------	----------	-----------------	--------------	------------	------------

O/E :-

87634321 | 12345678

87654321 | 12345678

EDCBA | ABCDE

EDCBA | ABCDE

O/E :- Generalised Attrition

• Mobility in

8 7 5 8
5 7 8

• Root Stamp

7

• Stain grade II

• Calculus grade II

Referred to :-

Investigation :-

BT

CT

HB%

Blood Sugar - R

HIV - R

FF/PP

Others

X-Ray :-

TOPA

OPG

Rx

①

Limcee / Chewcee 50mg

Chew once daily x one month

Advice

①

Quit detrimental habits.

②

Drink plenty of water

Timing :- Mon to Fri : 09 AM to 01 PM, 02 PM to 03 PM, Sunday







