

Name :- Suril Kumar Bhagat

Regno :- 4766

Age / sex :- 42/M

① Chief complain :-

Patient complains of ulcer & pain in right & left side of cheeks since 20 days.

② Clinical findings :-

Presence of greyish patch on dorsal surface of tongue extending approximately 3cm x 2cm.

- Lesion is non-scrutable & surface is rough.
- Adjacent mucosa is normal
- No signs of pus discharge.
- On palpation lesion felt raised and non-tender.

③ Histopathological findings

- The given H&E stain section reveals hyperkeratinized epithelium followed by connective tissue stroma.
- Mild amount of dysplasia is seen in epithelium.
- Connective tissue stroma shows moderate amount of chronic inflammatory cells.

④ Provisional Diagnosis - Leukoplakia

⑤ Final diagnosis - Leukoplakia



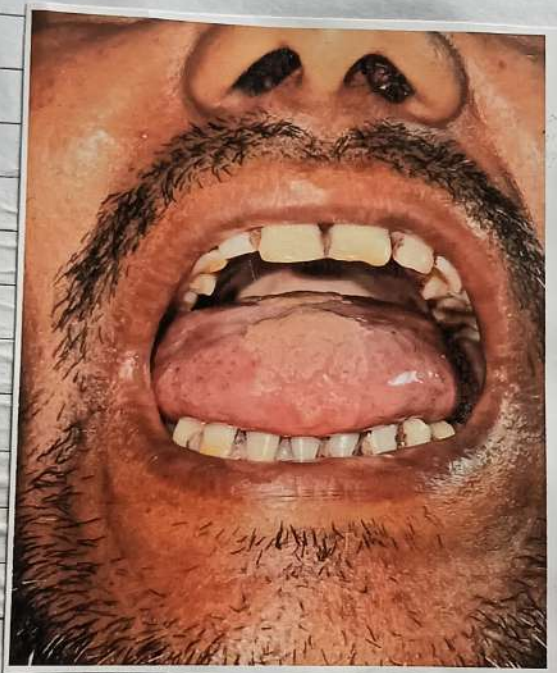

✓ Leukoplakia on dorsal surface
of tongue

Ajha
01/06/26

Date :- 15/6/26

Ajanta

Page No.

Date



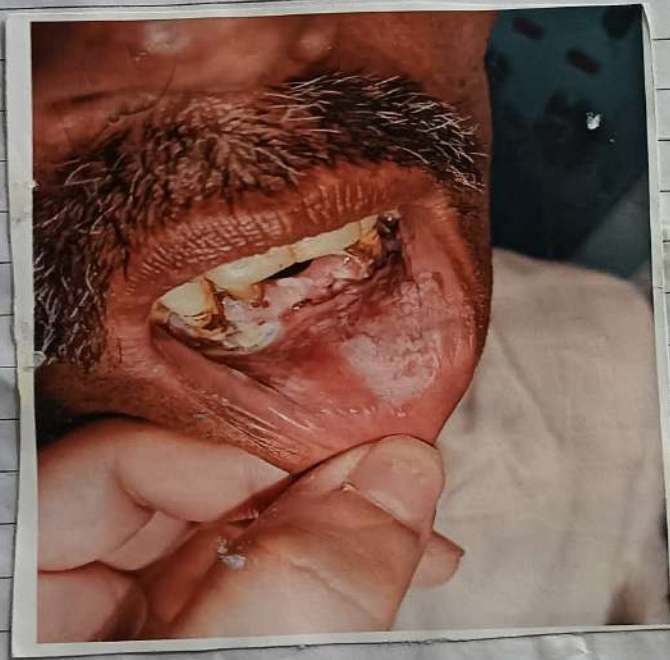

Tobacco Pouch Keratoma and
Leukoplakia

Name - Md.

Reg no - 6018

Age / sex - 5

① Chief complaint
burning sensation
region

② Clinical
- Present
right
extending
33 to

- Ulcer

③ Histopathology
- Surface
resem
app
& rough

④ Histopathology
- The
epithel
stre
Mild
epith
mos
There

Name - Md. Mokim

Regno - 6018

Age / sex - 57 / M

① Chief complain :- Patient complains of burning sensation in lower front tooth region since 5-6 weeks.

② Clinical finding :-

- Presence of greyish white patch on right & left labial vestibule extending from ^{distal} mesial aspect of 33 to mesial aspect of 43.

- Ulceration ^{& pain} present I.R.T. $\frac{1}{3}$

③ Histopathological findings - Pain present in surface is rough with velvety texture resembling a "cracked mud like appearance". On palpation lesion felt raised & rough. Lesion was non tender & non scabbed.

④ Histopathological findings

- The given H & E section reveals hyperkeratinized epithelium followed by connective tissue stroma.

- Mild amount of dysplasia is seen in epithelium. Connective tissue stroma shows moderate amount of chronic inflammatory cells.

- There is acanthosis in spinous cell layer.

- Provisional diagnosis: Tobacco pouch Keratosis with Leukoplakia

- Final diagnosis - Tobacco pouch Keratosis with Leukoplakia.

15/6/26.