



SARJUG DENTAL COLLEGE & HOSPITAL & MATA R.DEVI DENTAL HOSPITAL

Laheriasarai, Darbhanga - 846 003

Approved by - Dental Council of India, New Delhi
Recognized by - Govt. of India, Ministry of Health Family Welfare, New Delhi
Permanently Affiliated to - L.N.Mithila University, Darbhanga

Reg. No - 7610

DATE - 04-07-2026

Patient Name - SAGENDRA KAMTI

AGE - 45 SEX - M

Address - DARBHANGA

PHNO -

C/O :- Patient complains of white area in mouth since 3-4 months.

M/H:- 4/0 Tobacco chewing 8-10 times a day since 15 years.

Allergy	Diabetes	Hypertension	Bleeding Disorder	Pregnancy	Others
---------	----------	--------------	-------------------	-----------	--------

O/E:-

8 7 6 5 4 3 2 1	1 2 3 4 5 6 7 8
8 7 6 5 4 3 2 1	1 2 3 4 5 6 7 8

EDCBA	ABCDE
EDCBA	ABCDE

O/E: Greyish white patch present at lower labial mucosa having "Cracked Mud Appearance". It is more scrappable in nature. It is more tender on palpation. The surface is rough, leathery in consistency.

Referred to:-

Provisional Diagnosis: Oral Leukoplakia at lower labial mucosa.

Investigation:-

BP
BT
CT
HB%
Blood Sugar-

FF/PP
Others

X-Ray:-
IOPA

OPG

Adv: Quit the habit of tobacco.

Rx Cap Berzosole 1-0-1
Aint Tretin 0.025%
4 times a day. } X 30 days

Pt recalled after 30 days for follow up.

✓ Hdy





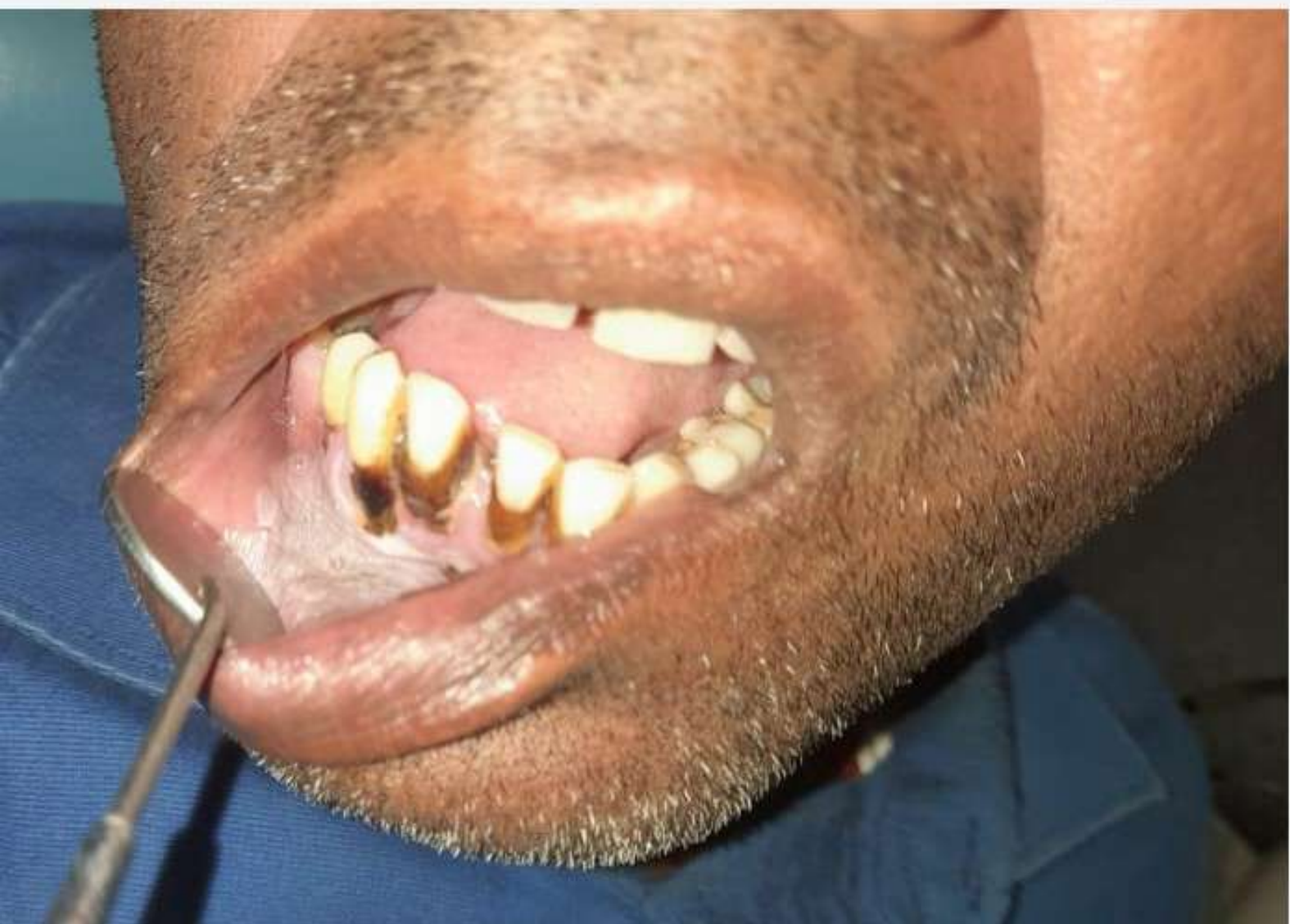

Laheriasarai, Darbhanga - 846 003

Approved by - Dental Council of India, New Delhi
Recognized by - Govt. of India, Ministry of Health Family Welfare, New Delhi
Permanently Affiliated to - L.N.Mithila University, Darbhanga

Reg. No - 7637

DATE - 04-07-2026

Patient Name - MANJUSHA DEVI.

AGE - 55 SEX - F

Address - DMCH

PHNO -

CO:- pt complain of deviation of lower lip towards right side
and inability to close ~~right eye~~ left eye.

M/H:~

Allergy	Diabetes	Hypertension	Bleeding Disorder	Pregnancy	Others
---------	----------	--------------	-------------------	-----------	--------

O/E:-

O/E: Drooling of saliva from corner of mouth.

8 7 6 5 4 3 2 1	1 2 3 4 5 6 7 8
8 7 6 5 4 3 2 1	1 2 3 4 5 6 7 8

$EDCBA$	$ABCDE$
$EDCBA$	$ABCDE$

Brooding of tears from corner of eyes. Dent skin of lower lip toward right

Referred to:-

Provisional Diagnosis: Bell's Palsy ??

Investigation:-

BP

BT

CT

HB%

Blood Sugar-

FF/PP

Others

X-Ray:-

IOPA

OPG

Rx-

Tab Wysolone	10mg	} x 7 days
	1-0-1	
Tab Acyclovir	400	
	1-1-1-1	
Caps Bacosant	1-0-1	
Tab Pseudo	40	1-0-0

Pt recalled after 7 days for follow-up.

Timing:- Mon to Fri : 09 AM to 01 PM 02 PM to 4 PM





SARJUG DENTAL COLLEGE & HOSPITAL

MATA R. DEVI DENTAL HOSPITAL

Laheriasarai, Darbhanga - 846 003

Approved by - Dental Council of India, New Delhi
Recognized by - Govt. of India, Ministry of Health, Family Welfare, New Delhi
Permanently Affiliated to - L.N. Mithila University, Darbhanga

Reg. No - 8209

DATE - 11-07-2026

Patient Name - AMLESH KUMAR

AGE - 30 SEX - M

Address - SITAMARHI

PHNO -

CO - Patient complains of reduced mouth opening and burning sensation on taking food since 2-3 months.
M/H - H/O Gutka chewing (4 times/day since 6 years), Tobacco chewing (6 times/day since 1 year)

Allergy	Diabetes	Hypertension	Bleeding Disorder	Pregnancy	Others
---------	----------	--------------	-------------------	-----------	--------

O/E:-

87654321	12345678
87654321	12345678

O/E: Bleaching present at both left & right but L more.

EDCBA	ABCDE
EDCBA	ABCDE

Reduced mouth opening measuring 16mm.
Greyish white patch at lower labial vestibule, at left side with wrinkled appearance.
Provisional Diagnosis: OSMF Stage II clinical at both side but L more.
Stage II functional with Tobacco pouch

Referred to:-

Investigation:-

BP
BT
CT
HB%
Blood Sugar-

FF/PP
Others

X-Ray:-
IOPA

OPG

Keratosis at left lower labial mucosa.

Adv: ① Quit the habit of tobacco chewing and gutka chewing
② Mouth opening exercises.

Rx Cap S.M Fibro
10-1

Quit Kamark for topical application
4 times a day

Quit Tretin 0.025% for topical application
4 times a day

Preceded after 30 days for follow-up.

MS

x30 degree.





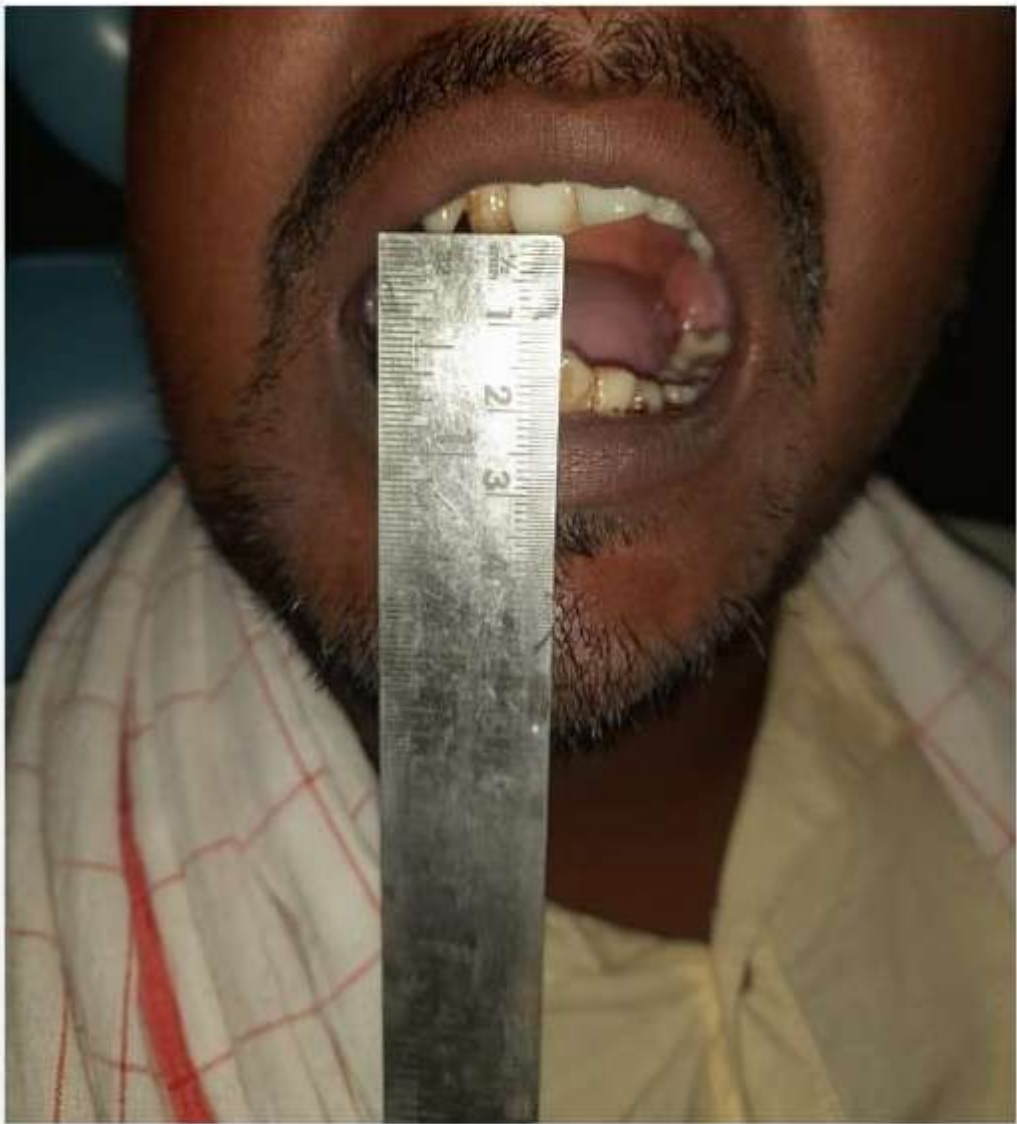

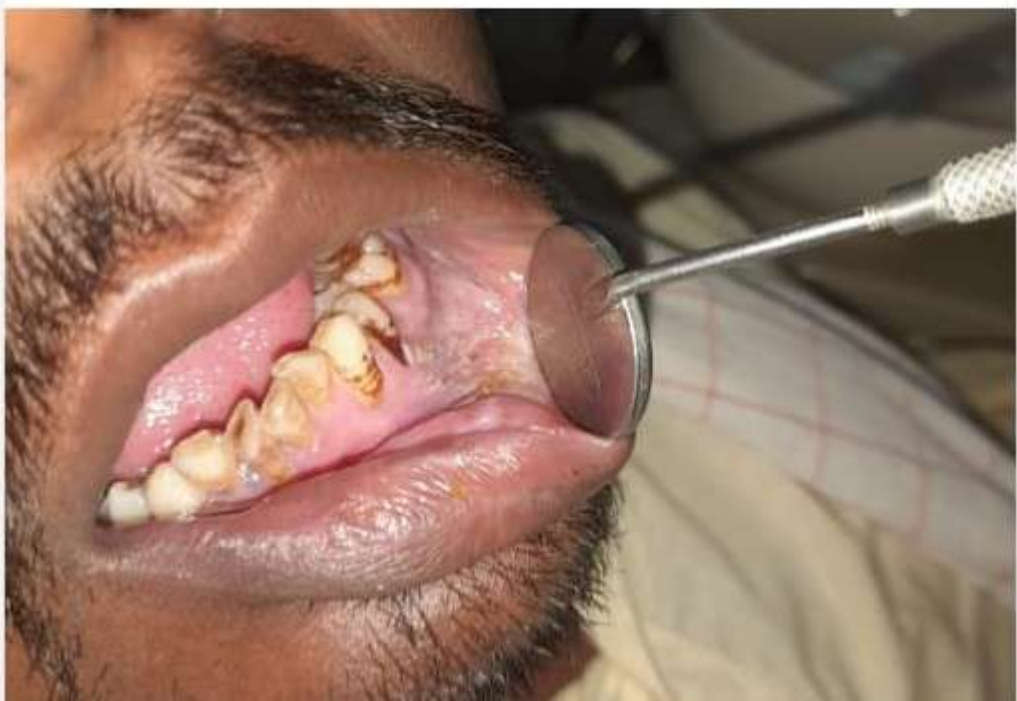

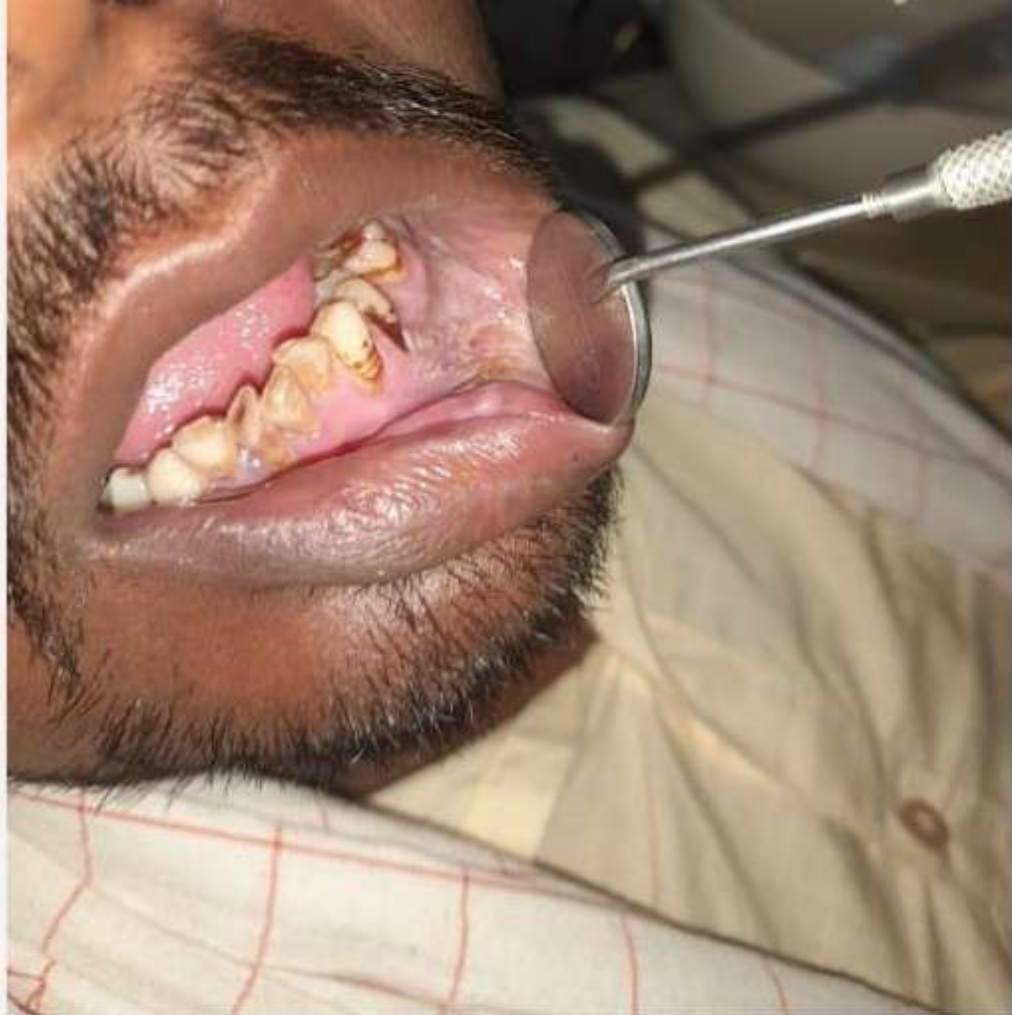

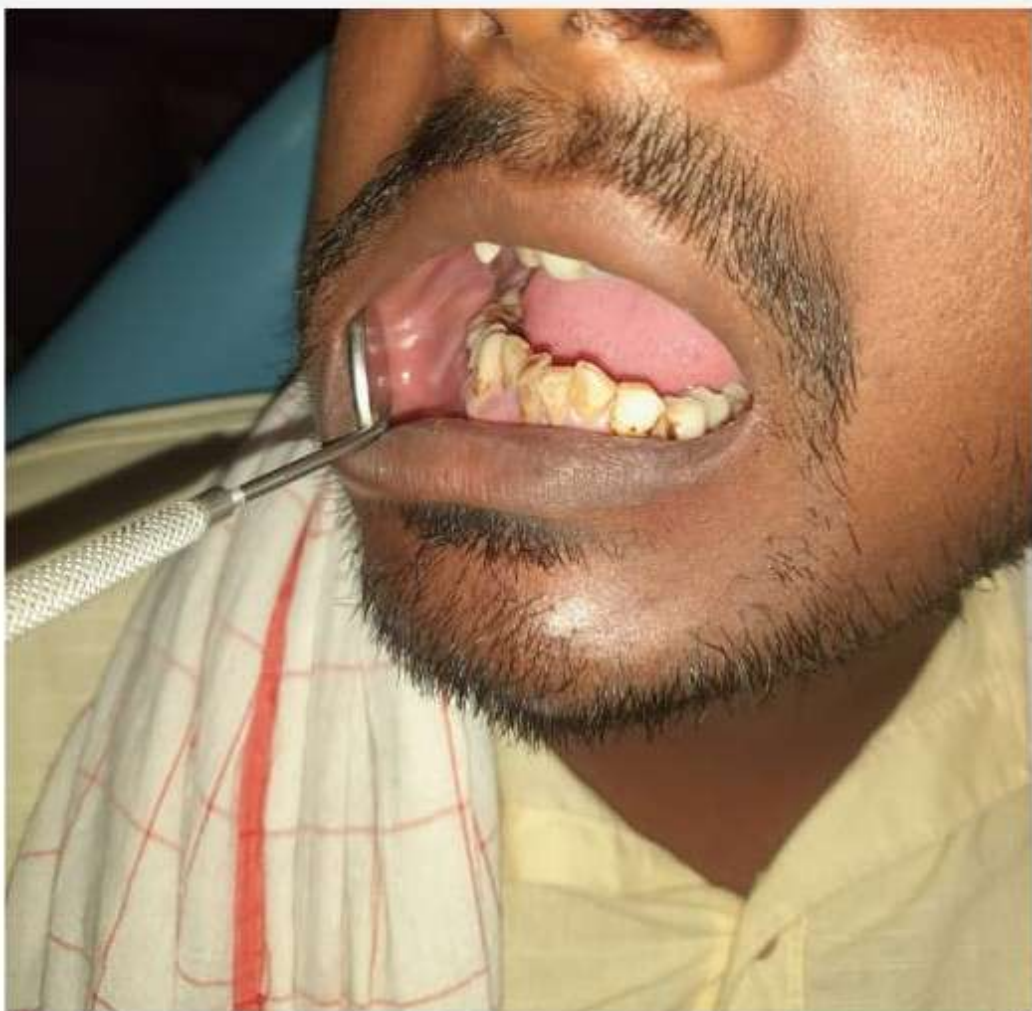

SARJUG DENTAL COLLEGE & MATA R. DEVI DENTAL HOSPITAL

Laheriasarai, DARBHANGA-846003



Approved by Dental Council of India, New Delhi
Recognised by Govt. of India, Ministry of Health & Family Welfare, New Delhi
Permanently affiliated to L.N. Mithila University (Darbhanga)

(सेवा से पूर्व)

Reg. No. - 8009

Patient Name - Raja Kumar Yadav

Address - Fardaha

CID - Patient complains of ulcer and burning sensation in mouth since 1 year

MIH - N.R.H.

DATE - 09/07/26

AGE - 25 SEX - M

PH. No.

PH. No. -

Allergy	Diabetes	Heart/Bleeding Disorder	Pregnancy	Fracture	Non-Vital	Edentulous
---------	----------	-------------------------	-----------	----------	-----------	------------

Gingival Recession	Impacted	Caries Exposed	Malocclusion	Gingivitis	Root Stamp
--------------------	----------	----------------	--------------	------------	------------

O/E :-

87634321 | 12345678

87654321 | 12345678

EDCBA | ABCDE

EDCBA | ABCDE

o/e to white leathery lesions on buccal mucosa with erythematous area

Referred to :-

Dr. D.S. (1) Oral reticular lichen planus

Investigation :-

Rx

(1) Vermisol 150mg (9)
Thurs - Fri - Sat x 3 weeks

(2) Turbo Cort 0.1% 15 days
Apply twice daily x ~~one month~~

(3) Sm-fibro o/e
Twice daily x one month

(4) Betnesol 0.5mg
M & E half cup of water & rinse
twice daily x 15 days

after 15 days

CBT

CT

HB

Blood Sugar

HIV

FF/PP

Others

X-Ray :-

TOPA

OPG







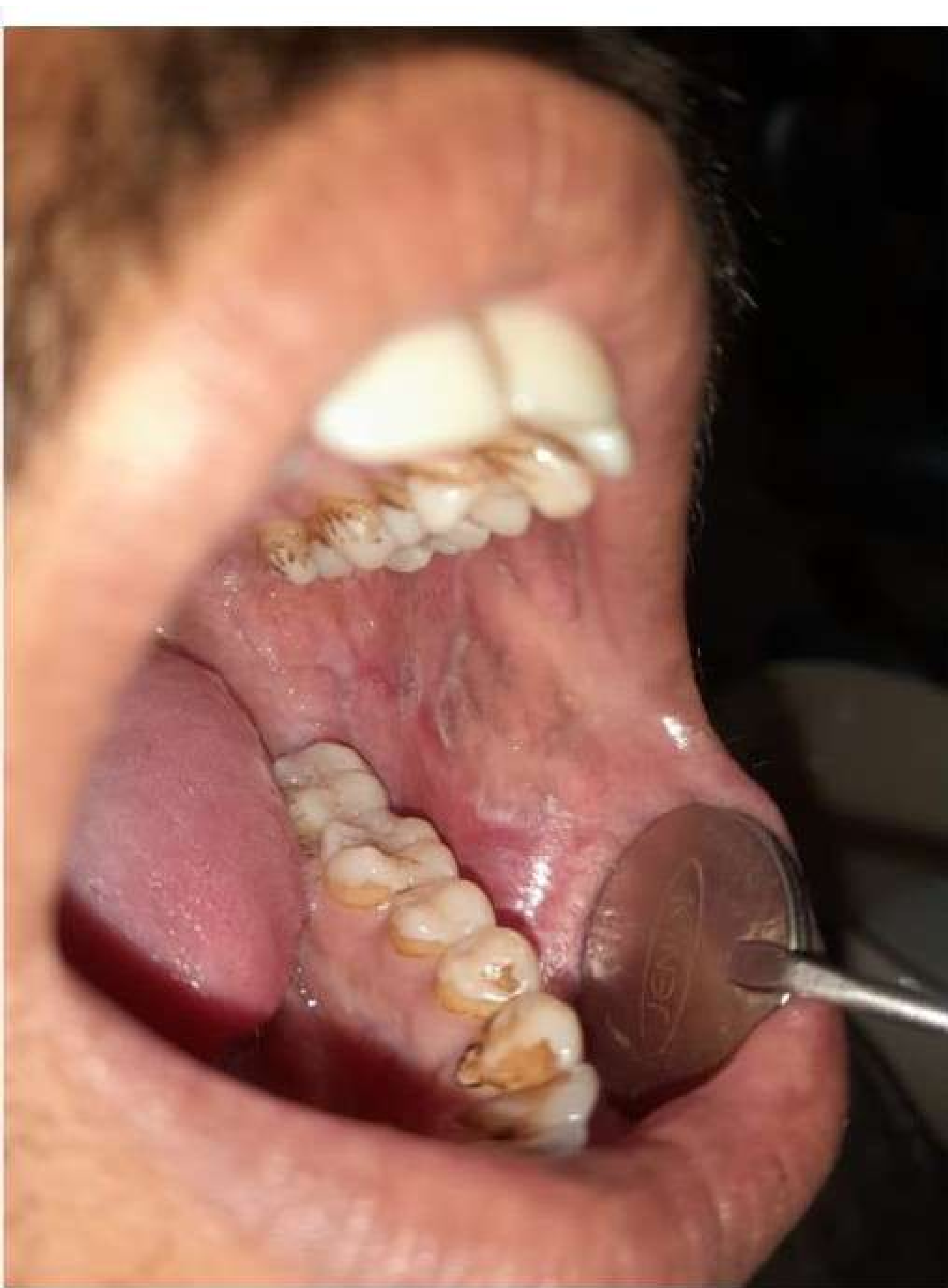

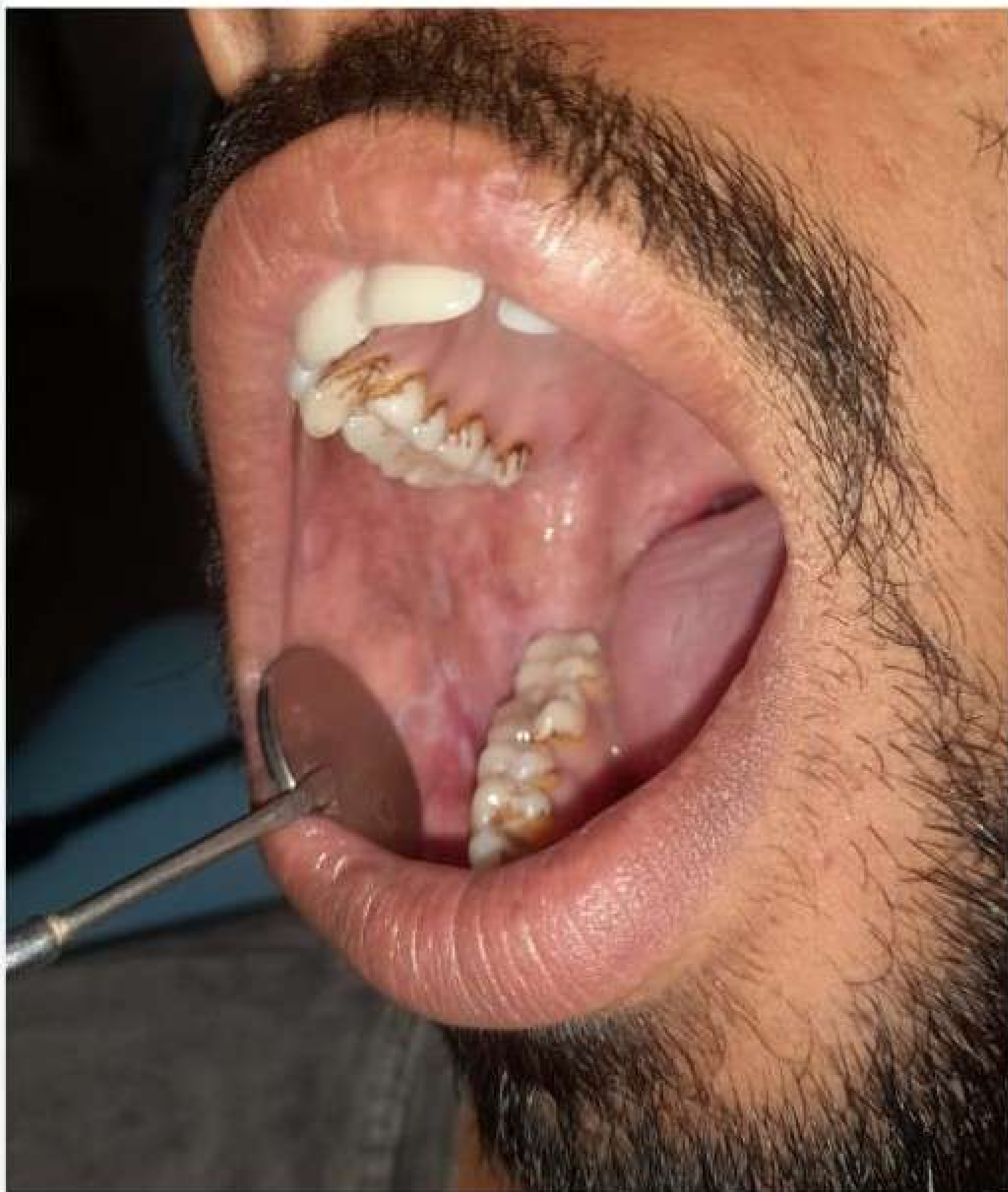

SARJUG DENTAL COLLEGE & HOSPITAL & MATA R.DEVI DENTAL HOSPITAL

Laheriasarai, Darbhanga - 846 003

Approved by - Dental Council of India, New Delhi
Recognized by - Govt. of India, Ministry of Health Family Welfare, New Delhi
Permanently Affiliated to - L.N.Mithila University, Darbhanga

Reg. No - 8605

DATE - 16-07-2026

Patient Name - AKBARI KHATOON

AGE - 54

SEX - F

Address - MADHUBANI

PHNO -

CO:- Patient complaint of ulcer at lower gum since 3-6 months.

M/H:- H/o: Am chewing 4-6 times a day since 15 years.

Allergy	Diabetes	Hypertension	Bleeding Disorder	Pregnancy	Others
---------	----------	--------------	-------------------	-----------	--------

O/E:-

8	7	6	5	4	3	2	1	1	2	3	4	5	6	7	8
8	7	6	5	4	3	2	1	1	2	3	4	5	6	7	8

O/p: Ulceroproliferative growth at lower labial mucosa, lower anterior alveolus.

EDCBA	ABCDE
EDCBA	ABCDE

Provisional Diagnosis: Malignancy at lower anterior labial mucosa and lower anterior alveolus.

Referred to:-

Investigation:-

BP
✓ BT
✓ CT
✓ HB%
Blood Sugar-
HIV
FF/PP
Others

Patient referred to Oral Pathology for further assessment.
M/H

X-Ray:-
IOPA

OPG

Valid for one month only.

Ph.No. - 06272-233775

Timing:- Mon to Fri : 09 AM to 01 PM 02 PM to 4 PM
Sat:- 09 AM to 01 PM, Sunday Closed





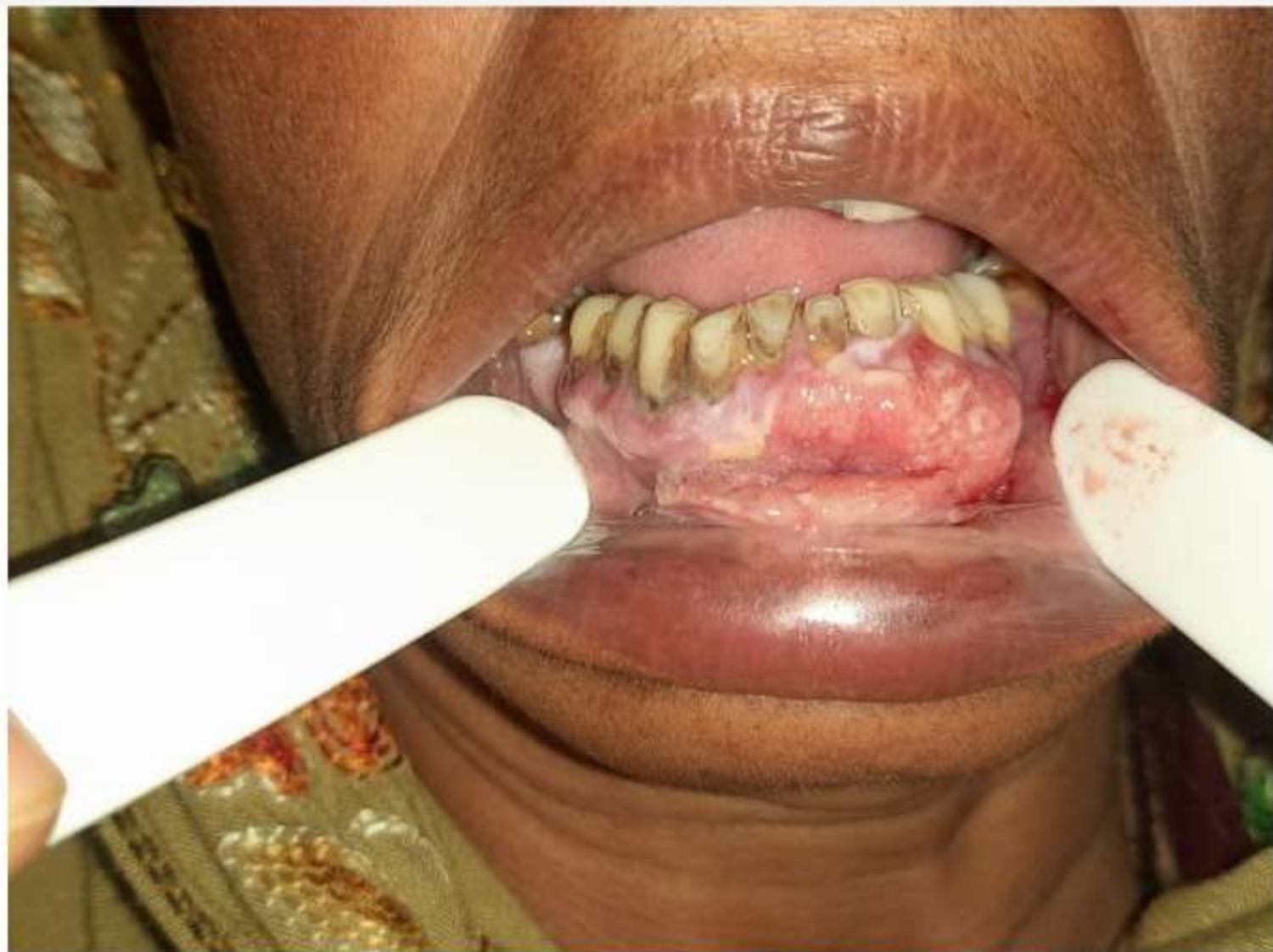

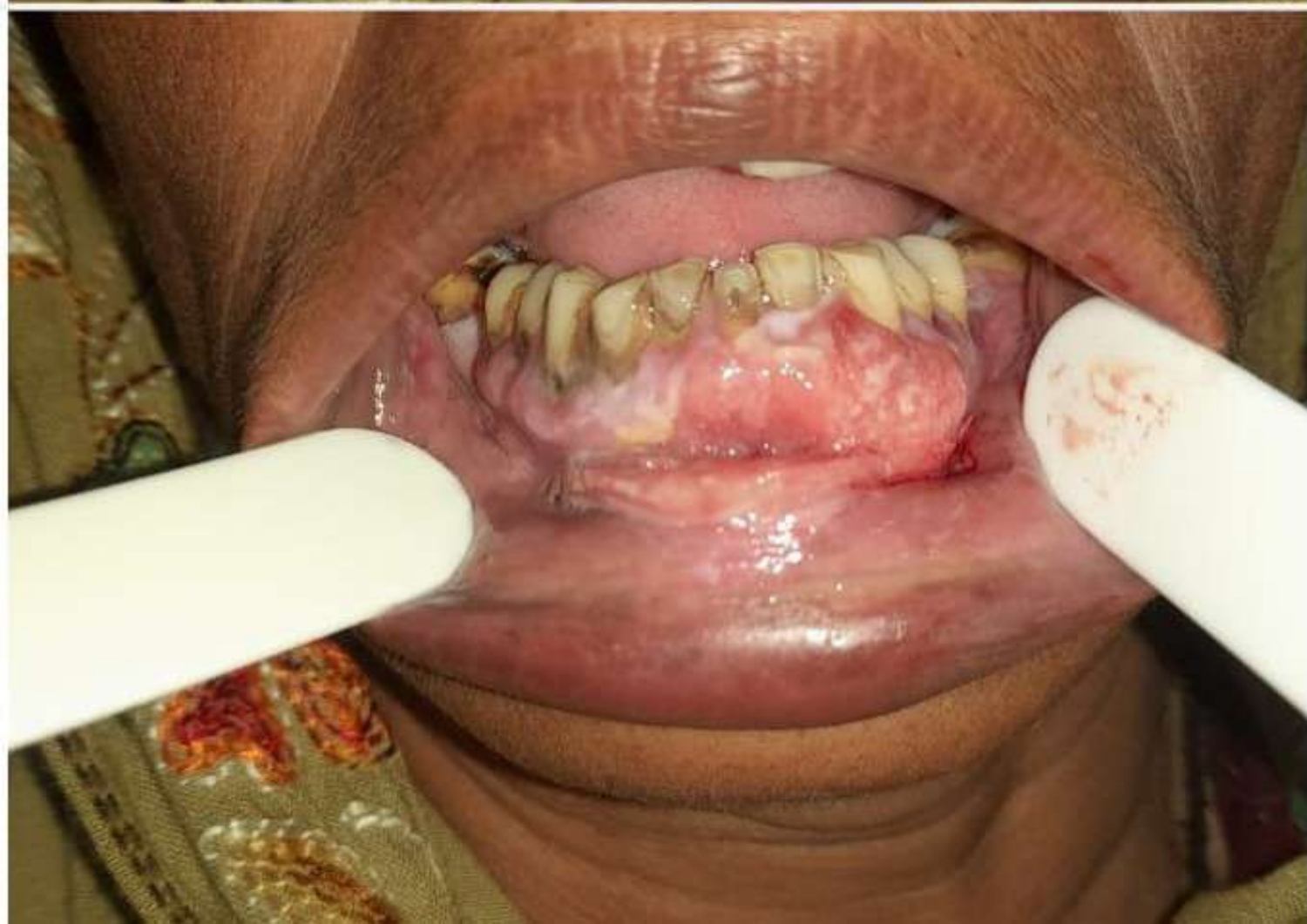

SARJUG DENTAL COLLEGE & HOSPITAL

MATA R.DEVI DENTAL HOSPITAL

Laharigatal, Darbhanga - 848 003

Approved by - Dental Council of India, New Delhi
Recognized by - Govt. of India, Ministry of Health, Family Welfare, New Delhi
Permanently Affiliated to - L.N. Medical University, Darbhanga

Reg. No - 8903

DATE - 20-07-2028

Patient Name - SHANTI DEVI

AGE - 40

SEX - F

Address - DHO

PHNO -

CO. Pt. C/o bleeding from gums and swelling in gums from past one week and white patch in mouth since 2 months.

MM - N/A. Hx: Chewing Gums 6-8 times a day since 10 years.

Allergy: Diabetes Hypertension Bleeding Disorder Pregnancy Others

OE -

17654321 | 12345678
87654321 | 12345678

EDCBA | ABCDE
EDCBA | ABCDE

O/E Greyish white patch at left buccal mucosa. It is non-scrapable in nature. Non-tender on palpation. Rough texture and leathery consistency.

Ph: Homogenous leukoplakia of left buccal mucosa
(2) Generalized gingivitis.

Referred to:-

Investigation:-

BP

BT

CT

HB%

Blood Sugar

HIV

FTPP

Others

X-Ray:-

IOPA

OPG

Patient referred to Department of Oral Pathology

MS

Valid for one month only.

Ph.No. - 06272-233775

Timing:- Mon to Fri : 09 AM to 01 PM 02 PM to 4 PM

Sat:- 09 AM to 01 PM,

Sunday Closed

