

Dept. Of Oral & Maxillofacial Surgery

Sarjug Dental College & Hospital

SPECIAL CASE - July 2026

SL.No.	Pt. Profile	Diagnosis	Radiographic finding	Photographs	Treatment done
1	Nitesh Kumar Age-18 M Reg. No.- 7418 Dated - 02-07-2026	Left Parasymphysis & Rt. angle fracture of Mandible	Fracture line extending from between 31 & 41 runs obliquely through left parasymphysis and from rt. Mandibular notch to rt. Angle of the mandible		 ORIF Done under LA
2	Ram Avtar Singh Age – 52/M Reg. No. 8793 Dated - 18-07-2026	Fibrous Gingival overgrowth i.r.t 11,21			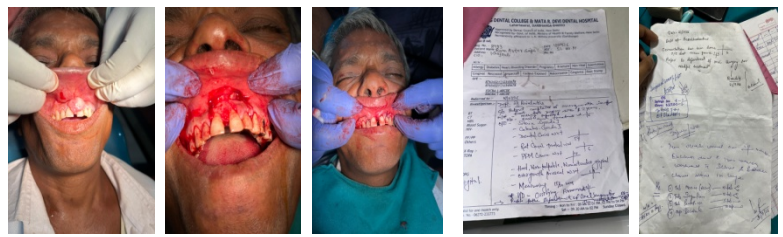 Excision done under LA Closure done in layer