

Sarjug Dental College

Hospital Road, Laheriasarai, Darbhanga - 846003

Dept. of Orthodontics

Special Case

Case (1)

Page No. _____
Date _____

Date - 07/7/26

Patient Name - Ritesh Kumar Choudhary

Reg. No - 7824

Age - 9yr/M

Case done under - Dr. Mukesh Kumar

C/C - Patient complains of irregular teeth
for which wants correction of it

O/E - Molar relation Class III

- anterior cross bite

- Missing teeth

7543	34578
87543	3457

- Agenesis i.e. upper 1

Diagnosis - Prognathic mandible &
retrognathic maxilla

- Skeletal class III pattern

- CLCP surgery done at the age of 5 yrs

Treatment plan -

Two phase treatment plan

Phase I - hyrax + face mask

Phase II - Fixed orthodontic treatment
after reaccessing the results







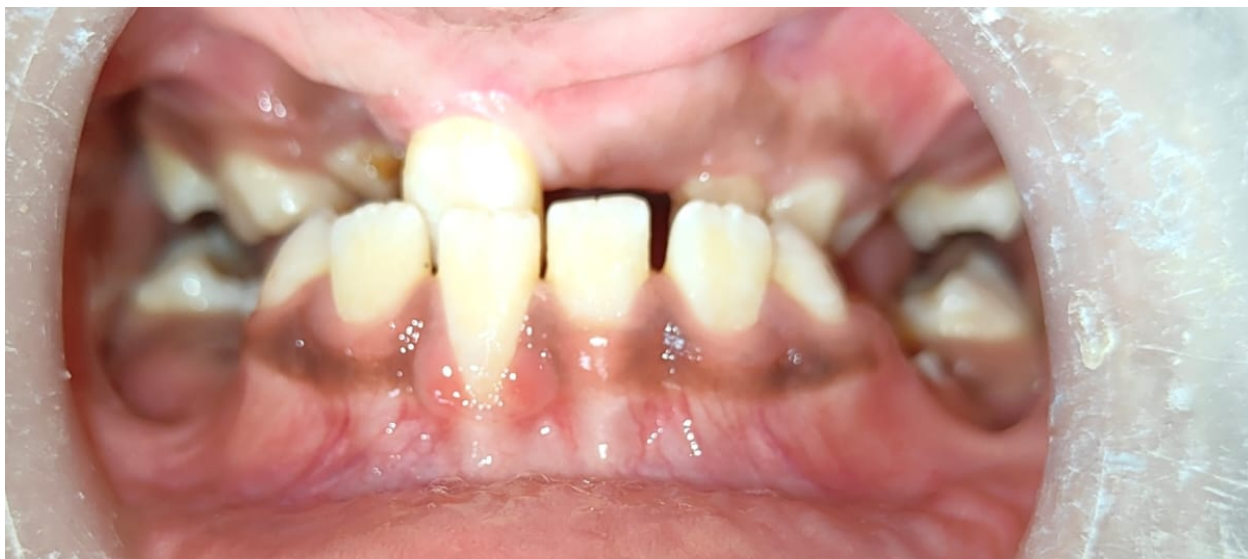

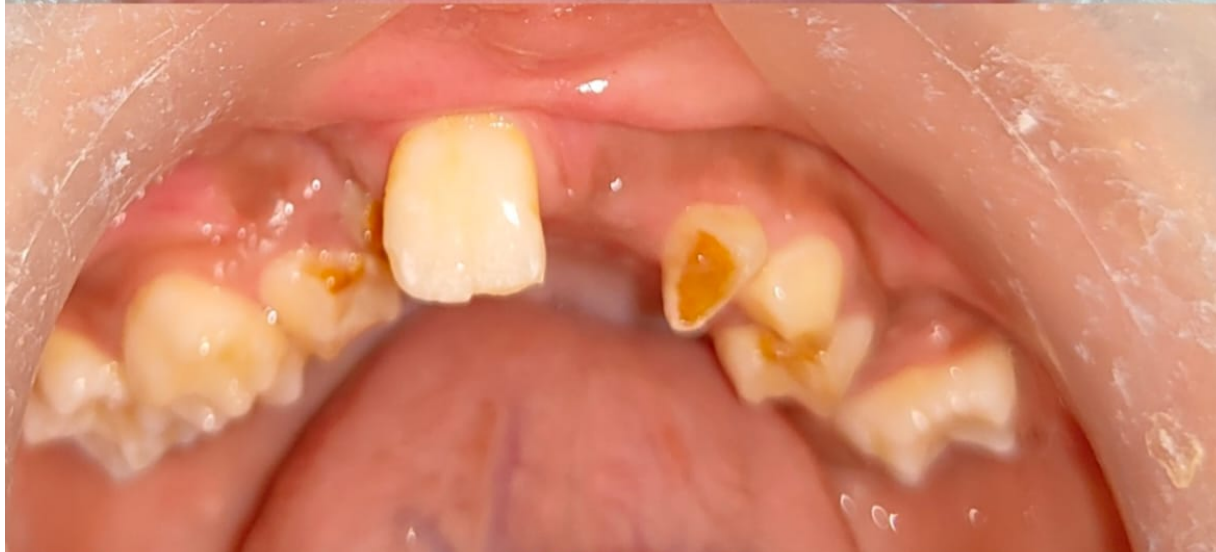

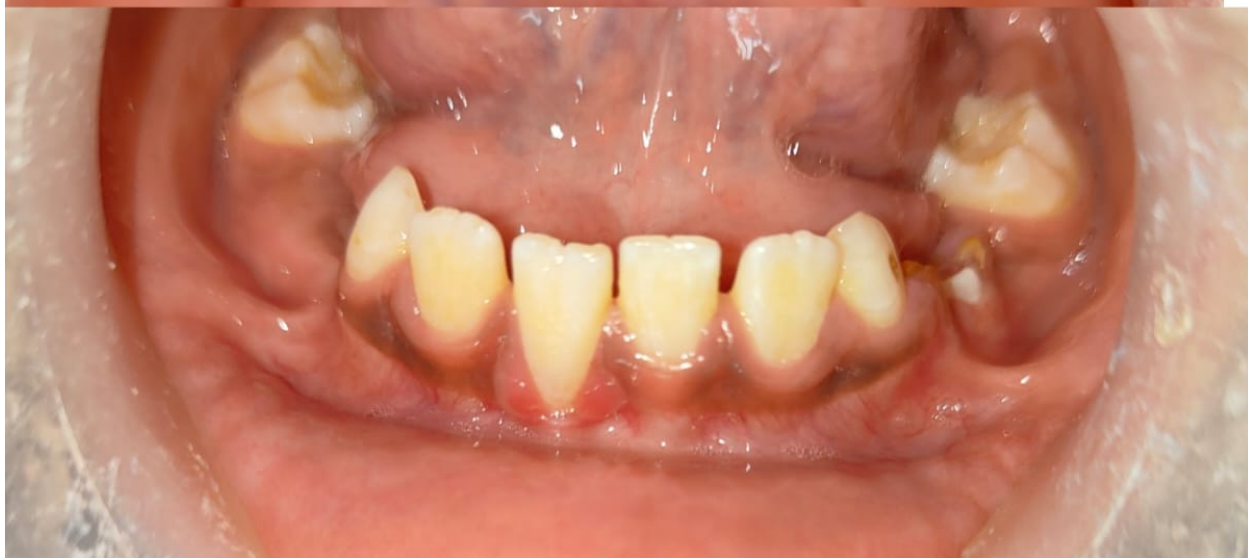

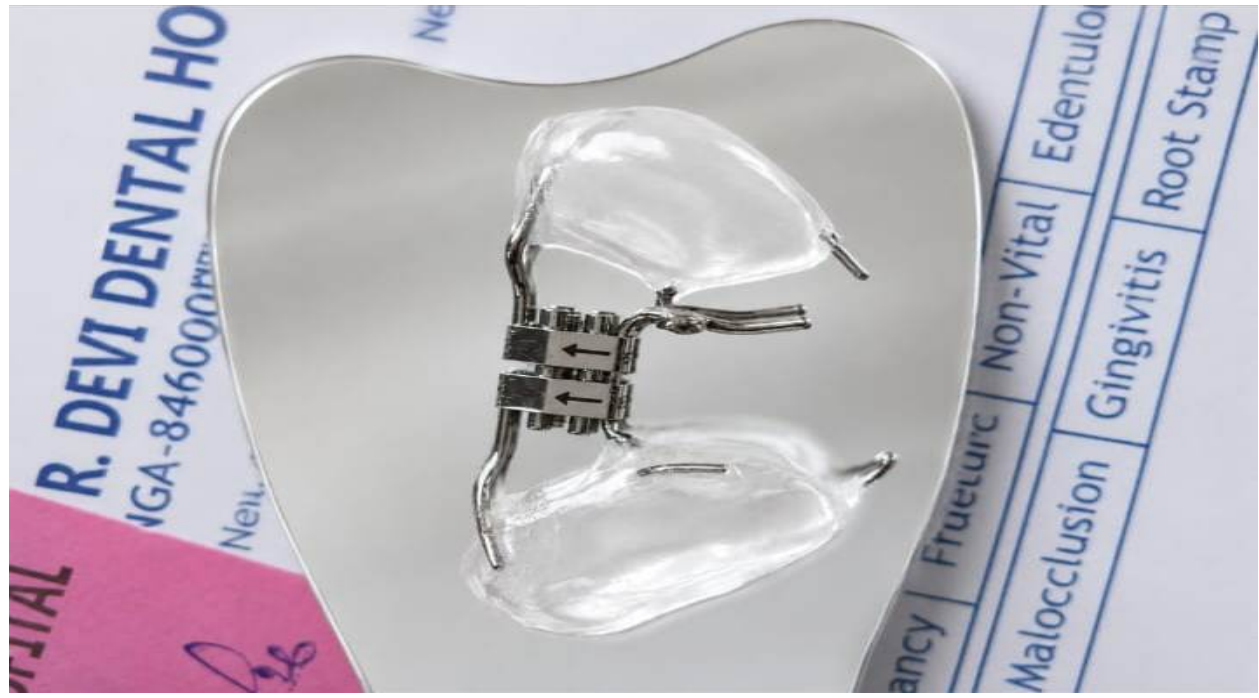

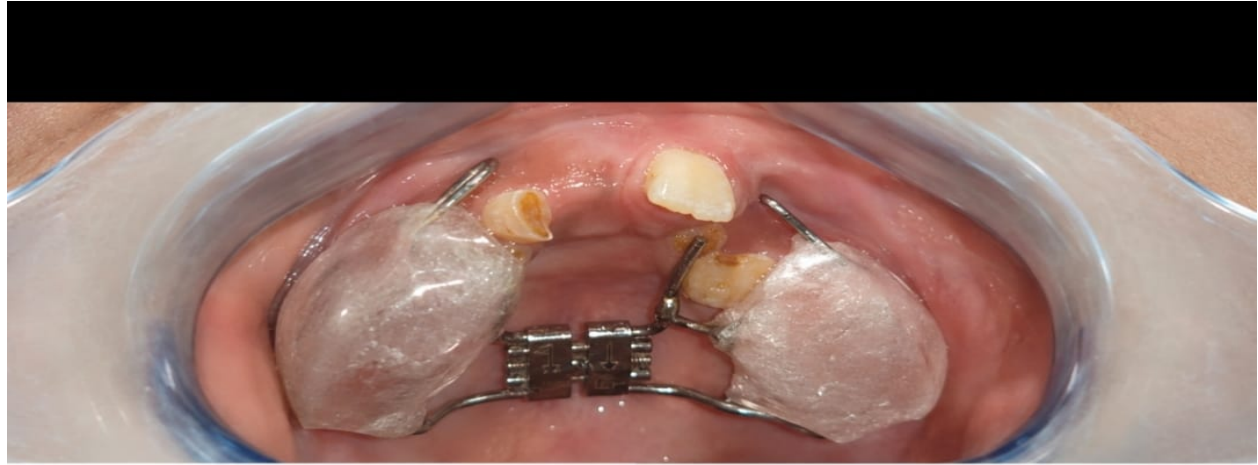

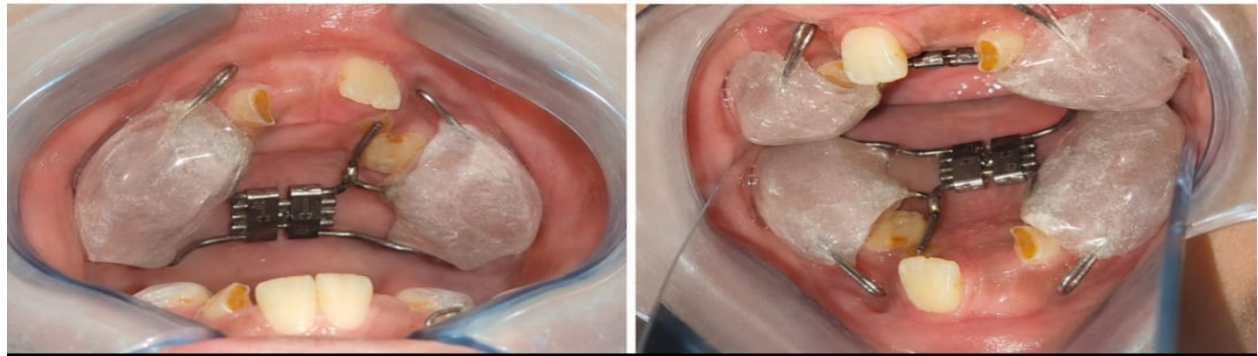

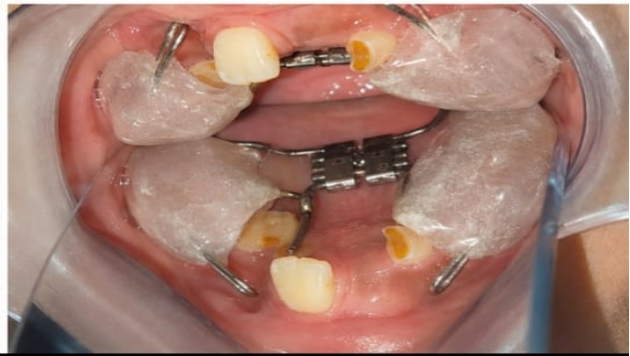

Case (2)


Page No. _____
Date _____

Date - 14/8/25.

Patient Name - Tula Kumeri

Reg. No - 19552

Age / Sex - 15 yr / F

C/C - Patient complains of forwardly placed upper front teeth.

O/E - Angle class I malocclusion with increased overjet & overbite
- Incompetent lips
- Pit caries i.r.l. $\frac{6}{7}$
- Stain & Calculus +++ $\frac{6}{7}$

Diagnosis - A 15 year old post-pubertal female patient diagnosed with skeletal class II pattern superimposed with dental class I pattern with increased overjet 10mm & overbite 6mm with incompetent lips.

Treatment plan:-

Banding done in upper & lower arch.
after leveling & align - all first premolars extraction will be done & space closure will be done with the help of skeletal anchorage IZC implant / Buccal self imp

