



SARJUG DENTAL COLLEGE & HOSPITAL & MATA R.DEVI DENTAL HOSPITAL

Laheriasarai, Darbhanga - 846 003

Approved by - Dental Council of India, New Delhi

Recognized by - Govt. of India, Ministry of Health Family Welfare, New Delhi

Permanently Affiliated to - L.N.Mithila University, Darbhanga

Reg. No - 6383

DATE - 18-06-2026

Patient Name - MD. ASIF

AGE - 45

SEX - M

Address - KHARUA

PHNO -

C/O :- Patient complains of pain in upper front region since 1 week

M/H :- Diabetes (V/M)

Allergy	Diabetes	Hypertension	Bleeding Disorder	Pregnancy	Others
---------	----------	--------------	-------------------	-----------	--------

O/E:-

8 7 6 5 4 3 2 1	1 2 3 4 5 6 7 8
8 7 6 5 4 3 2 1	1 2 3 4 5 6 7 8

EDCBA	A B C D E
EDCBA	A B C D E

O/E: Tobacco Pouch Keratosis in lower anterior region in 34/123
Gingival recession in 321/123
Tender on percussion in 24/1
Gingival inflammation in 43/234
Stain +++
Calculus ++

Referred to:-

Investigation:-

BP

BT

CT

HB%

Blood Sugar-

FF/PP

Others

X-Ray:-

IOPA

OPG

Timing:- Mon to Fri : 09 AM to 01 PM 02 PM to 4 PM
Sat:- 09 AM to 01 PM, Sunday Closed

Valid for one month only.

Ph.No. - 06272-233775





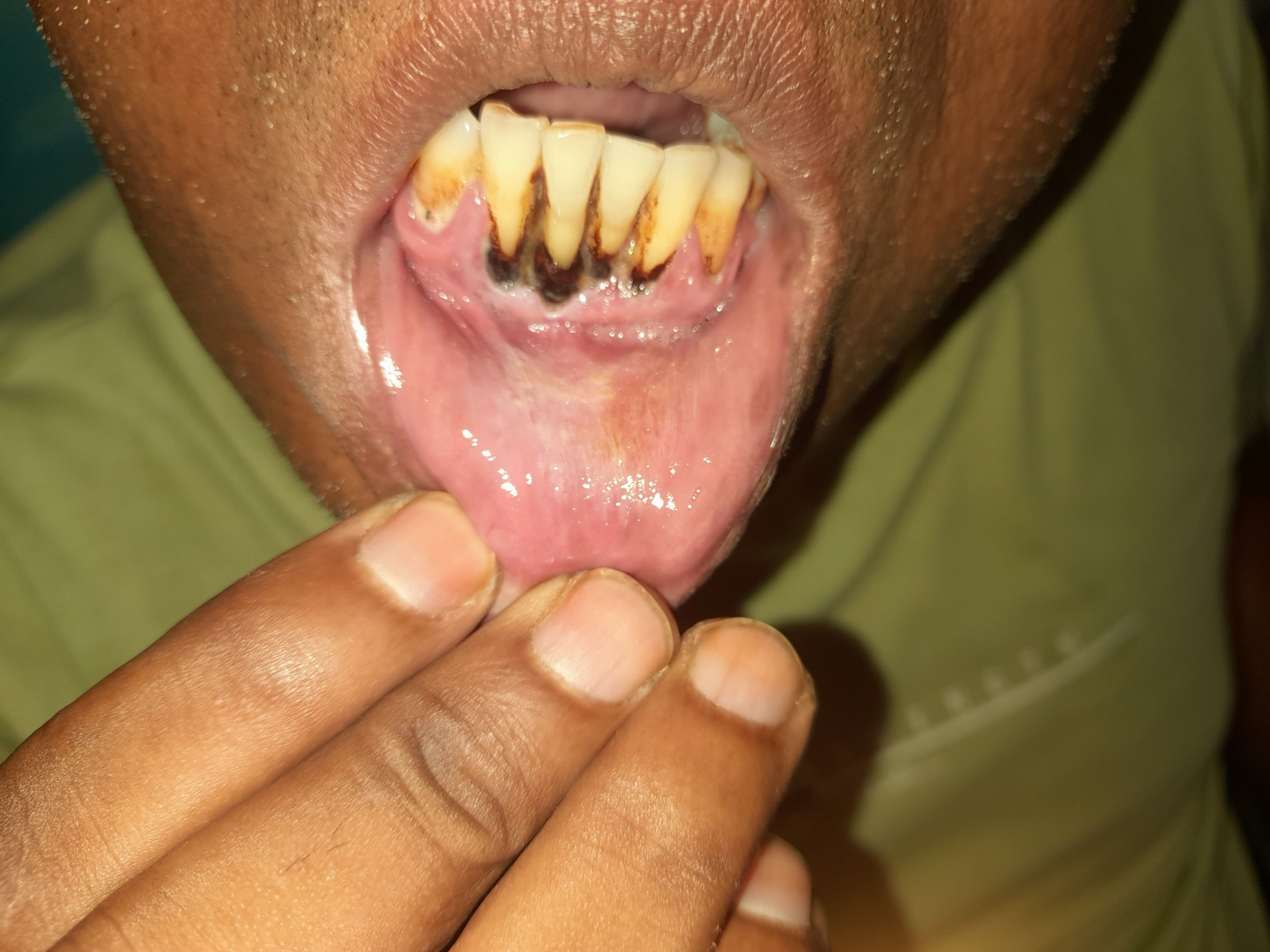

SARJUG DENTAL COLLEGE & HOSPITAL

&

MATA R.DEVI DENTAL HOSPITAL

Laheriasarai, Darbhanga - 846 003

Approved by - Dental Council of India, New Delhi

Recognized by - Govt. of India, Ministry of Health Family Welfare, New Delhi

Permanently Affiliated to - L.N.Mithila University, Darbhanga

Reg. No - 6565

DATE - 20-06-2026

Patient Name - RAMAN KUMAR

AGE - 25

SEX - M

Address - PURNIA

PHNO -

C/O :- Patient complain of swelling in lower right front region since 2 months

M/H:- NRH

Allergy	Diabetes	Hypertension	Bleeding Disorder	Pregnancy	Others
---------	----------	--------------	-------------------	-----------	--------

O/E:-

8 7 6 5 4 3 2 1	1 2 3 4 5 6 7 8
8 7 6 5 4 3 2 1	1 2 3 4 5 6 7 8

EDCBA | ABCDE

EDCBA | ABCDE

O/E:- Mucorale present in lower lip in right side

Stain ++
Calculus ++

Referred to:-

Investigation:-

BP

BT

CT

HB%

Blood Sugar-

FF/PP

Others

HIV Test

X-Ray:-

IOPA

OPG

Valid for one month only.

Ph.No. - 06272-233775

Timing:- Mon to Fri : 09 AM to 01 PM 02 PM to 4 PM

Sat:- 09 AM to 01 PM,

Sunday Closed





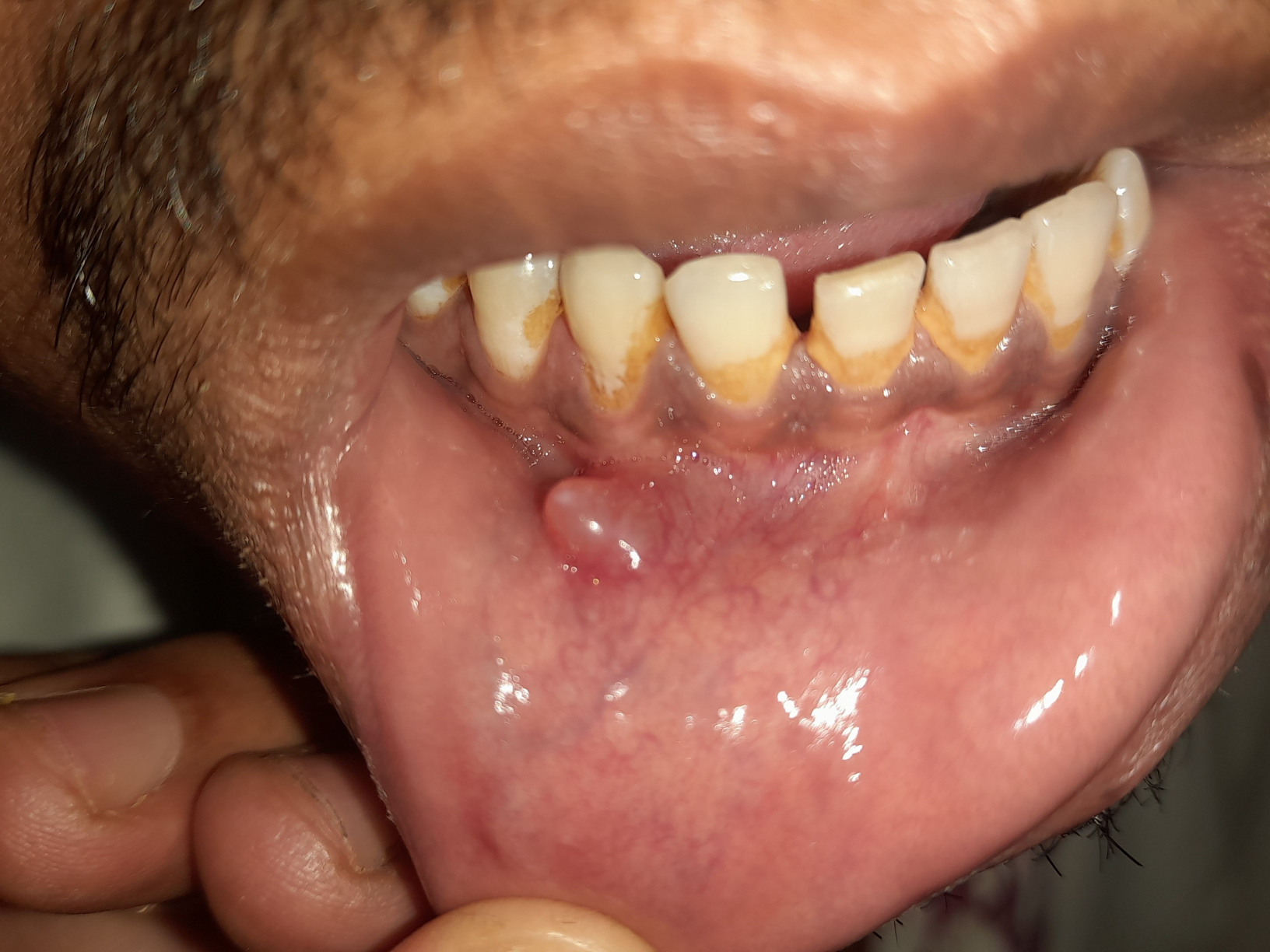

SARJUG DENTAL COLLEGE & HOSPITAL & MATA R.DEVI DENTAL HOSPITAL

Laheriasarai, Darbhanga - 846 003

Approved by - Dental Council of India, New Delhi
Recognized by - Govt. of India, Ministry of Health Family Welfare, New Delhi
Permanently Affiliated to - L.N.Mithila University, Darbhanga

DATE - 24-06-2026

Reg. No - 6822

AGE - 27 SEX - M

Patient Name - MANI SHANKAR

PHNO -

Address - DARBHANGA

C/O:- Patient complains of reduced mouth opening and pain in lower left back region of tooth since 1 month.

M/H:- NRH

Allergy	Diabetes	Hypertension	Bleeding Disorder	Pregnancy	Others
---------	----------	--------------	-------------------	-----------	--------

O/E:-

8 7 6 5 4 3 2 1	1 2 3 4 5 6 7 8
8 7 6 5 4 3 2 1	1 2 3 4 5 6 7 8

EDCBA	ABCDE
EDCBA	ABCDE

O/E → Mouth opening 22 mm
T.O.P int 1/6
(cervical abrasion)

Blanching present int both left and right buccal mucosa
Fibrosis present int right buccal mucosa
(History of gutkha chewing for 1 year)

Referred to:-

Investigation:-

BP

✓ BT

✓ CT

✓ HB%

✓ Blood Sugar-

FF/PP

Others

✓ MEV Test

X-Ray:-

IOPA

OPG









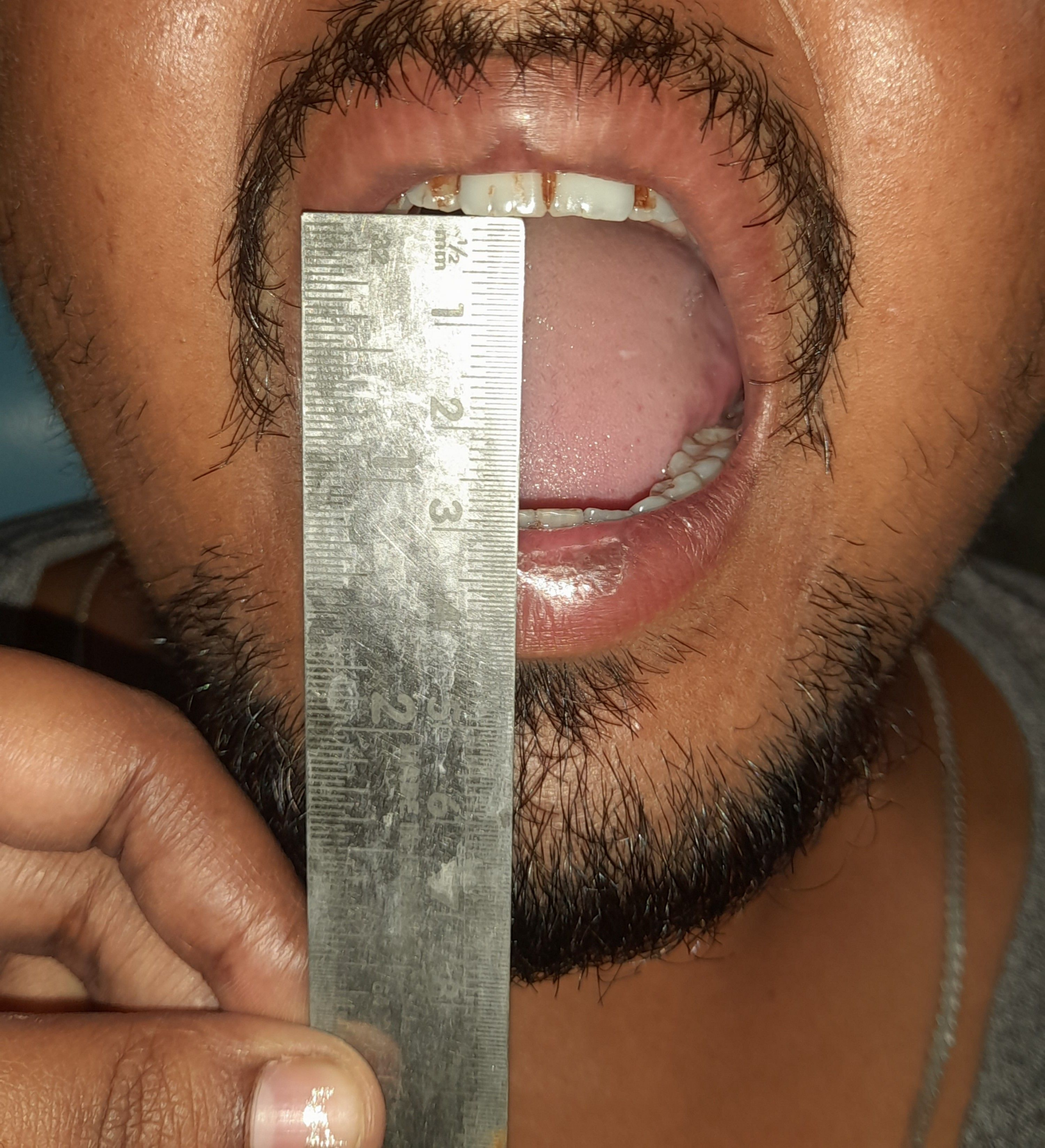

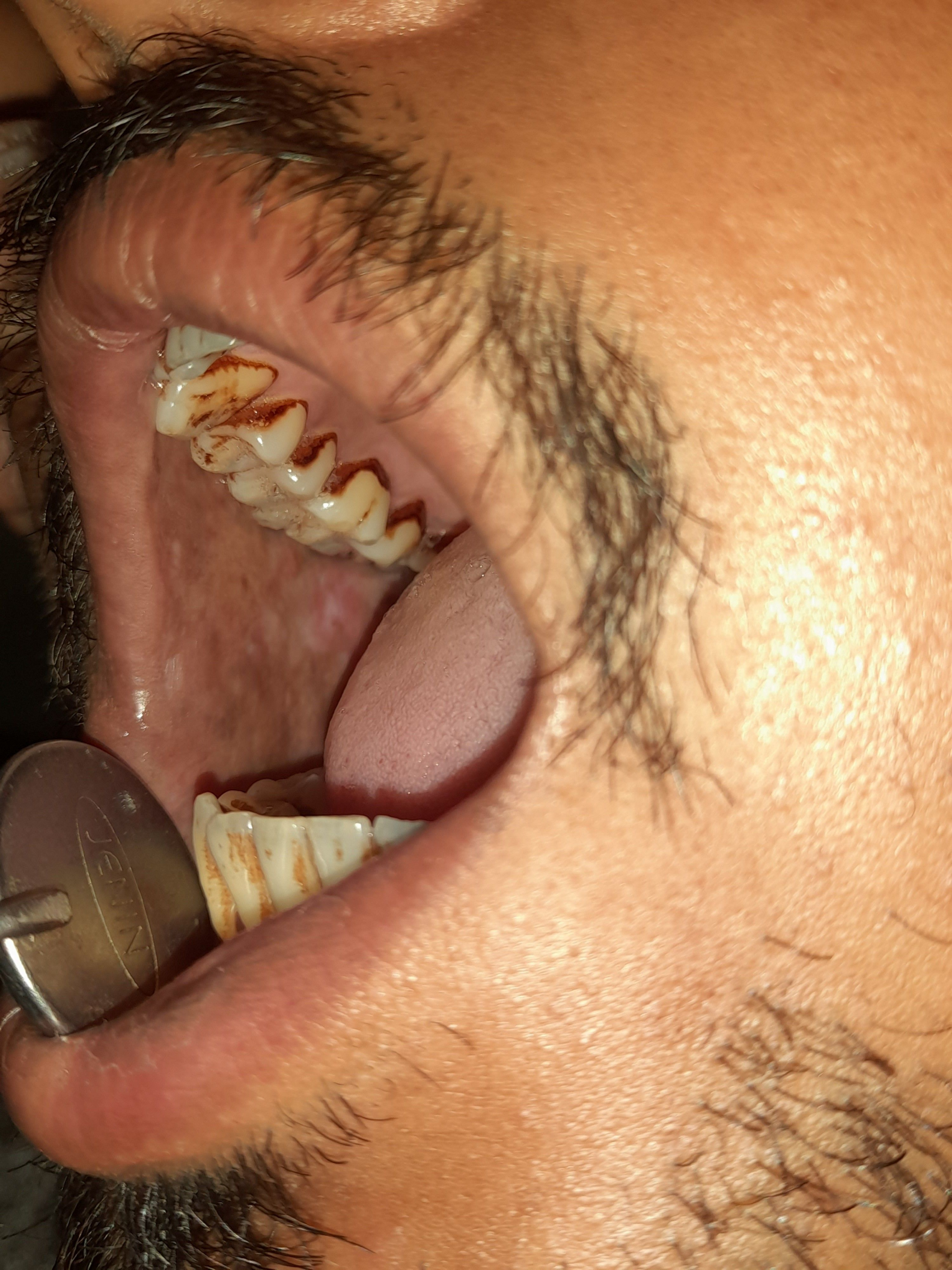

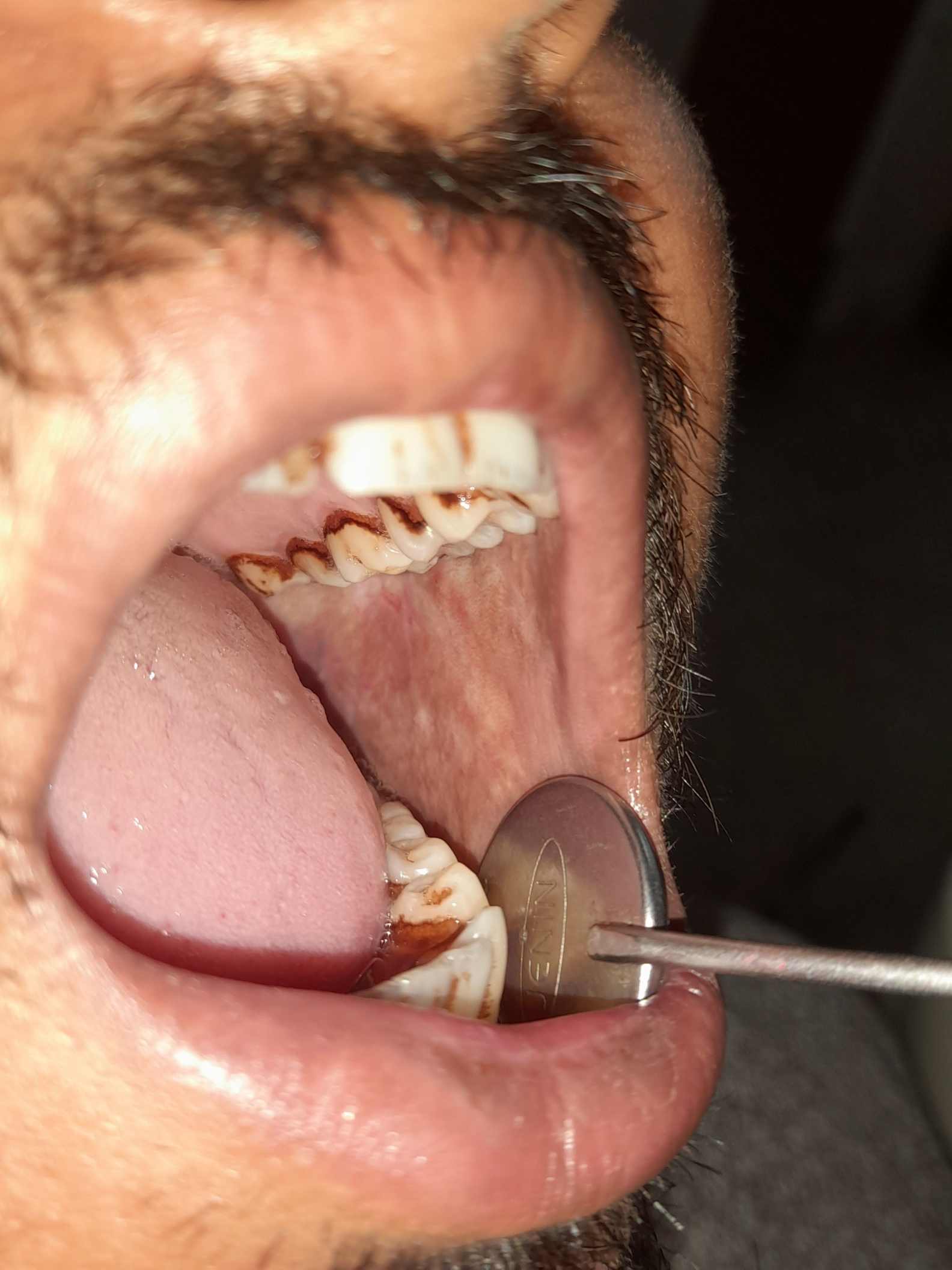

SARJUG DENTAL COLLEGE & HOSPITAL

MATA R.DEVI DENTAL HOSPITAL

Laheriasarai, Darbhanga - 846 003

Approved by - Dental Council of India, New Delhi

Recognized by - Govt. of India, Ministry of Health Family Welfare, New Delhi

Permanently Affiliated to - L.N. Mithila University, Darbhanga

Reg. No - 7259

DATE - 30-06-2026

Patient Name - RAM AVTAR SINGH

AGE - 52 SEX - M

Address - KHAJAULI

PHNO -

C/O :- Patient complains of pain in lower left & right back tooth region since 4 days

M/H:- NRH

Allergy	Diabetes	Hypertension	Bleeding Disorder	Pregnancy	Others
---------	----------	--------------	-------------------	-----------	--------

O/E:-

8 7 6 5 4 3 2 1 | 1 2 3 4 5 6 7 8
8 7 6 5 4 3 2 1 | 1 2 3 4 5 6 7 8

EDCBA | ABCDE
EDCBA | ABCDE

O/E, Tender on Percussion ist 6/6

Stain+++
Calculus++

Peripheral Ossifying fibroma ist 1/6

Referred to:-

Investigation:-

BP

✓ BT

✓ CT

✓ HB%

Blood Sugar-

FF/PP

Others

✓ HIV Test

X-Ray:-

✓ IOPA

6/6
OPG

Timing:- Mon to Fri : 09 AM to 01 PM 02 PM to 4 PM
Sat:- 09 AM to 01 PM, Sunday Closed

Valid for one month only.



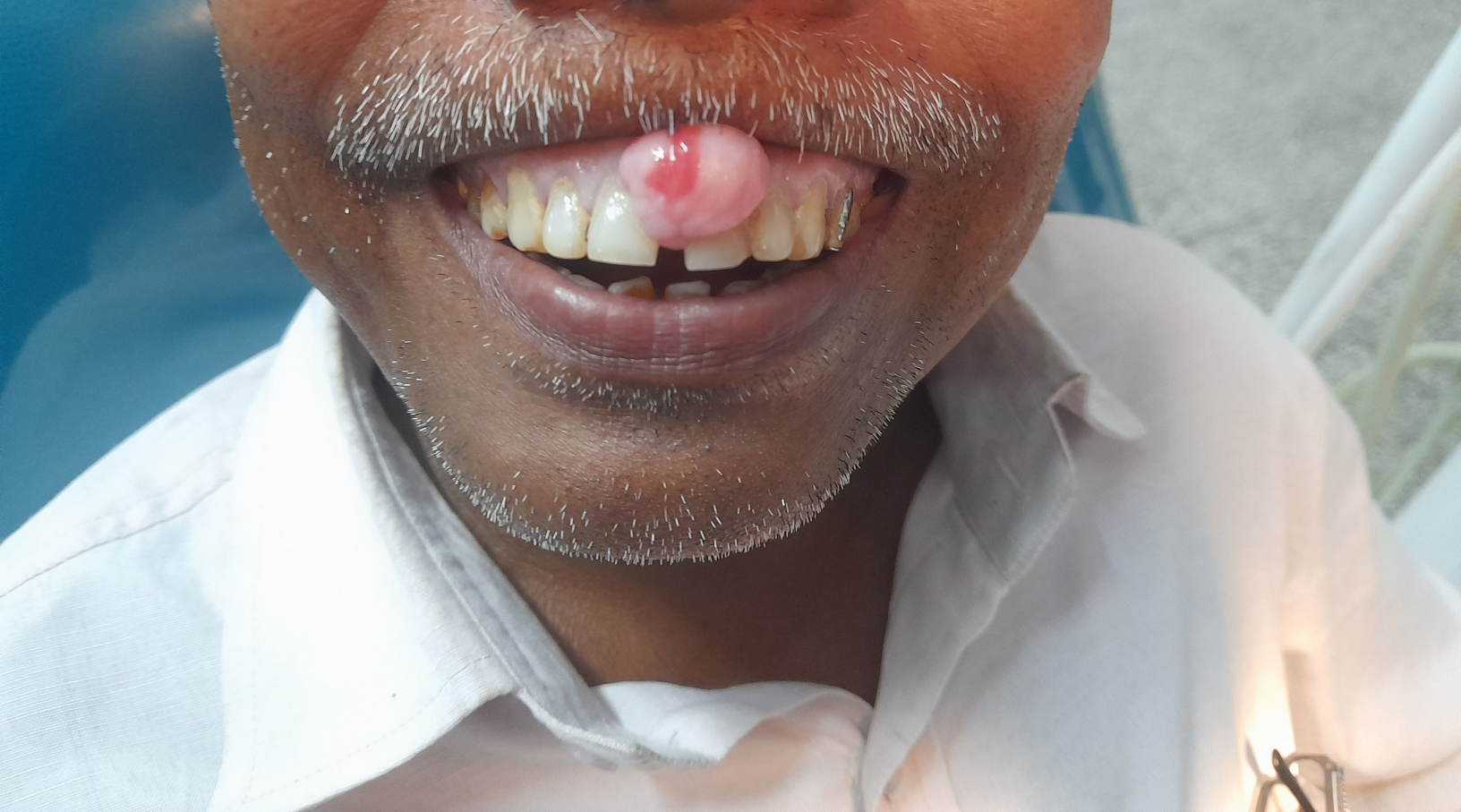

DENTAL COLLEGE & MATA R. DEVI DENTAL HOSPITAL

Laheriasarai, DARBHANGA-846003



Approved by Dental Council of India, New Delhi
Recognised by- Govt. of India, Ministry of Health & Family Welfare, New Delhi
Permanently affiliated to- L.N. Mithila University (Darbhanga)

(सेवा ही धर्म)

Reg. No. - 7114
Patient Name - Ashok Kumar Nirala
Address - Darbhanga
C/O :-

DATE - 29/06/26
AGE - 58 SEX - M
PH. No. -

M/H :- H/o: Tobacco chewing

Allergy	Diabetes	Heart/Bleeding Disorder	Pregnancy	Fracture	Non-Vital	Edentulous.
---------	----------	-------------------------	-----------	----------	-----------	-------------

Gingival Recession	Impacted	Carious Exposed	Malocclusion	Gingivitis	Root Stamp
--------------------	----------	-----------------	--------------	------------	------------

O/E :-

87634321 | 12345678
87654321 | 12345678

EDCBA | ABCDE
EDCBA | ABCDE

Enlargement at left buccal vestibular area, excessive proliferation growth.

Referred to :-

Adv. Biopsy

Investigation :-

Pt referred for Oral Pathology.

BT
CT
HB%
Blood Sugar-
HIV-

Rx

Cap S.M Fibro
1-0-1

FF/PP
Others

Dint Canthel

4 times a day

x 15 days

X-Ray :-
TOPA

Dint Dentofort Resin M Forte
4 times a day

Dint Tretin 0.025

OPG

CBC
Blood Sugar
HIV.

F
PP
Dye

Rx - vit. A 10,000 IU 2 times a day

Appoint - [5/Jan/2026]
debe

Valid for one month only.
Ph. No. - 06272-233773

Timing :- Mon to Fri : 09 AM to 01 PM, 02 PM to 04 PM
Sat :- 09.30 AM to 02 PM Sunday Closed



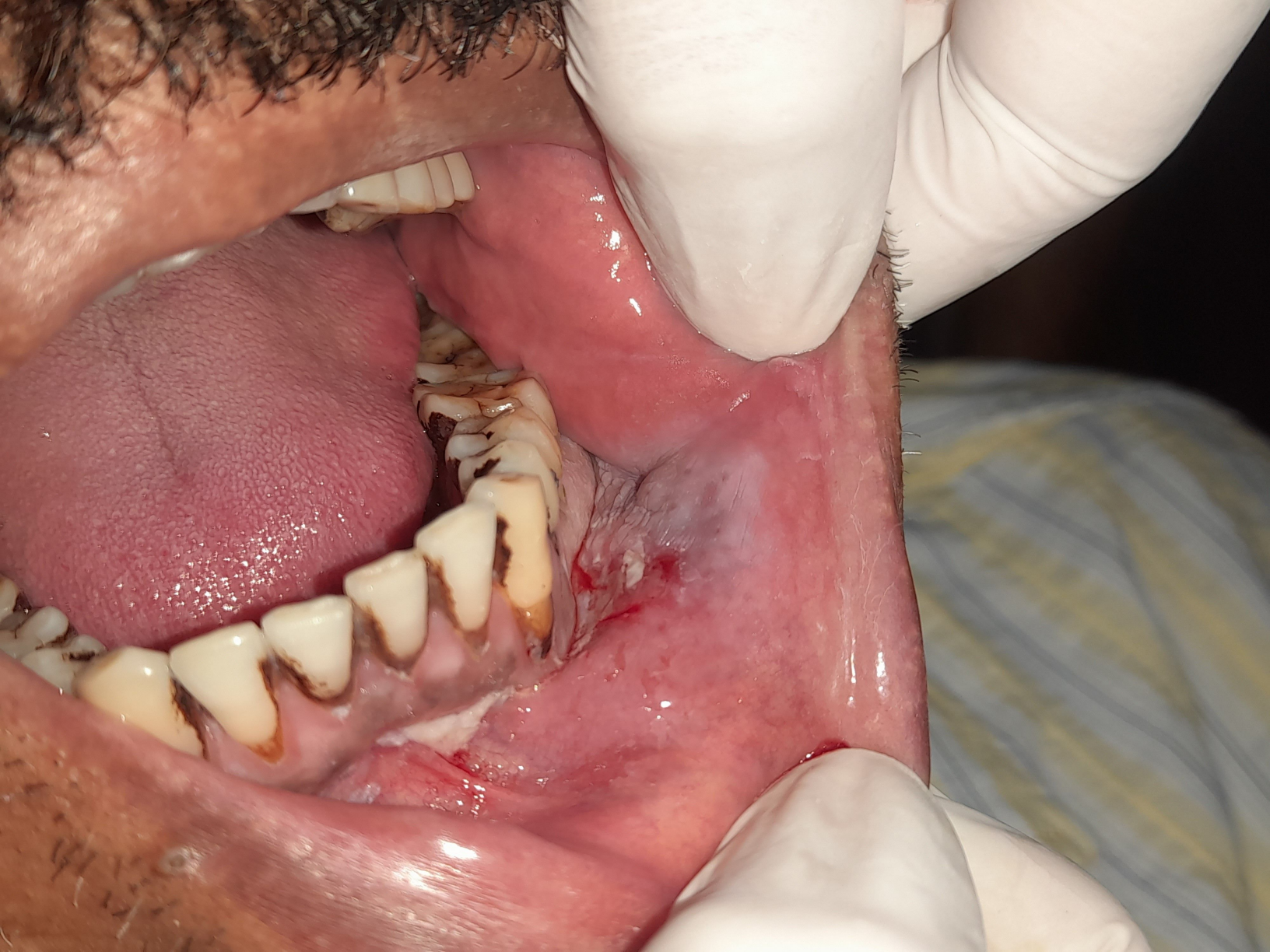

SARJUG DENTAL COLLEGE & MATA R. DEVI DENTAL HOSPITAL

Laheriasarai, DARBHANGA-846003



Approved by Dental Council of India, New Delhi
Recognised by- Govt. of India, Ministry of Health & Family Welfare, New Delhi
Permanently affiliated to- L.N. Mithila University (Darbhanga)

(सेवा ही धर्म)

Reg. No. - 7610

DATE - 04/07/26

Patient Name - Sagendra Ramti

AGE - 45 SEX - M

Address -

PH. No. -

C/O :-

Darbhanga
Patient complains of pain in upper right back region of tooth since 2 months.

M/H :- Diabetes (U/M)

Allergy	Diabetes	Heart/Bleeding Disorder	Pregnancy	Fracture	Non-Vital	Edentulous.
---------	----------	-------------------------	-----------	----------	-----------	-------------

Gingival	Reccssion	Impacted	Carious Exposed	Malocclusion	Gingivitis	Root Stamp
----------	-----------	----------	-----------------	--------------	------------	------------

O/E :-

87634321 | 12345678
87654321 | 12345678

EDCBA | ABCDE
EDCBA | ABCDE

O/E → Dental caries in 5/4

leukoplakia on lower labial mucosa.

Stain grade II
Caries grade II

Referred to :-

Investigation :-

✓ BT
✓ CT
✓ HB%
✓ Blood Sugar (R)
✓ HIV-

FF/PP
Others

X-Ray :-
TOPA

5/4

OPG

Valid for one month only.
Ph. No. - 06272-233773

Timing :- Mon to Fri : 09 AM to 01 PM, 02 PM to 04 PM
Sat :- 09.30 AM to 02 PM Sunday Closed

