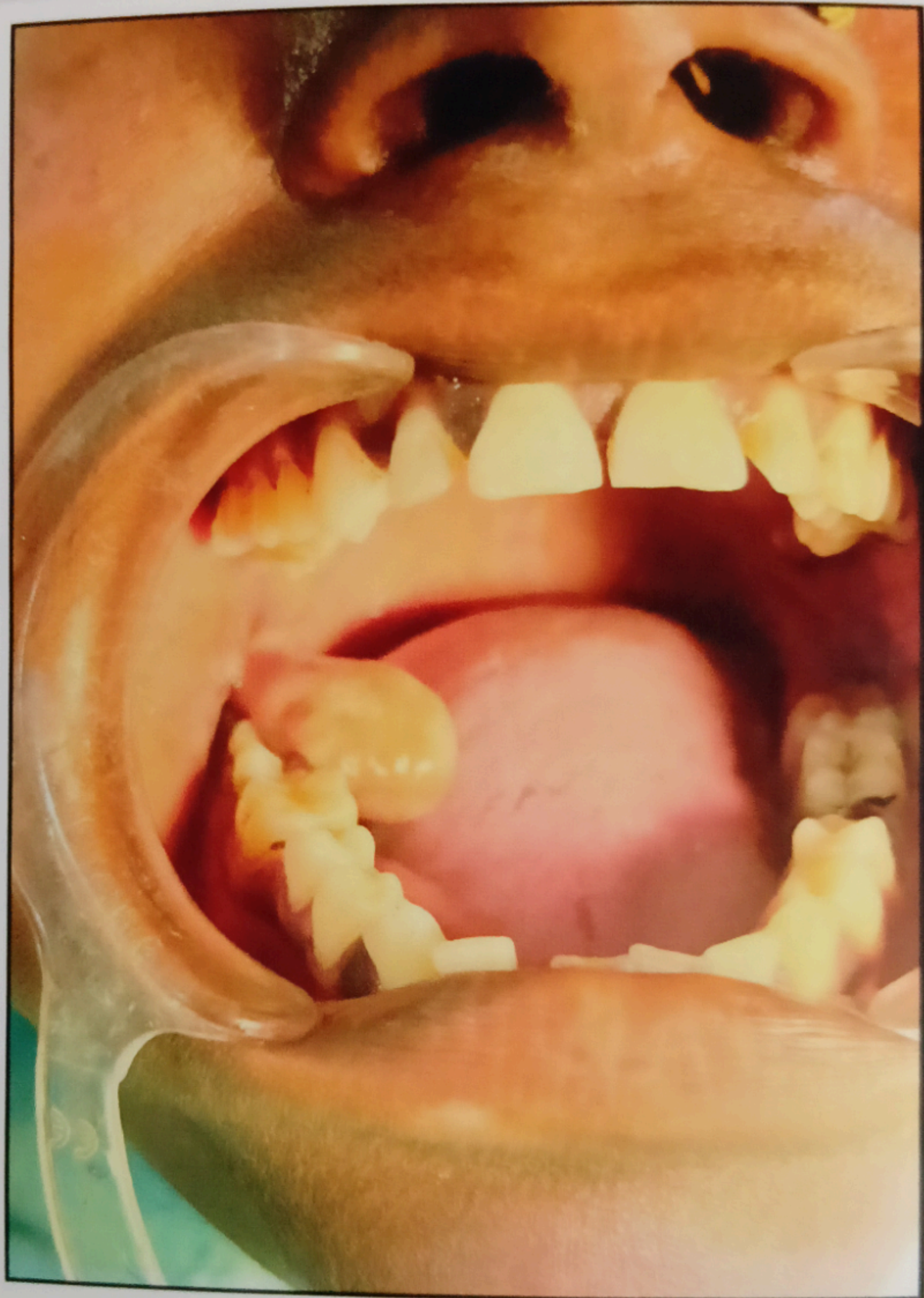




Pyogenic Granuloma.

Name - Vibha Kumari

Ajanta

Page No.

Date

Age - 30

Sex - Female

Chief complain - Patient complains of growth in lower right back region of mouth since 5-6 years.

Clinical finding -

Pedunculated soft tissue growth at right retro molar area.

Adjacent mucosa is normal.

No sign of ulceration or pus discharge.

lesion measures - 3.5 cm x 2 cm.

Histopathological finding -

The given H&E stain section reveals, hyperplastic epithelium followed by connective tissue stroma. In some focal areas, mild amount of inflammatory cells are seen.

The connective tissue stroma shows dense of collagen fibers. In some focal areas, fat cells are also evident.

Provisional diagnosis - Irritational fibroma.

Final diagnosis - Irritational fibroma.

*[Signature]*